#### **MEDICAL REVIEW**

### JOURNAL OF THE SOCIETY OF PHYSICIANS OF VOJVODINA OF THE MEDICAL SOCIETY OF SERBIA

THE FIRST ISSUE WAS PUBLISHED IN 1948

Editor-in-Chief LJILJA MIJATOV UKROPINA

Assistant to the Editor-in-Chief for Clinical Branches: PETAR SLANKAMENAC
Assistant to the Editor-in-Chief for Imaging Methods: VIKTOR TILL
Assistants to the Editor-in-Chief
BOJANA KRSTONOŠIĆ
BOJAN ZARIĆ

#### **EDITORIAL BOARD**

OKAN AKHAN, Ankara
ANDREJ ALEKSANDROV, Birmingham
STOJANKA ALEKSIĆ, Hamburg
VLADO ANTONIĆ, Baltimor
ITZHAK AVITAL, Bethesda
KAREN BELKIĆ, Stockholm
JEAN-PAUL BEREGI, Lille Cedex
HELENA BERGER, Ljubljana
JELA BOROTA, Novi Sad
MILAN BREBERINA, Novi Sad
RADOVAN CVIJANOVIĆ, Novi Sad
GROZDANA ČANAK, Novi Sad
IVAN DAMJANOV, Kansas City

GORDANA DEVEČERSKI, Novi Sad PETAR DRVIŠ, Split MIRJANA ĐERIĆ, Novi Sad SRĐAN ĐURĐEVIĆ, Novi Sad

DRAGAN DANKUC, Novi Sad

OMER DEVAJA, Meidstone

VERA GRUJIĆ, Novi Sad IRENA HOČEVAR BOLTEŽAR, Ljubljana TATJANA IVKOVIĆ LAZAR, Novi Sad MARINA JOVANOVIĆ, Novi Sad DRAGAN KATANIĆ, Novi Sad ALEKSANDAR KIRALJ, Novi Sad ALEKSANDAR KNEŽEVIĆ, Novi Sad DRAGAN KOVAČEVIĆ, Novi Sad JORGE MANUEL COSTA LAINS, Coimbra VELJKO MARIĆ, Foča

SMILJANA MARINKOVIĆ, Novi Sad VLADIMIR MARTINEK, Bad Aibling SINIŠA MASLOVARA, Osijek

LJILJA MIJATOV UKROPINA, Novi Sad MIROSLAV MILANKOV, Novi Sad

IGOR MITIĆ, Novi Sad NADA NAUMOVIĆ, Novi Sad AVIRAM NISSAN, Ein Karem

ANA OROS, Novi Sad

VERA JERANT PATIĆ, Novi Sad LJUBOMIR PETROVIĆ, Novi Sad MIHAEL PODVINEC, Basel JOVAN RAJS, Danderyd

PETAR E. SCHWARTZ, New Haven MILAN SIMATOVIĆ, Banja Luka

TOMAŠ SKRIČKA, Brno

PETAR SLANKAMENAC, Novi Sad ALEXANDER STOJADINOVIĆ, Glen Alen

VIKTOR TILL, Novi Sad TIBOR TOT, Falun

TAKASHI TOYONAGA, Kobe

KONSTANTIN VIKTOROVIĆ SUDAKOV, Moscow

NADA VUČKOVIĆ, Novi Sad ZORAN VUJKOVIĆ, Banja Luka PETAR VULEKOVIĆ, Novi Sad

Proof-reading for Serbian Language: Dragica Pantić Proof-reading for English Language: Jasminka Anojčić Technical Secretary: Vesna Šaranović Technical Support: "Grafit" Novi Sad

UDC and descriptors prepared by: the Library of the Faculty of Medicine, Novi Sad

MEDICAL REVIEW is published two-monthly (six double issues per a year) in the circulation of 1000 copies. Payment for individuals from the territory of Serbia for the year 2015 is 3,000.00 dinars (the VAT being calculated in) and 4,000.00 dinars for the individuals outside the territory of Serbia, and 8,000.00 dinars (+ the VAT) for institutions. The payments are to be made to the account number 340-1861-70 or 115-13858-06, with the remark "Additional membership fee for the Medical Review".

Copyright \* Društvo lekara Vojvodine Srpskog lekarskog društva Novi Sad 1998.

The manuscripts can be submited on the web-page: aseestant.ceon.rs/index.php/medpreg/. Address Editorial: Društvo lekara Vojvodine Srpskog lekarskog društva, 21000 Novi Sad, Vase Stajića 9,

Tel. 021/521-096; 063/81 33 875, E-mail: dlv@neobee.net; Web: www.dlv.org.rs

#### MEDICINSKI PREGLED

### ČASOPIS DRUŠTVA LEKARA VOJVODINE SRPSKOG LEKARSKOG DRUŠTVA PRVI BROJ JE ŠTAMPAN 1948. GODINE.

Glavni i odgovorni urednik LJILJA MIJATOV UKROPINA

Pomoćnik urednika za kliničke grane: PETAR SLANKAMENAC Pomoćnik urednika za imidžing metode: VIKTOR TILL Pomoćnici urednika: BOJANA KRSTONOŠIĆ BOJAN ZARIĆ

#### REDAKCIJSKI ODBOR

OKAN AKHAN, Ankara ANDREJ ALEKSANDROV, Birmingham STOJANKA ALEKSIĆ, Hamburg VLADO ANTONIĆ. Baltimor ITZHAK AVITAL, Bethesda KAREN BELKIĆ, Stockholm JEAN-PAUL BEREGI, Lille Cedex HELENA BERGER, Ljubljana JELA BOROTA, Novi Sad MILAN BREBERINA. Novi Sad RADOVAN CVIJANOVIĆ. Novi Sad GROZDANA ČANAK, Novi Sad IVAN DAMJANOV, Kansas City DRAGAN DANKUC, Novi Sad OMER DEVAJA, Meidstone GORDANA DEVEČERSKI, Novi Sad

SRĐAN ĐURĐEVIĆ, Novi Sad
VERA GRUJIĆ, Novi Sad
IRENA HOČEVAR BOLTEŽAR, Ljubljana
TATJANA IVKOVIĆ LAZAR, Novi Sad
MARINA JOVANOVIĆ, Novi Sad
DRAGAN KATANIĆ, Novi Sad
ALEKSANDAR KIRALJ, Novi Sad
ALEKSANDAR KNEŽEVIĆ, Novi Sad
DRAGAN KOVAČEVIĆ, Novi Sad

PETAR DRVIŠ, Split

MIRJANA ĐERIĆ, Novi Sad

JORGE MANUEL COSTA LAINS, Coimbra VELJKO MARIĆ, Foča SMILJANA MARINKOVIĆ, Novi Sad VLADIMIR MARTINEK, Bad Aibling SINIŠA MASLOVARA, Osijek LJILJA MIJATOV UKROPINA, Novi Sad MIROSLAV MILANKOV, Novi Sad

IGOR MITIĆ, Novi Sad NADA NAUMOVIĆ, Novi Sad AVIRAM NISSAN, Ein Karem ANA OROS, Novi Sad

VERA JERANT PATIĆ, Novi Sad LJUBOMIR PETROVIĆ, Novi Sad MIHAEL PODVINEC, Basel JOVAN RAJS, Danderyd

PETAR E. SCHWARTZ, New Haven MILAN SIMATOVIĆ, Banja Luka TOMAŠ SKRIČKA. Brno

PETAR SLANKAMENAC, Novi Sad ALEXANDER STOJADINOVIĆ, Glen Alen

VIKTOR TILL, Novi Sad TIBOR TOT, Falun

TAKASHI TOYONAGA, Kobe

KONSTANTIN VIKTOROVIĆ SUDAKOV, Moskva

NADA VUČKOVIĆ, Novi Sad ZORAN VUJKOVIĆ, Banja Luka PETAR VULEKOVIĆ, Novi Sad

Lektor za srpski jezik: Dragica Pantić Lektor za engleski jezik: Jasminka Anojčić Tehnički sekretar: Vesna Šaranović Tehnička podrška: "Grafit", Novi Sad

Izrada UDK i deskriptora: Biblioteka Medicinskog fakulteta, Novi Sad

MEDICINSKI PREGLED izlazi dvomesečno (šest dvobroja godišnje), u tiražu od 1000 primeraka. Pretplata za pojedince sa teritorije Srbije za 2015. godinu iznosi 3.000,00 dinara (sa uračunatim PDV-om), a 4.000,00 dinara za pojedince van teritorije Srbije, a za ustanove 8.000,00 dinara (uz dodavanje PDV-a). Uplate se vrše na račun broj 340-1861-70 ili 115-13858-06, s naznakom "Dodatna članarina za Medicinski pregled". Copyright ® Društvo lekara Vojvodine Srpskog lekarskog društva Novi Sad 1998.

Prijem rukopisa vrši se u elektronskoj formi na stranici: aseestant.ceon.rs/index.php/medpreg/.
Adresa Redakcije: Društvo lekara Vojvodine Srpskog lekarskog društva,
21000 Novi Sad, Vase Stajića 9, Tel. 021/521-096; 063/81 33 875
E-mail: dlv@neobee.net; Web: www.dlv.org.rs

#### $M\ E\ D\ I\ C\ A\ L\quad R\ E\ V\ I\ E\ W$

JOURNAL OF THE SOCIETY OF PHYSICIANS OF VOJVODINA OF THE MEDICAL SOCIETY OF SERBIA Novi Sad Vase Stajića 9 Serbia

Med Pregl 2015; LXVIII (3-4): 75-146. Novi Sad: March-April..

#### **CONTENTS**

EDITORIAL	
Dragan Dankuc HISTORY OF OTOSURGERY - THE 20 <sup>th</sup> CENTURY – HISTORY OF MASTOID SURGERY AND TYMPANOPLASTY	79-84
ORIGINAL STUDIES	
Radoslav Gajanin, Živorad Gajanin, Zoran Vujković, Vesna Gajanin, Zdenka Gojković and Vesna Ljubojević IMMUNOHISTOCHEMICAL EXPRESSION OF P16INK4a IN INFLAMMATORY, PRENEOPLASTIC AND NEO-PLASTIC CERVICAL LESIONS	85-92
Stanislav Škrkar, Milena Mikalački, Nebojša Čokorilo and Mirela Erić ANALYSIS OF DIFFERENCES IN BLOOD PRESSURE OF WOMEN BELONGING TO DIFFERENT AGE GROUPS.	93-97
Milana Jaraković, Bojan Mihajlović, Snežana Čemerlić, Filip Ađić, Miroslava Sladojević and Bogoljub Mihajlović THE LEVEL OF GRAMMAR SCHOOL STUDENTS' KNOWLEDGE ON CARDIOVASCULAR DISEASE RISK FACTORS	98-102
Aleksandar Knežević, Tatjana Salamon, Miroslav Milankov, Srđan Ninković, Milica Jeremić Knežević and Snežana Tomašević Todorović ASSESSMENT OF QUALITY OF LIFE IN PATIENTS AFTER LOWER LIMB AMPUTATION	103-108
PROFESSIONAL ARTICLES	
Katarina Nikoletić, Jasna Mihailović, Emil Matovina, Radmila Žeravica and Dolores Srbovan RELIABILITY OF POSITRON EMISSION TOMOGRAPHY-COMPUTED TOMOGRAPHY IN EVALUATION OF TESTICULAR CARCINOMA PATIENTS	109-115
Srđan Ninković, Snežana Avramov, Vladimir Harhaji, Mirko Obradović, Miodrag Vranješ and Miroslav Milankov INFLUENCE OF DIFFERENT LEVELS OF SPORTS ACTIVITIES ON THE QUALITY OF LIFE AFTER THE RECONSTRUCTION OF ANTERIOR CRUCIATE LIGAMENT	116-121
Ivana B. Hrnjaković Cvjetković, Dejan Cvjetković, Aleksandra Patić, Nataša Nikolić, Sandra Stefan Mikić and Vesna Milošević CHIKUNGUNYA – A SERIOUS THREAT FOR PUBLIC HEALTH	122-125
CASE REPORTS	
Vesna Janevska, Liljana Spasevska, Milan Samardziski, Violeta Nikodinovska, Julija Zhivadinovik and Elizabeta Trajkovska FROM ANEURYSMAL BONE CYST TO TELANGIECTATIC OSTEOSARCOMA WITH METASTASIS IN INGUINAL LYMPH NODES – CASE REPORT	127-132
Milana Obradović Tomašev, Mladen Jovanović and Aleksandra Popović PYODERMA GANGRENOSUM IN BURNED PATIENT - CASE REPORT	133-136
Ivica Lalić, Mirko Obradović, Mirka Lukić Šarkanović and Vladimir Đan	137-142

DEFINITE MANAGEMENT OF BILATERAL LOWER LEG NONUNION FRACTURES BY ILIZAROV APPARATUS IN POLYTRAUMATIZED PATIENT – CASE REPORT.....

#### M E D I C I N S K I P R E G L E D ČASOPIS DRUŠTVA LEKARA VOJVODINE SRPSKOG LEKARSKOG DRUŠTVA Vase Stajića 9

Med Pregl 2015; LXVIII (3-4): 75-146. Novi Sad: mart-april.

SADRŽAJ

IIVO	DNIK
$\mathbf{o} \mathbf{v} \mathbf{o}$	DININ

Novi Sad

Dragan Dankuc ISTORIJAT OTOHIRURGIJE – XX VEK - ISTORIJAT MASTOIDNE HIRURGIJE I TIMPANOPLASTIKE	79-84
ORIGINALNI NAUČNI RADOVI	
Radoslav Gajanin, Živorad Gajanin, Zoran Vujković, Vesna Gajanin, Zdenka Gojković i Vesna Ljubojević IMUNOHISTOHEMIJSKA EKSPRESIJA p16INK4a U INFLAMACIJSKIM, PRENEOPLASTIČNIM I NEOPLASTIČNIM LEZIJA- MA GRLIĆA MATERICE	85-92
Stanislav Škrkar, Milena Mikalački, Nebojša Čokorilo i Mirela Erić ANALIZA RAZLIKA U KRVNOM PRITISKU KOD ŽENA IZ RAZLIČITIH STAROSNIH GRUPA	93-97
Milana Jaraković, Bojan Mihajlović, Snežana Čemerlić, Filip Ađić, Miroslava Sladojević i Bogoljub Mihajlović NIVO ZNANJA UČENIKA GIMNAZIJE O FAKTORIMA RIZIKA ZA KARDIOVASKULARNE BOLESTI	98-102
Aleksandar Knežević, Tatjana Salamon, Miroslav Milankov, Srđan Ninković, Milica Jeremić Knežević i Snežana Tomašević Todorović PROCENA KVALITETA ŽIVOTA PACIJENATA NAKON AMPUTACIJE DONJIH EKSTREMITETA	103-108
STRUČNI ČLANCI	
Katarina Nikoletić, Jasna Mihailović, Emil Matovina, Radmila Žeravica i Dolores Srbovan POUZDANOST POZITRONSKE EMISIONE TOMOGRAFIJE - KOMPJUTERIZOVANE TOMOGRAFIJE U EVALUACIJI OBOLE- LIH OD KARCINOMA TESTISA	109-115
Srđan Ninković, Snežana Avramov, Vladimir Harhaji, Mirko Obradović, Miodrag Vranješ i Miroslav Milankov UTICAJ RAZLIČITIH NIVOA SPORTSKE AKTIVNOSTI NA KVALITET ŽIVOTA POSLE REKONSTRUKCIJE PREDNJEG UKR- ŠTENOG LIGAMENTA	116-121
Ivana B. Hrnjaković Cvjetković, Dejan Cvjetković, Aleksandra Patić, Nataša Nikolić, Sandra Stefan Mikić i Vesna Milošević ČIKUNGUNIJA - OZBILJNA PRETNJA ZA JAVNO ZDRAVLJE	122-125
PRIKAZI SLUČAJEVA	
Vesna Janevska, Liljana Spasevska, Milan Samardziski, Violeta Nikodinovska, Julija Zhivadinovik i Elizabeta Trajkovska OD ANEURIZMALNE KOŠTANE CISTE DO TELANGIEKTATIČNOG OSTEOSARKOMA SA METASTAZOM U INGVINALNIM LIMFNIM ČVOROVIMA – PRIKAZ SLUČAJA	127-132
Milana Obradović Tomašev, Mladen Jovanović i Aleksandra Popović PIODERMA GANGRENOZUM KOD PACIJENATA SA OPEKOTINAMA – PRIKAZ SLUČAJA	133-136
Ivica Lalić, Mirko Obradović, Mirka Lukić Šarkanović i Vladimir Đan DEFINITIVNO ZBRINJAVANJE BILATERALNIH NESRASLIH PRELOMA POTKOLENICA APARATOM PO ILIZAROVU KOD PACIJENTA SA POLITRAJIMOM – PRIKAZ SLJIČAJA	137-142

Srbija

## EDITORIAL *UVODNIK*

Clinical Centre of Vojvodina, Novi Sad Department of Ear, Nose and Throat Diseases University of Novi Sad, Faculty of Medicine Editorial Uvodnik UDK 616.21-089"19"(091)

## HISTORY OF OTOSURGERY – THE 20<sup>th</sup> CENTURY HISTORY OF MASTOID SURGERY AND TYMPANOPLASTY

ISTORIJAT OTOHIRURGIJE – XX VEK ISTORIJAT MASTOIDNE HIRURGIJE I TIMPANOPLASTIKE

#### **Dragan DANKUC**

#### Introduction

During the 20<sup>th</sup> century, otology became an essentially surgical specialty. The combination of antibiotics, asepsis, reliable anesthesia and the operating microscope heralded the modern era of microsurgery.

#### **Mastoid Surgery**

At the beginning of the 20<sup>th</sup> century, the definition of various types of mastoid surgery was described in relation to the encountered pathology, notably acute mastoiditis, cholesteatoma, and chronic otitis media. New approaches were presented in 1906. Charles Joseph Heath [1] (1856-1934), from London and William Sohier Bryant [2] (1861-1956), from New York published reports of "modified radical" operations independently, whereby they advocated the posterior meatal wall removal in order to establish an opening from the antrum to the meatus, and preservation of a "bridge" of the deep meatal and outer attic wall, thus preserving the eardrum and ossicles.

In 1910, Gustav Bondy [3] (1870-1954), an Austrian surgeon extended the bone excision to include the outer attic wall and bridge in order to exteriorize disease localized to the attic and antrum. His aim was to preserve at least the pars tensa and the ossicles if possible. After clearing the disease, he turned the meatal skin flaps to cover the exposed bodies of the incus and malleus, or if those had been removed because of disease, to close off the defect between epitympanum and mesotympanum. A meatoplasty was always performed. Bondy's operation was the forerunner of the contemporary concept of a modified radical mastoidectomy. It attracted little interest during the 1920s and 1930s but was revived by Julius Lempert [4] (1890-1968), New

York in 1938, by Alexis Tumarkin [5] (1900-1990), Liverpool as an "atticotomy" in 1948 and by Shirley Harold Baron [6] (1904-1979), San Francisco in



**Figure 1.** Sir Charles Ballance (1856-1936) *Slika 1. Ser Čarls Balans (1856-1936)* 

#### Abbreviations

TORP – total ossicular replacement prosthesis PORP – partial ossicular replacement prosthesis

1949. Nowadays the operation of modified radical mastoidectomy is still frequently practiced; however, its conception is rarely related to the name of Gustav Bondy.

The incisions of early mastoid operations were mostly postaural. Fritz Thies [7, 8] (1873-1957), from Leipzig claimed in 1908 that the endaural approach to radical mastoidectomy was his invention but the earliest record of an endaural incision can be found in the writing of Johannes Kessel [9] from Jena in 1885.

In 1926, René Jacquot [10] from Lyon published his thesis about the history of trepanation of the mastoid apophysis and three years later William Mollison [1] from London reviewed the history of mastoid operation and summarized the contemporary treatment of the meatus and cavity. He noted that the narrowing of the meatus could be avoided by packing, tubes or the use of skin-grafts as pioneered by Sir Charles Ballance and that the bony cavity was filled with periosteal flaps, skin flaps, fat grafts or temporalis muscle turned down into the cavity.

At the same time when advances in surgery of the temporal bone were being made, attention was

**Figure 2.** Julius Lempert (1890-1968) *Slika 2.* Žulijus Lemper (1890-1968)

successfully directed to the management of intracranial complications of mastoid infection. Meningitis and subdural abscess were lethal but brain abscess, extradural abscess and lateral sinus thrombosis were conditions that became amenable to surgery. Sir Charles Ballance (1856-1936) wrote about "suppuration in the temporal bone" in his two-volume set Essays on the Surgery of the Temporal Bone, published in 1919.

The surgery of brain abscess reached its zenith in 1922 when "Brain Abscess, its Surgical Pathology and Operative Technique" written by the American neurosurgeon Wells Phillips Eagletion (1865-1946) was published. During the early part of the 20th century, there was some controversy as to whether intracranial pus should be drained via mastoidectomy or separately via craniotomy. In general, these abscesses were drained via the mastoid, the technique being to follow the discharging tract intracranially and to open the abscess cavity with a trocar and cannula.

By the 1930s the essential indications for mastoid surgery had been established. The next stage in the history of mastoid disease and surgery was associated with the radical change in the acute disease brought about by the introduction of antibiotics and the reappraisal of surgical techniques was made possible by the use of operating microscope and the



**Figure 3.** Fritz Zöllner (1901-1986) *Slika 3.* Fric Celner (1901-1986)



**Figure 4.** Horst Wüllstein (1906-1986) *Slika 4.* Horst Vilštajn (1906-1986)

general use of electrical drill in the 1950s. The American otologist William F. House [12] (1923-2012) from Los Angeles wrote that it had a revolutionary impact on mastoid surgery. In the 1960s, an air-driven hand piece replaced the conventional, belt-driven one, giving more flexibility in speed and allowing each step of mastoidectomy to be done with different sizes of drills.

#### **Tympanoplasty**

The term "tympanoplasty" was first used in 1952 by Horst Wüllstein [13] (1906-1986) from Würzburg to describe surgical reconstructions of the middle ear hearing mechanism, which had been impaired or destroyed by suppurative disease.

It is interesting that the principles of the middle ear sound-pressure transformer mechanism, as described by Hermann von Helmholtz, were not appreciated by those striving to restore hearing throughout the first half of the 20th century. The mechanics of the fenestrated ear remained obscure until the Hungarian Nobel Prize winner Gyorgy von Békésy (1899-1972) and Arthur L. Juers, from Louisville, Kentucky, began to study the problem. Arthur Juers [14] noted in 1948 that the drum membrane of the fenestrated ear had to be intact "to protect the round window somewhat from sound pressure". In 1950, Hallowell Davis (1896-1992) and Theo E. Walsh [15] from St Louis, Missouri, defined the residue of unrestored conductive loss after successful fenestration as being "due to loss of the



**Figure 5.** Georges Portmann (1890-1986) *Slika 5. Džordž Portman (1890-1986)* 

impedance matching mechanism of the drum membrane, ossicular chain and the oval window". Thus the two basic principles of tympanoplasty were defined, namely "sound protection for the round window" and "sound pressure transformation for the oval window".

The next stage in the application of these principles came from Germany in 1950, when Walter Rudolf Moritz [16] first described the use of pedicled skin flaps to construct a closed middle ear cavity in cases of chronic suppuration in order to provide shielding of the round window. This idea was quickly taken up by Fritz Zöllner [17, 18] (1901-1986) from Freiburg in 1951 and Horst Wüllstein [19, 20] in 1952. The latter advocated the use of free skin grafts, either from the meatus or from postaural skin and described his famous five types of tympanoplasty. The grafts were used to repair the tympanic membrane and close the tympanum and were positioned as free "onlay" grafts over the membrane remnant or whatever elements of the ossicular chain remained after surgical excision of the disease (types 1-3). If only a mobile footplate remained, this was left exteriorized and the skin graft was positioned so as to create a round window baffle (type 4). If the stapes was fixed by tympanosclerosis or otosclerosis, a fenestration was performed (type 5).

Following the technique introduced by Siegfried Unterberger [21] (1893-1979) from Klagenfurt in 1954, Fritz Zöllner also used fascia lata in 1956 and Simson Hall recommended autologous cheek mu-



**Figure 6.** James L. Sheehy (1926-2006) *Slika 6. Džejms Šihi (1926-2006)* 

cosa in 1958. After the first attempt by Urban Örtegren [22, 23] (1921-1991) from Lund in 1958, Hans Heermann [24] (1900-1996) from Essen popularized the use of temporalis fascia in 1961, as did Lloyd A. **Stoors** from Lubbock, Texas. Claros Domenech from Barcelona and Ettore Bocca [25] (1914-2003) from Milan both introduced autologous periosteum in 1959. John Shea and Harold G. Tabb (1919-2004) from New Orleans described the use of vein graft independently in 1960. John Shea used the "underlay" technique for the first time. Jordan C. Ringenberg from Grand Rapids, Michigan, described the use of ear lobe fat in 1962. Claus Jansen [26] (1921-2001) from Gummersbach used cartilage and perichondrium in 1963. Victor Goodhill [27] (1911-1995) from Los Angeles promoted the use of tragal perichondrium in 1964. The best "take rates" reported were between 70 and 90 per cent and the most widely used grafting substance was temporalis fascia.

The first homograft tympanic membrane was inserted by Ned Chalat in Detroit in 1964 and the "en bloc" homograft tympanic membrane with ossicles was reported by Christian Betow in Berlin in the same year. The technique was popularized by Jean Marquet [28] (1928-1991) in Antwerp.

The reconstruction of the ossicular chain, often named "columellisatio" was close to the reconstruction of the tympanic membrane in tympanoplasties. Many different materials were proposed up to the end of the 20<sup>th</sup> century. Heinz Utech from Hamburg

used cartilage for ossicular reconstruction in 1960. Carlo Zini from Parma made homograft ossicles from teeth. Homograft ossicles results obtained in the large series were comparable to the use of other more readily obtainable tissues. However, the technique did not gain wide acceptance despite the availability of material through tissue banks created by Michel Portmann and Gay Lacher in Bordeaux, Dietrich Plester (b. 1922) in Tübingen, Gilbert Sedee (b. 1919) in Utrecht, Ugo Fisch in Zurich, Rodney Perkins in Palo Alto and Mansfield F. W. Smith (b. 1929) in San José.

Since the late 1950s attention has been directed towards the use of heterograft nasal cartilage and other implant materials, such as polyethylene, stainless steel wire, Teflon®, proplast and ceramic as a means of reconstructing the ossicular chain. The concept of total ossicular replacement prosthesis (TORP) to produce a columella from the tympanic membrane to the oval window and partial ossicular replacement prosthesis (PORP) from the stapes head to the tympanic membrane were introduced in the early 1970s. In 1971 David F. Austin [29] from Chicago presented non-absorbable plastic sheeting, such as polyethylene, Teflon® and Silastic® to prevent adhesions and to help maintaining of an aerated middle ear. Absorbable substances such as Gelfoam® and Gelfilm® were advocated originally by Horst Wüllstein in 1960.

In the surgical treatment of chronic suppurative otitis media, it became apparent that there was no single operative technique that could be applied in all cases. Each case needed a careful evaluation and decision as to whether the disease could be removed via the ear canal or whether some form of mastoidectomy together with tympanoplasty was required. If a mastoidectomy was considered necessary, two basic surgical techniques evolved: the "canal wall down – open technique" and the "canal wall up – closed technique" procedures. The former is an extension of the modified radical mastoidectomy developed by Gustav Bondy and the latter was introduced initially by Claus Jansen [30, 31] in 1957 and adapted by James L. Sheehy [32] (1926-2006) in Los Angeles in 1958. The canal wall up technique, or combined approach tympanoplasty was aimed at preserving the posterior bony external auditory canal wall and the tympanic sulcus, thus avoiding an exteriorized mastoid cavity. The critical area of the sinus tympani was approached via a "posterior tympanotomy". In 1971 Gordon Smyth [33] (1929-1992) from Belfast presented a review of the techniques and a greater tendency to stage the operation, thus giving an opportunity to re-explore for residual disease after an interval of time.

This change resulted in a swing towards the canal wall down mastoidectomy with reconstruction techniques. Some large cavities became prone to recurrent infection due to incomplete epithelialization; therefore, cavity obliteration and posterior canal wall reconstruction techniques were redevel-

oped to avoid this problem. These techniques included the use of autologous cancellous iliac crest bone grafts, allogeneic femoral cortical bone chips and a variety of pedicled muscle-periosteal transposition and rotation flaps. The outer attic and posterior canal walls were repaired with autologous or allogeneic cartilage, mastoid bone, mastoid bone pate, and ceramic and titanium materials.

Numerous authors report on various methods of reconstruction of the posterior wall of the external

auditory canal and its removal.

In 1959, Schüller and Singer performed the reconstruction by using an autologous iliac crest bone graft, and Wullstein used a homograft septal cartillage in 1961. Mahoney and Meuser suggested application of methacrylate in 1962, whereas Marquet and Pulec-Reams applied a homograft of the tympanic canal in 1966 and 1977, respectively. Lapido described a technique applying muscle-periosteumbone flap in 1968. Shea and Gardner used femoral head fragments obtained from a bone bank in 1970. Aboulker and Marquet, as well as Perkins performed reconstruction of the posterior wall of the auditory canal by applying an autologous mastoid bone powder in 1975.

The new era in reconstruction of the posterior bone wall of the meatus started in 1979 with S. Wullstein, who first applied bio-materials. Diverse materials have been used, such as porous plastic (proplast® - plastiport®, Johns, 1981, ceramics (ceravital® - hydroxylapatite®) used by Gersdorff, Lacher, Reck in 1983 and by Grote and Magnan in 1984. In 1990, Robier and Helms and Babighian applied corail® and ionomer®, respectively. Magnan applied titane® for reconstruction of the posterior bone wall of the external

auditory canal in 1995.

F. R. Guilford [34] was the first to describe the technique of temporary removal of the posterior

bone wall of the external auditory canal en block. which is then put back into its anatomic place after elimination of pathological process in the mastoid and middle ear. Considering the advantages and disadvantages of open and closed technique tympanoplasty, many otosurgeons have been applying this method. Schnee [35–37] first applied the technique of displacement of the posterior bone wall of the external auditory canal (osteoplastic mastoidectomy) in 1963, 1964 and 1969. Lapidot and Brandow [38], Richards [39] and Lin [40] also applied mobilization and repositioning of the bone canal in 1966, 1972 and 1990, respectively. Temporary removal and subsequent reconstruction of the posterior bone wall of the external auditory canal was applied by numerous authors, such as Gerlach [41] in 1969, Portmann [42] in 1979, S. Wullstein [43–45] in 1972, 1973 and 1974, Feldmann [46, 47] in 1977 and 1978, Tange [48] in 1988, Mercke [49] in 1987 and Babighian [50] in 1992.

Tympanoplasty has been applied in order to eliminate the pathological process in the middle ear at the Department of Ear, Nose and Throat Diseases in Novi Sad for more than fifty-seven years, i.e. since 1957. This method was introduced at our Department by Radivoj Topolac [51]. The combined method, i.e. mobile-bridge tympanoplasty has been applied at our Department since 1998. This technique was introduced by Dragan Dankuc [52, 53]. This method was introduced as a result of increased incidence of recurrent cholesteatoma after closed technique tympanoplasty procedures and it is aimed at eliminating the pathological process in the middle air and preserving the posterior wall of the external auditory canal. Furthermore, in case of posterior bone wall destruction or injury its reconstruction is performed using autologous mastoid cortical bone

and cartilage graft.

#### References

- 1. Heath CJ. The cure of chronic suppuration of the midlle ear without removal of the drum or ossicles or loss of hearing. Lancet. 1906;2:353.
- 2. Bryant WS. The radical mastoid operation modified to allow the preservation of normal hearing. Trans Am Otol Soc. 1906;10:292-5.
- 3. Bondy G. Totalaufmeisselung mit Erhaltung von Trommelfell und Gehörknöchelchen. Monatsschr Ohrenheilkd. 1910:44:15-23.
- 4. Lempert J. Improvement of hearing in cases of otosclerosis: new one-stage surgical tecnique. Arch Otolaryngol. 1938;28:42-97.
- 5. Tumarkin A. Transmeatal attico-antrotomy in chronic tympno-mastoid suppuration. J Laryngol Otol. 1948;62:316-30.
- 6. Baron S. Modified radical mastoidectomy. Arch Otolaryngol. 1949;49:280-302.
  - 7. Thies F. Diskussion. Verhandl Dtsch Otol Ges. 1908;52-4.
- 8. Thies F. Jr. Die Radikaloperation durch den äusseren Gehörgang. Zeitschr Hals Nas Ohrenheilk. 1933;33:459-75.
- 9. Kessel J. Ueber die Otorrhoe und ihre Behandlung. XXII Wissenschaftliche Rundschau. Arch Ohrenheil. 1885;22:286.

- 10. Jacquot R. Histoire de la trépanation de l'apophyse mastoïde [thesis]. Lyon: Bosc; 1926.
- 11. Mollison WM. A brief survey of the history of the mastoid operation. J Laryngol Otol. 1930;45:95-101.
- 12. House WF. Forty years of ear after ear, year after year. Otolaryngol Head Neck Surg. 1996;114:717-9.
- 13. Wullstein HL. Die Eingriffe zur Gehörverbesserung. In: Uffenorde W. Anzeige und Ausführung der Eingriffe an Ohr, Nase und Hals. 2nd ed. Stuttgart: Thieme; 1952. p. 227-58.
- 14. Juers AL. Observations on bone conduction in fenestration cases. Ann Otol Rhinol Laryngol. 1948;57:28-40.
- 15. Davis H, Walsch TE. The limits of improvement of hearing following the fenestration operation. Laryngoscope. 1950;60:273-295.
- 16. Moritz W. Hörverbessernde Operationen bei chronischentzündlichesn Prozessen beider Mittelohren. Z Laryngol Rhinol Otol. 1950;29:578-83.
- 17. Zöllner F. Die Radikal-Operation mit besonderem Bezug auf die Hörfunktion. Z Laryngol Rhinol Otol. 1951;30:104-11.
- 18. Zöllner F. The principles of plastic surgery on the sound-conducting apparatus. J Laryngol Otol. 1955;69:637-52.

- 19. Wullstein H. Operationen am Mittelohr mit Hilfe des freien Splatlappentransplantates. Arch Ohren Nasen Kehlkopfheilkd. 1952;161:422-35.
- 20. Wullstein H. Theory and practice of tympanoplasty. Laryngoscope. 1956;66:1076-93.
- 21. Unterberger S. Zur Paukenplastik. Monatsschr Ohrenheilk Laryngol. 1955;89(1):41-2.
- 22. Örtegren U. Trumhinneplastik. Forhandlingar Svensk Otolaryngol Förening. 1958;59:16-18 (Swedish).
- 23. Ortegren U. Myringoplasty. Acta Otolaryngol Suppl. 1964;188:234-7.
- 24. Heermann H. Trommelfellplastik mit Fasciengewebe vom Musculus temporalis nach Begradigung der vorderen Gehörganswand. HNO. 1961;9:136-7.
- 25. Bocca E, Cis C, Zernotti E. L'impiego di lembi liberi di periostio nella timpanoplastica Arch Ital Otol. 1959;70(Suppl 40):205-11.
- 26. Jansen C. Cartilage tympanoplasty. Laryngoscope. 1963;73:1288-302.
- 27. Goodhill V, Brockman SJ. Tympanoplasty with perichondral graft. Arch Otolaryngol. 1964;79:131-7.
- 28. Marquet J. Reconstructive micro-surgery of the ear drum by means of a tympanic membrane homograft. Acta Otolaryngol 1966;62:459-64.
- Austin DF. Ossicular reconstruction. Arch Otolaryngol. 1971;94:525-35.
- 30. Jansen C. Über Radikaloperation und Tympanoplastik. Sitzungber Fortbild Arz OBV. 1958. p. 18-22.
- 31. Jako G. The posterior route to the middle ear: posterior tympanotomy. Laryngoscope. 1967;77:306-16.
- 32. Sheehy J. The intact canal wall technique in management of aural cholesteatoma. J Laryngol Otol. 1970;84:1-31.
- 33. Smyth GDL, Kerr AG, Goodey RJ. Current thoughts on combined approach tympanoplasty. Part III: technical aspects of posterior tympanotomy. J Laryngol Otol. 1971;85:1013-20.
- 34. Guilford FR. Obliteration of the cavity and reconstruction of the auditory canal in temporal bone surgery. Trans Am Acad Ophthalmol Otolaryngol. 1961;65:114-22.
- 35. Schnee IM. Tympanoplasty: a modification in technique. Arch Otolaryngol. 1963;77:87-91.
- 36. Schnee IM. Choice of technic in tympanoplasty. Eye Ear Nose Throat Mon. 1964;43:43-7.
- 37. Schnee IM. Methods and results of tympanoplasty. J Med Soc N J. 1969;66:616-8.

Rad je primljen 22 II 2015. Prihvaćen za štampu 22. II 2015. BIBLID.0025-8105:(2015):LXVIII:3-4:79-84.

- 38. Lapidot A. Brandow EC. A method for preservation the posterior canal wall and bridge in surgery for cholesteatoma: preliminary report. Acta Otolaryngol. 1966;62:88-92.
- 39. Richards SH. Tympanoplasty results following the mobile bridge technique. Trans Am Acad Ophthalmol Otolaryngol. 1972;76:153-9.
- 40. Lin IF. A new external canal wall preserving method for antral cholesteatoma surgery: the osteocutaneus flaps. Kao Hsiung I Hseneh Tsa Chih. 1990;6:149-54.
- 41. Gerlach H. Die hintere Gehörgangswand bei der Tympanoplastik. Monatsschr Larvngol Rhinol Otol. 1969;48:214-8.
- 42. Portmann M. The ear and temporal bone. New York: Masson: 1979
- 43. Wullstein SR. Die osteoplastische Epitympanotomie und ihre Resultate. Arch Ohren-Nasen-Kehlkopfheilkd. 1972; 202:655-8.
- 44. Wullstein SR. Die osteoplastische Epitympanotomie und die Pathologie der Mittelohren, 1. Teil: Das operative Vorgehen. Laryngol Rhinol Otol. 1973;52:34-43.
- 45. Wullstein SR. Osteoplastic epitympanotomy. Ann Otol Rhinol Laryngol. 1974;83:663-9.
- 46. Feldmann HH. Osteoplastische Meato-Attiko-Antrotomie. Laryngol Rhinol Otol. 1977;56:786-95.
- 47. Feldmann HH. Osteoplastic approach in chronic otitis media by means of microsurgical reciprocating saw. Clin Otolaryngol Allied Sci. 1978;3:515-20.
- 48. Tange RA. The microsaw and fibrin sealant in middle ear surgery. In: Babighain G, Veldmann J. Transplants and implants in otology. Amsterdam: Kugler; 1988. p. 209-11.
- 49. Mercke U. The cholesteatomatous ear one year after surgery with obliteration technique. Am J Otol. 1987;8:534-6.
- 50. Babighian G. Posterior and attic wall osteoplasty in canal wall up tympanoplasty. J Laryngol Otol. 1992;106:954-9.
- 51. Topolac R. Cholesteatoma as a surgical problem. Cholesteatoma and mastoid surgery. In: Tos M, Thomsen J, Peitersen E, editors. Proceedings of the Third International Conference on Cholesteatoma and Mastoid Surgery held in Copenhagen, Denmark. Amsterdam, Berkeley, Milano: Kugler & Ghedini Publications; 1989. p. 849-51.
- 52. Dankuc D, Vlaški Lj, Komazec Z. Techniques and results of surgical treatment cholesteatoma of middle ear. Med Pregl. 2008;61(Suppl 2):13-20.
- 53. Dankuc D, Milošević D, Savić Lj. Istovremena egzokranijalna i endokranijalna otogena komplikacija. Med Pregl. 2000;53(7-8):409-12.

# ORIGINAL STUDIES ORIGINALNI NAUČNI RADOVI

Clinical Center Banja Luka, University of Banja Luka
Faculty of Medicine, the Republic of Srpska, Bosnia and Herzegovina<sup>1</sup>
General Hospital, Kotor Varoš, the Republic of Srpska, Bosnia and Herzegovina<sup>2</sup>
University of Banja Luka, Faculty of Medicine, the Republic of Srpska<sup>3</sup>

Original study

Originalni naučni rad

UDK 618.146-006-091.8

DOI: 10.2298/MPNS1504085G

### IMMUNOHISTOCHEMICAL EXPRESSION OF P16INK4a IN INFLAMMATORY, PRENEOPLASTIC AND NEOPLASTIC CERVICAL LESIONS

IMUNOHISTOHEMIJSKA EKSPRESIJA p16INK4a U INFLAMACIJSKIM, PRENEOPLASTIČNIM I NEOPLASTIČNIM LEZIJAMA GRLIĆA MATERICE

### Radoslav GAJANIN<sup>1</sup>, Živorad GAJANIN<sup>2</sup>, Zoran VUJKOVIĆ<sup>1</sup>, Vesna GAJANIN<sup>3</sup>, Zdenka GOJKOVIĆ<sup>1</sup> and Vesna LJUBOJEVIĆ<sup>1</sup>

#### Summary

Introduction. High-risk human papilloma viruses play a main role in the development of cervical dysplasias and carcinomas. p16INK4a can be considered as a surrogate marker of active highrisk human papillomaviruses infection in dysplastic and neoplastic cells of the cervix. This study was aimed at determining the presence and level of p16INK4a expression in inflammatory, preneoplastic and neoplastic lesions of the cervix. Material and Methods. The study was performed on 109 samples of cervical biopsy. Cervical cancer was diagnosed in 36 patients, 34 patients had a preneoplastic change (dysplasia) in stratified squamous cervix epithelium and a nonspecific inflammatory process was found in 39 patients. In all samples, immunohistochemical analysis using antibodies to p16INK4a was performed. Results. The expression of p16INK4a was verified in all cases of cervical cancer (100%), in 67.65% of dysplastic cervical lesions and in 38.5% of inflammatory lesions. A statistically highly significant difference was found in the presence and level of expression among neoplasic, dysplastic and inflammatory lesions of the cervix ( $\chi^2 = 76.02$ , p < 0.001). The expression was more frequent and had a higher level in neoplastic and high grade dysplastic lesions compared to expression in inflammatory lesions and low grade dysplasias. Conclusion. The analysis of the presence of p16INK4a can differentiate non-neoplastic, high grade preneoplastic and neoplastic changes of the cervix. The use of p16INK4a in interpreting borderline lesions of the cervix can enable a rational therapeutic treatment of patients.

**Key words:** Squamous Intraepithelial Lesions of the Cervix; Uterine Cervical Neoplasms; Uterine Cervicitis; Immunohistochemistry; Cyclin-Dependent Kinase Inhibitor p16; Papillomaviridae; Papillomavirus Infections; Biological Markers.

#### Introduction

Cervical cancer is still at the top of the list of oncologic diseases. Morbidity and mortality are significantly reduced by introducing a program using

#### Sažetak

Uvod. Humani papiloma virusi visokog rizika imaju glavnu ulogu u nastanku displazije i karcinoma cerviksa. p16INK4a se može smatrati "surogat" markerom prisustva aktivne infekcije humanim papiloma virusima visokog rizika u displastičnim i neoplastičnim ćelijama grlića materice. Cilj istraživanja bio je utvrđivanje prisustva i stepena ekspresije p16INK4a u inflamacijskim, preneoplastičnim i neoplastičnim lezijama grlića materice. Materijal i metode. Istraživanje je izvršeno na 109 bioptičkih uzoraka grlića materice. Kod 36 pacijentkinja dijagnostikovan je karcinom grlića materice; kod 34 pacijentkinje je utvrđena preneoplastična promena (displazija) u pločastosojevitom epitelu grlića materice; a kod 39 utvrđen je nespecifični inflamacijski proces. Na svim uzorcima urađena je imunohistohemijska analiza upotrebom antitela na p16INK4a. Rezultati. Ekspresija p16INK4a je verfikovana u svim slučajevima kod pacijentkinja sa karcinomom cerviksa (100%); u 67,65% slučajeva u displastičnim lezijama grlića materice i 38,5% slučajeva u inflamacijskim lezijama. Statistički visoko značajna razlika je prisutna u prisustvu i stepenu ekspresije između neoplastičnih, displastičnih i inflamacijskih lezija grlića materice ( $\chi^2$  = 76,02, p < 0,001). Ekspresija je češća i visokog je stepena u neoplastičnim i displastičnim lezijama, u odnosu na inflamacijske lezije i displazije niskog stepena. Zaključak. Analizom prisustva p16IN-K4a može se diferencirati neneoplastična promena od preneoplastičnih promena visokog stepena i neoplastičnih promena na grliću materice. Upotrebom p16INK4a u interpretaciji graničnih lezija na cerviksu omogućava se racionalan terapijski tretman pacijentkinja. Ključne reči: Skvamozne intraepitelijalne lezije cerviksa; Karcinomi grlića materice; Cervicitis; Imunohistohemija; P16INK4a; Papilomaviride; Infekcije papiloma virusom; Biološki markeri

cytological methods for making early diagnosis of changes. The number of newly diagnosed cases in the world is still significant and there are approximately 400,000 cases annually [1].

#### Abbreviations

HR-HPV – high-risk human papilloma viruses CIN – cervical intraepithelial neoplasia

HPV – human papilloma viruses CDK – cyclin-dependent kinase

RB - retinoblastoma
PAPA - Papanicolaou test
HE - hematoxylin and eosin

The prevalence of preneoplastic lesions of the cervix - cervical intraepithelial neoplasia (CIN) is different and depends on the socioeconomic status, geographical factors, and exposure to risk factors and ranges from 1.05% to 13.7%. CIN is most commonly diagnosed in 20-year old women, carcinoma *in situ* in women aged 25–35 years, and invasive cervical cancer is diagnosed after the age of 40 [2, 3].

Epidemiological risk factors for the development of CIN are similar to those for the development of cervical cancer: multiple sexual partners, early onset of sexual activity, high risk sexual partners, infection with human papilloma viruses (HPV), neoplasm of lower genital tract, previous sexual contacts with persons who had cancer of genital organs, exposure to sexually transmitted diseases, smoking, human immunodeficiency virus (HIV) infection, other forms of immunosuppression, multiparity and long-term use of oral contraceptives [4].

HPVs are the main etiological factor in the occurrence of CIN and cervical cancer. Most of the above mentioned social factors are insignificant in comparison with HPV infection. The analyses have confirmed the presence of HPV in more than 80% of cases in CIN lesions and 99.7% of all invasive cervical cancers. HPV infection is very common and varies depending on the age of the patient.

There are more than 120 types of HPV and half of them cause infections of the anogenital epithelium. Because of their malignant potential, HPVs are classified in low-risk and high-risk categories. In the category of low-risk HPVs, types 6,11,42,43,44 are present and are associated with genital warts and mild dysplasia (CIN 1). The category of high risk HPVs includes types 16, 18, 31, 33, 35, 39, 45, 51, 52, 56, 58, 59, 68, 73, 82, which are associated with the development of severe grade of dysplasias (CIN 2 and CIN 3) and invasive cervical cancer [5].

Different markers and their expression in dysplastic epithelial cells were examined in cytological and histological materials (Ki 67, p53, Cdc6, Mcm5, MN) [6, 7].

Most studies emphasize the major role of HPV in the development of dysplasia and cervical cancer. High-risk HPV, mostly 16 and 18, have been identified in 99% of cervical cancers. Two viral oncogenes, E6 and E7, are expressed in the HPV infected cells. Products of viral oncogenes are involved in the mechanism of genesis of malignant cells. Oncogenic activity of the products of viral genes is based on the interaction with specific cellular proteins. E6 viral protein causes premature degradation of the p53 tumor suppressor protein. Similarly, E7 binds retino-

blastoma (RB) protein and leads to the release of the E2F transcription factor. Functionally, E7 leads to the inactivation of the RB protein. Inactivation of the RB protein (due to E7 or mutations, deletion of the gene) leads to enhanced phosphorylation and expression of cyclin-dependent kinase (CDK) (CDK4 and CDK6). In a normal cell cycle, the activity of CDK4 and CDK6 is tightly regulated by a number of CDKI, including p16INK4a. If the RB protein is inactivated directly, the affected cells release large amounts of growth inhibitor including CDKI (p16INK4a). The cells proliferate despite high levels of p16INK4a. The nature of expression of P16INK4a represents a negative feedback control of RB protein loss. Thus, the loss of function of RB protein results in increased p16INK4a. Inactivation of the RB protein with E7 viral protein leads to increased expression of p16IN-K4a, which can be a sensitive and significant biomarker of active expression of HPV oncogenes. Expression of p16INK4a may be considered as a marker of viral E7 protein activity in the cell. Therefore, p16IN-K4a may be considered as a "surrogate" marker for the presence of active high-risk human papilloma viruses (HR-HPV) infection in dysplastic and neoplastic cells of the cervix [1, 8–10].

The importance of p16INK4a expression in cervical tissue samples has been shown in many studies [11–13]. In cytology, the analysis of p16INK4a expression is done to assess the benefits in terms of triage of patients whose findings on routine cytology are interpreted as boundary cases. In most studies, the sensitivity is similar to HPV testing, but there is a significantly higher rate of specificity of p16INK4a expression in cytologic materials [13–15].

The aim of this study was to determine the presence of p16INK4a expression in inflammatory, preneoplastic (dysplasias) and neoplastic lesions of the cervix, and to determine whether the presence and level of expression of p16INK4a depend on the type of pathological processes in the cervix, the grade of dysplasia of the cervical epithelium and histological type and the grade of invasive cervical cancer.

#### **Material and Methods**

The study was performed on biopsy specimens of patients who were biopted due to pathological Papanicolaou (PAPA) test or colposcopic findings at the Department of Gynecology and Obstetrics, Clinical Center of Banja Luka.

The patients' age was taken from the outpatients' protocols and referrals for histopathologic analysis. Analysis of biopsy tissue samples was performed at the Department of Pathology, Clinical Center of Banja Luka. The material obtained during biopsy was fixed in 10% formalin. After the routine processing, paraffin tissue blocks were made and cut on a microtome in serial sections and stained with hematoxylin and eosin (HE) staining method. The analysis was performed by a binocular micros-

cope Leica (objectives 10x, 25x, 35x, 40x; 10x eyepieces) with the width of the visual field of 1.4 mm.

The nature of changes in the mucosa of vaginal portions was determined (mucosa without changes, inflammation, dysplasia in stratified squamous epithelium, invasive carcinoma of the cervix) for all patients. The classification was made according to the recommendations of the World Health Organization (WHO) [16]

Changes were classified into three groups:

group I - 36 bioptic samples - in which histological analysis revealed the diagnosis of a malignant epithelial tumor of the cervix. Cytological diagnosis and biopsy of changes localized in the cervix were used in the diagnostic procedure before surgical intervention. After the diagnosis had been confirmed and clinical stage of disease determined, the patients underwent surgery. After surgery, histopathological analysis of the removed material was performed, and definitive diagnosis and pathological stage of the disease were determined.

- group II - 34 bioptic samples - in which the histological analysis confirmed the diagnosis of preneoplastic lesions (dysplasia) in the epithelium

of the cervix.

group III - 39 bioptic samples - in which histological analysis revealed the diagnosis of inflammatory lesions in the cervical epithelium (nonspecific inflammation).

In all patients in group I, the following morphological details were defined: type of material in which the definitive histological diagnosis was determined, histological type of the tumor, tumor grade according to the International Federation of Gynecology and Obstetrics (FIGO), depth of stromal invasion and the level of expression of p16<sup>INK4a</sup>.

The type and grade of dysplasia were determi-

ned in all subjects of group II.

The presence and type of benign lesions in the mucous membrane of the cervix were determined in all subjects of group III.

In all samples (from group I, II and III), immunohistochemical analysis was performed using an-

tibody to p16INK4a (Dako, Denmark).

The anti-human p16INK4a monoclonal antibody (clone E6 mtm laboratories AG, Heidelberg, Germany) was used for immunohistochemical analysis. The tissue samples were cut in the microtome (Leica 2000) to the thickness of 2-4 microns and subsequently deparaffinized. Antigen unmasking was performed in a citrate buffer, 0.007M for 40 minutes at 97 degrees Centigrade, pH 6.0. Unblocking was done with 1.5% hydrogen peroxidase for 15 minutes. The slides were stained with primary monoclonal antibody (1: 1000 overnight at 4 degrees Centigrade), and visualization was performed with avidin-biotin kit (Ultra Vision DetectionSystem).

The presence of p16INK4a expression was assessed

in the following way:

The level of p16INK4a expression was evaluated semiquantitatively according to the percentage of epithelial cells showing the expression. Positive reaction involves intensive nuclear and cytoplasmic immunoreaction (coloration).

The level of expression was evaluated to be:

<1% of positive epithelial cells; Score 0-1-5 % of positive epithelial cells; 5-25 % of positive epithelial cells; Score 1-

Score 2->25% of positive epithelial cells. Score 3-

Statistical analysis was performed using SPSS, version 17.0. The descriptive statistical analysis (average value) was used to describe the overall sample as well as individual groups. The differences between the groups were analyzed by using the following tests: Chi square, Wilcoxon signed-rank test and Mann Whitney test.

#### Results

Our study included bioptic material of 109 patients, who had been operated at the Clinical Center of Banja Luka, Department of Obstetrics and Gynecology. The analysis was done at the Department of Pathology and the definitive histopathological diagnosis was established. The study was performed during the period from January 2006 to December 2013.

The first group consisted of materials of 36 patients, who were operated due to invasive squamo-

us cell cervical carcinoma.

The second group consisted of materials of 34 patients who were diagnosed with preneoplastic lesion in cervical samples.

The third group consisted of materials of 39 patients in whom morphologically nonspecific inflammation in the samples of the cervix was diagnosed.

The youngest patient was 23 years old and the oldest 86 years old.

The average age of all patients was 50 years. The youngest patients were in group II and group I, whose average age was 37 and 50 years, respectively. The average age in group III was 61 years (**Table 1**).

The patients in group III were the oldest and they had the diagnosis of nonspecific inflammation. The patients in group III were operated mainly due to the prolapse of uterus, which is most commonly diagnosed in postmenopausal women, thus explaining the age structure of this group of patients. The average age of patients in group II was 37 years and they were diagnosed to have dysplasia of the squamous epithelium of the vaginal portion. The average age of patients in group I, with the diagnosis of squamous cell carcinoma, was 50.78 years.

Mann-Whitney U test was used to determine whether there was a difference in the age of patients having the confirmed diagnosis of invasive squamous cell cervical cancer and preneoplastic lesions. The test showed a statistically significant difference, being U = 214.00, p < 0.005.

The average age of patients with invasive squamous cell carcinoma of the cervix was higher (46.56) years) compared to the patients with preneoplastic

lesion (23.79 years).

<b>Table 1.</b> Characteristics of paties	nts
<b>Tabela 1.</b> Karakteristike pacijen	tkinja

Characteristics of patients		Group I	Group II	Group III
Karakteristike pacijentkinja	ı	Grupa I	Grupa II	Grupa III
Number (n)/Broj (n)		36	34	39
The average age Prosečna starost		50	37	61
Type of the meterial	Uterus/Uterus	33 (91.67%)	/	39 (100%)
Type of the material Vrsta materijala	Conical section Koničan isečak	4 (X 44%)	34 (100%)	/
Histological diagnosis		Squamous cell carcinoma/ <i>Skva-mozni karcinom</i> 35 (97.22%)		Chronic non specific inflammation/ <i>Hronično</i> nespecifično zapaljenje 39 (100%)
Histološka dijagnoza		Adenosquamous carcinoma Adenoskvamozni karcinom 1 (2.78%)	)	
	I	2 (5.56%)	7 (20.59%)	/
Grade/Stepen	II	27 (75%)	10 (29.41%)	/
	III	7 (19.44%)	17 (50%)	/
Average depth of invasion Prosečna dubina invazija		14.43 mm (range 2 – 66 mm/ raspon 2 - 66 mm)	/	/
Expression of p16INK4a Ekspresija p16INK4a		36 (100%)	23 (67.65%)	15 (38.46%)

In most patients in group I, the uterus, as surgical material, was used for the analysis in 33 (91.67%) cases, whereas a conical section of vaginal portion was used in only 3 (8.33%) patients. In all patients of group II (n = 34), surgical material on which the analysis was done was a conical section of the vaginal portion of the cervix. In all 39 patients in group III, surgical material for the analysis was the uterus (**Table 1**).

Squamous cell carcinoma was diagnosed in 35 (97.22%) patients from group I, and only one case (2.78%) of adenosquamous carcinoma was found. As for group II, the diagnosis of severe grade of dysplasia of squamous epithelium (CIN 3) was made in 17 (50%) patients, a moderate dysplasia of squamous epithelium (CIN 2) and mild dysplasia of squamous epithelium (CIN 1) was found in 10 (29.41%) and 7 (20.59%) cases, respectively. Histological diagnosis of chronic nonspecific inflammation of the cervix was made in all 39 (100%) patients from group III (**Table 1**).

The tumors in samples of group I were most frequently moderately differentiated. A medium grade of differentiation was present in 27 (75%) patients. Grade III was verified in 7 (19.44%) patients, while grade I was seen in only 2 (5.56%) cases (**Table 1**).

The depth of invasion in the analyzed material ranged from 2 mm to 66 mm. The average depth of invasion in all patients in group I was 14.43 mm. Most of the patients, i.e. 32 (88.9%), had invasion of cervical stroma with cancer tissue larger than 5 mm (**Table 1**).

Expression of p16INK4a in materials of group I was present in 36 (100%) cases. In all samples, diffuse cytoplasmic and nuclear positivity (high level of expression) was determined, more than 25% of tumor cells were positive (**Figure 1**). A diffuse, high expression was found, which was semiquantitatively graded as score 3 in all samples. The level of expression in this group did not depend on the histological type and grade of the tumor. Expression of p16INK4a in the materials of group II was present in 23 (67.65%) cases. The expression ranged from focal, low expression which was semiquantitatively graded as 1 in 5 (14.7%) cases to high expression which was graded as 3 in 16 (47.06%) cases. Expression was not present in 11 (32.35%) cases (**Table 1, Figure 1**). Expression of p16INK4a in the materials of group III was present in 15 (38.46%) cases. Expression had a low grade in 13 (33.33%) cases, whereas medium grade was present only in 2 (5.13%) cases. Expression of p16INK4a was not observed in 24 (61.54%) cases (**Table 1, Figure 2**).

The analysis showed that high expression of p16INK4a was verified in materials diagnosed to have a severe grade dysplasia of squamous cervical epithelium or CIN 3. The absence or low expression was associated with a low or moderate grade of dysplasia, or CIN 1 and CIN 2 (**Table 2**).

There was a statistically significant difference in the presence and level of expression of pl6INK4a among the patients from group II with different grades of dysplasia in squamous epithelium. Expression of pl6INK4a was rarely present in materials of group II

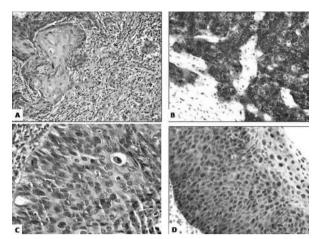

**Figure 1**. **A**. Squamous cell carcinoma, HE x 200; **B**. Squamous cell carcinoma, high level of expression of p16INK4a, anti-p16 x 200; **C**. Dysplasia in the squamous epithelium of the cervix of high grade (CIN 3), HE x 200; **D**. Dysplasia in the squamous epithelium of the cervix of high grade (CIN 3), high level of expression of p16INK4a anti-p16 x 200.

Slika 1. A. Carcinoma squamosum, HE x 200; B. Carcinoma squamosum cervicis - visok stepen ekspresije p16INK4a, anti p16 x 200; C. Displazija u skvamoznom epitelu cerviksa visokog stepena (CIN 3), HE x 200. D. Displazija u skvamoznom epitelu visokog stepena (CIN 3) - visok stepen ekspresije p16INK4a u displastičnom epitelu grlića materice, anti-p16 x 200.

with a low grade of dysplasia (CIN 1), and if it was present, it had a lower level in the patients who were diagnosed with moderate and severe grade of dysplasia (CIN 2 and CIN 3),  $\chi^2$  (3, N = 34) = 11.09, p <0.05 (**Table 2**).

There was a difference in the presence and level of expression of p16INK4a among three examined groups,  $\chi^2$  (6, N = 109) = 76.02, p <.001. The patients with neoplastic and preneoplastic changes had expre-

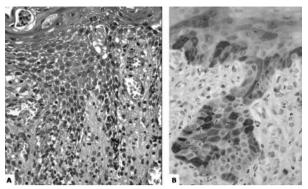

**Figure 2. A.** Nonspecific chronic cervicitis, HE x 200; **B.** Nonspecific chronic cervicitis, the image of expression of p16INK4a (score 2), anti p16 x 200. *Slika 2. A. Cervicitis chronica non specifica*, HE x 200;

B. Cervicitis chronica non specifica - prikaz ekspresije p16INK4a (skor 2), anti p16 x 200.

ssion of p16INK4a more frequently and more intensely than the patients with nonspecific inflammation. The difference in the presence and level of expression of p16INK4a was found between groups I and II,  $\chi^2$  (3, N = 70) = 25.65, p <.001. The patients with prene-oplastic lesions rarely had p16INK4a expression, and the level of expression was lower in the patients with invasive cervical squamous cell carcinoma (**Table 2**).

By examining the differences in the level of expression of p16<sup>INK4a</sup> between group I and group II, with the grade of dysplasia CIN 1, a statistically significant difference,  $\chi^2$  (2, N = 43) = 43.00, p < .001 was found. The patients with preneoplastic lesion and grade of dysplasia CIN 1 had a lower level of expression of p16INK4a than those patients with invasive squamous cell carcinoma of the cervix (**Table 2**).

There was a statistically significant difference in the level of expression of pl6INK4a,  $\chi^2$  (1, N = 63) = 14.00, p < .001 between group I and II, with grades of dysplasia CIN 2 and CIN 3. The patients with

**Table 2.** Level of expression of p16INK4a in samples in groups I, II and III *Tabela 2.* Stepen ekspresije p16INK4a u uzorcima grupe I, II i III

	_						
			Level of expres	sion of p16INK	4a/Stepen ekspr	esije p16INK4a	Total/III
			0	1	2	3	Total/Ukupno
Group I %		N	0	0	0	36	36
Grupa I %		.0%	.0%	.0%	100.0%	100.0%	
	CIN 1	N	4	3	0	0	7
		%	57.1%	42.9%	.0%	.0%	100.0%
Group II	CINIO	N	6	2	2	1	11
Grupa II	CIN 2	%	54.5%	18.2%	18.2%	9.1%	100.0%
	CIN 2	N	1	0	0	15	16
	CIN 3	%	6.3%	.0%	.0%	93.8%	100.0%
Total %		N	11	5	2	16	34
Ukupno~%		32.4%	14.7%	5.9%	47%	100.0%	
Group III		N	24	13	2	0	39
Grupa III	%	61.5%	33.3%	5.2%	.0%	100.0%	

preneoplastic lesion and grade of dysplasia CIN 2 and CIN 3 had a lower level of expression of p16IN-K4a than patients with invasive squamous cell carcinoma of the cervix (**Table 2**).

No significant difference in the presence and level of expression of p16INK4a,  $\chi^2$  (1, N=53) = 1.16, p < .142 was found between group I and II with the

grade of dysplasia CIN 3 (**Table 2**).

There was a statistically significant difference in the level of expression of p16INK4a,  $\chi^2$  (3, N=75) = 75.00, p <.001 between group I and III. The patients with invasive squamous cell carcinoma of the cervix had a higher level of expression of p16INK4a compared to the patients with nonspecific inflammation (**Table 2**).

A statistically significant difference in the presence and level of expression of p16INK4a,  $\chi^2$  (3, N=73) =24.16, p <.001 was found between groups II and III. The patients with nonspecific inflammation rarely had p16INK4aexpression, and the expression level was lower than in patients with preneoplastic lesions (**Table 2**).

No statistically significant difference,  $\chi^2$  (1, N=46) = 0.37, p = .54 in the level of expression of p16INK4a was found between group III and group II, who were diagnosed with a low grade of dyspla-

sia (CIN 1) (**Table 2**).

A statistically significant difference,  $\chi^2$  (3, N = 66) = 32.27, p < .001, was found in the level of expression of p16INK4a between group III and group II (CIN 2 and CIN 3). The patients with nonspecific inflammation had a lower level of expression of p16INK4a compared with patients with preneoplastic lesion and grade of dysplasia CIN 2 and CIN 3 (**Table 2**).

#### Discussion

Cervical cancer incidence has remained unchanged for years in many poor countries without organized screening programs, while in developed countries, including the United States, the number of cases and deaths is constantly decreasing, now being below 10 per 100 000 women. This decrease in mortality and morbidity rate of this cancer in the second half of the last century can be explained by the organized screening program in most developed countries [1, 16]. The incidence of this cancer in the Republic of Srpska is 19.1 according to the data of the Institute of Public Health [17]. The incidence of cervical cancer ranges from 4 to 14 per 100 000 women in developed countries, where the screening program is developed and funded by the state, while the incidence of this disease is up to 10 times higher in developing countries.

Nevertheless, there are difficulties due to the costs associated with screening programs, limited accuracy of cytology and complications associated with unnecessary treatments, which prompted the research and development of new, more effective preventive tests for the diagnosis of changes that precede cervical cancer. During the last two deca-

des there has been a considerable progress in understanding HPV infection and advances in molecular technology (diagnostics). New methods (techniques) have been developed and used in screening, alone or together with cytological techniques. Some of these tests are HPV deoxyribonucleic acid (DNA) screening tests that have been used successfully for triage and are more reliable than cytological techniques [18].

Morphological interpretation of lesions in the cervix is not completely reliable. The lack of morphological interpretations is obvious at borderline lesions (in cytology and histology), where the differences are significant. It is often impossible to predict the further evolution with morphological

interpretation [14, 15].

Klaes et al. have developed an analysis of interpreting bioptic samples in HE treated samples, foflowed by interpretation of samples treated with HE and p16INK4a. The following diagnoses were determined on cervical samples: normal findings (without dysplasia - non-dysplastic lesions/NDL/), cervical intraepithelial neoplasia (CIN 1, CIN 2, CIN 3) and cervical cancer. One of the pathologists who analyzed the material frequently used the NDL category (15%). Two pathologists rarely used the diagnosis of CIN 3 (<20%), and they used diagnosis of CIN 2 more frequently than other pathologists. The concordance in diagnosing invasive carcinoma was high (94%), while the concordance in interpreting CIN lesions ranged from 35% (CIN 2) to 72% (CIN3) on materials processed only with HE method [19]. The application of immunohistochemical techniques and p16INK4a decreased the difference in interpretation between pathologists. The concordance in all categories was above 90%. They concluded that the use of p16INK4a reduced the difference in interpreting lesions of the cervix between pathologists [19]. Similar results were reached by other authors [20–22].

New biomarker, p16INK4a, is an inhibitor of cyclin-dependent kinases, whose increased expression is present in cancer and precancerous lesions of the cervix. The increased presence of p16INK4a can be demonstrated in different ways: by immunocytochemical and immunohistochemical methods and the enzyme-linked immunosorbent assay (ELISA) [1, 5, 23]. The use of liquid cytology together with immunocytochemical examination of the presence of p16INK4a expression is very effective in detecting precancerous and cancerous lesions of the cervix [11, 24]. The sensitivity ranged from 0.59 to 0.96 and specificity between 0.41 and 0.96 in detecting dysplastic lesions [25, 26].

The expression of pl6INK4a in the materials of the group I was present in all 36 (100%) samples. In all samples, a high level of expression (more than 25% of tumor cells positive) was found. The expression was high, cytoplasmic and nuclear.

Sano et al. demonstrated the expression of p16INK4a in all carcinomas of the cervix, and it

was high in 97% of cases. Expression of p16INK4a in CIN lesions ranged from 53% in CIN 1 lesions

up to 100% in CIN 3 lesions [27].

In our study, expression of p16INK4a was present in 67.65% of patients with CIN lesions. It should also be noted that expression was not present in most cases of CIN 1 lesions (57.14%), and, in cases where it was verified, the expression had low level, i.e. expression in <5% of positive epithelial cells (42.86%). A similar expression of p16INK4a was found in CIN 2 lesions; it was absent in 60% of cases, low expression was found in 20% of cases, and a moderate level of expression (5 to 25% of the cells showed expression) was seen in 20% of cases. Expression of p16IN-K4a in CIN 3 lesions was verified in 94.12% of cases. Expression was not observed in one case only. Our results differ from the results reached by Sano et al., who have verified the expression of p16INK4a in a high percentage of CIN 1 (54% of samples) and CIN 2 (94% of samples) [28]. Our results are consistent with the results of Izadi-Mood et al. [1].

Statistical testing found that there was a statistically significant difference in the expression of p16IN-K4a in relation to the grade of dysplasia. There was a significant difference in expression of p16INK4a in the patients who were diagnosed with cancer in relation to all dysplastic lesions (considered together). The difference in expression was not present only when groups with cancer and severe grade dysplasias were compared. In our study, a statistically significant difference was found in expression and the level of expression of p16INK4a between the patients with the diagnosis of inflammation (cervicitis) and the patients who were diagnosed with invasive cancer or dysplasia. In addition, a statistically significant difference was not found in expression of p16INK4a among the patients with established inflammation and those who had a low grade of dysplasia or CIN 1. The results are similar to those found in the work of Agoff et al. They proved that the level of expression of p16INK4a and Ki-67 highly correlated with the grade of dysplasia in the cervical epithelium and HR-HPV infection [28].

Thus, for lesions which were in cytological materials interpreted as atypical squamous cells of undetermined significance (ASC-US), those lesions interpreted as atypical squamous cells when it is not posible to exclude high-grade squamous intraepithelial lesion (ASC-H) and squamous intraepithelial lesions of low grade (L-SIL) should also be processed with immunocytochemical techniques, and the level of expression of p16INK4a should be assessed. Lesions morphologically interpreted as a low (CIN

1) and moderate (CIN 2) grade of dysplasia should be processed by immunohistochemical techniques in histological materials as well, and the level of expression of p16INK4a should be assessed before planning any treatment of the patient [10].

Our study can contribute to a more reliable differentiation of "borderline cases" of lesions in the cervical epithelium, both on cytological and histological materials. The application of immunocytochemical and/or immunohistochemical analysis with an antibody to p16INK4a can help to differentiate lesions which are citologically interpreted as atypical squamous cells of undetermined significance or atypical squamous cells and histologically interpreted as preneoplastic lesions (CIN 1, CIN 2). In addition, false diagnosis of reactive changes and their classification as preneoplastic lesions in histological materials can be prevented. Unnecessary treatment (usually surgical) can also be prevented. And vice versa, it will help to prevent classification of dysplastic lesions as non dysplastic lesions, and therefore enable timely and appropriate treatment [10].

Our study, as well as many others, has proved that the determination of expression of p16INK4a is a sensitive and specific method for identification of dysplastic and tumor cells in histological samples.

#### **Conclusion**

Expression of p16INK4a in inflammatory lesions of the cervix is rarely present; it is focal and has a low intensity.

Expression of p16INK4a in preneoplastic lesions of the cervix is often present. The presence and level of expression of p16INK4a depend on the grade of dysplasia. Expression of p16INK4a in severe grade of dysplasia is present, diffuse and has a high intensity, while in low grade dysplasia it is rarely present, focal and has a low intensity.

Expression of p16INK4a in neoplastic lesions of the cervix is present, diffuse and has a high intensity.

Expression of p16INK4a in neoplastic cervical lesions does not depend on the histological type and grade of the tumor.

Inflammatory changes may be differentiated from preneoplastic changes of severe grade and neoplastic changes in the cervix by analyzing the presence of p16INK4a.

The use of p16INK4a in interpreting borderline lesions on the cervix allows adequate therapeutic treatment of patients.

#### References

- 1. Izadi-Mood N, Asadi K, Shojaei H, Sarmadi S, Ahmadi SA, Sani S, et al. Potential diagnostic value of P16 expression in premalignant and malignant cervicallesions. J Res Med Sci 2012;17(5):428-33.
- 2. Solomon D, Davey D, Kurman R, Moriarty A, O'Connor D, Prey M, Raab S, Sherman M, Wilbur D, Wright T, Young N.
- The 2001 Bethesda system terminology for reporting results of cervical cytology. JAMA 2002;287(16):2114-9.
- 3. Solomon D, Nayar R. The Bethesda system for reporting cervical cytology. 2nd ed. New York: Springer; 2004.
- 4. Robova H, Rob L, Pluta M, Kacirek J, Slavik V, Skapa P, et al. Progression and regression low grade intraepitelial squa-

- mous lesions in context of positivity of high risk human papillomavirus. Ceska Gynekol. 2007;72(5):347-50.
- 5. DeCherney AH, Nathan L, Goodwin M, Laufer N. Current diagnosis & treatment obstetrics & gynecology. 10th ed. California: McGraw-Hill's Access Medicine; 2007.
- 6. Klaes R, Friedrich t, Spitkovsky D, Ridder R, Rudy W, Petry U. Overexpression of p16INK4a as a specific marker for dysplastic and neoplastic epithelial cells of the cervix uteri. Int J Cancer. 2001;92(2):276-84.
- 7. Nikolaou M, Koumoundourou D, Ravazoula P, Papadopoulou M, Michail G, Decavalas G. An immunohistochemical analysis of sex-steroid receptors, tumor suppressor gene p53 and Ki-67 in the normal and neoplastic uterine cervix squamous epithelium. Med Pregl. 2014;67(7-8):202-7.
- 8. Rodriguez AC, Burk R, Herrero R, Hildesheim A, Bratti C, Sherman ME, et al. The natural history of human papillomavirus infection and cervical intraepithelial neoplasia among young women in the Guanacaste cohort shortly after initiation of sexual life. Sex Transm Dis. 2007;34(7):494-502.
- 9. Marrazzo JM. Mucopurulent cervicitis: no longer ignored, but still misunderstood. Infect Dis Clin North Am. 2005;19(2):333-49.
- 10. Gajanin Ž. Ekspresija p16INK4a u inflamacijskim, preneoplastičnim i neoplastičnim promjenama cerviksa uterusa klinički značaj [magistarski rad]. Banja Luka: Univerzitet u Banjoj Luci, 2013.
- 11. Tsoumpou I, Arbyn M, Kyrgiou M, et al. p16INK4a immunostaining in cytological and histological specimens from the uterine cervix: a systematic review and meta-analysis. Cancer Treat Rev. 2009;35(3):210-20.
- 12. Chen SF, Yang SF, Chu TY, et al. Which test is a better strategy to determine the outcome of atypical glandular cell–categorized Pap smears? immunocytochemical p16INK4a expression or human papillomavirus test: a retrospective cohort study. Gynecol Oncol. 2005;99:578-84.
- 13. Qingzhu Wei, Bo Fu, Jianghuan Liu, Jiabao Xu, Tong Zhao. Combined detection of p16INK4a and IMP3 increase the concordance rate between cervical cytologic and histologic diagnosis. Int J Clin Exp Pathol. 2013;6(8):1549-57.
- 14. Lu D, Yang X, Jiang NY, Woda BA, Liu Q, Dresser K, et al. IMP3, a new biomarker to predict progression of cervical intraepithelial neoplasia into invasive cancer. Am J Surg Pathol 2011;35(11):1638-45.
- 15. Izadi-Mood N, Sarmadi S, Sanii S. Quality control in cervicovaginal cytology by cytohistological correlation. Cytopathology. 2013;24(1):33-8.
- 16. Tavassoli FA, Devilee P. Pathology and genetics of tumors of the breast and female genital organs. Lyon: IARCPress; 2003.

Rad je primljen Recenziran Prihvaćen za štampu BIBLID.0025-8105:(2015):LXVIII:3-4:85-92.

- 17. Stanić S, Bojanić J, Stojisavljević D, Danojević D, Gavrić Ž, Kvaternik M, i sar. Publikacija o zdravstvenom stanju stanovništva za 2009. godinu. Banja Luka: Institut za zaštitu zdravlja Republike Srpske, 2010.
- 18. Sahasrabuddhe VV, Luhn P, Wentzensen N. Human papillomavirus and cervical cancer: biomarkers for improved prevention efforts. Future Microbiol. 2011;6(9):1083-98.
- 19. Klaes R, Benner A, Friedrich T, Ridder R, Herrington S, Jenkins D, et al. p16INK4a immunohistochemistry improves interobserver agreement in the diagnosis of cervical intraepithelial neoplasia. Am J Surg Pathol. 2002;26(11):1389-99.
- 20. Grenko RT, Abendroth CS, Frauenhoffer EE. Variande in the interpretation of cervical biopsy specimens obtaines for atypical squamous cells of undeterminated significance. Am J Clin Pathol. 2000;114(5):735-40.
- 21. de Vet HC, Knipschild PG, Schouten HJ, Koudstaal J, Kwee WS, Willebrand D, et al. Sources of interobserver variation in histopathological grading of cervical dysplasia. J Clin Epidemiol. 1992;45(7):785-90.
- 22. Balasubramanian A, Hughes J, Mao C, et al. Evaluation of an ELISA for p16INK4a as a screening test for cervical cancer. Cancer Epidemiol Biomarkers Prev. 2009;18(11):3008-17.
- 23. Guo M, Warriage I, Mutyala B, Patel S, Lin E, Gong Y, et al. Evaluation of p16 immunostaining to predict high-grade cervical intraepithelial neoplasia in women with Pap results of atypical squamous cells of undetermined significance. Diagn Cytopathol. 2011;39(7):482-8.
- 24. Cuschieri K, Wentzensen N. Human papillomavirus mRNA and p16 detection as biomarkers for the improved diagnosis of cervical neoplasia. Cancer Epidemiol Biomarkers Prev. 2008;17(10):2536-45.
- 25. Petry KU, Schmidt D, Scherbring S, et al. Triaging Pap cytology negative, HPV positive cervical cancer screening results with p16/Ki-67 Dual-stained cytology. Gynecol Oncol. 2011;121(3):505-9.
- 26. Schmidt D, Bergeron C, Denton KJ, Ridder R. p16/ki-67 dual-Stain cytology in the triage of ASCUS and LSIL papanicolaou cytology: Results from the european equivocal or mildly abnormal papanicolaou cytology study. Cancer Cytopathol. 2011;119(3):158-66.
- 27. Sano T, Oyama T, Kashiwabara K, Fukuda T, Nakajima T. Immunohistochemical overexpresion of p16 protein associated with intact retinoblastoma protein expresion in cervical cancer and cervical intraepithelial neoplasia. Pathol Int. 1998;48(8):580-5.
- 28. Agoff SN, Lin P, Morihara J, Mao C, Kiviat NB, Koutsky LA. p16INK4a expresion correlates with degree of cervical neoplasia: a comparasion with Ki-67 expresion and detection of high HPV types. Mod Pathol. 2003;16(7):665-73.

University of Novi Sad
Faculty of Sport and Physicial Education<sup>1</sup>
Faculty of Medicine
Department of Anatomy<sup>2</sup>

Original study

Originalni naučni rad

UDK 616.12-008.33-055.2(497.113 Novi Sad)

DOI: 10.2298/MPNS1504093S

### ANALYSIS OF DIFFERENCES IN BLOOD PRESSURE OF WOMEN BELONGING TO DIFFERENT AGE GROUPS

ANALIZA RAZLIKA U KRVNOM PRITISKU KOD ŽENA IZ RAZLIČITIH STAROSNIH GRUPA

#### Stanislav ŠKRKAR<sup>1</sup>, Milena MIKALAČKI<sup>1</sup>, Nebojša ČOKORILO<sup>1</sup> and Mirela ERIĆ<sup>2</sup>

#### Summary

Introduction. One of the risk factors for the occurrence of arteriosclerosis and coronary heart diseases is physical inactivity. Together with hypokinesia, excessive feeding, age and other factors, make a multifactorial cause of cardiovascular disease. Positive effects of physical activities have been proved in the primary, secondary and tertiary prevention of coronary heart diseases. Material and Methods. This study included 119 women from 20 to 76 years of age. All subjects were nonsmokers who did not have a cardiovascular disease, and were divided into five different age groups. Systolic and diastolic blood pressure was measured by the digital blood pressure measuring device with cuff OMRON M4-1. The evaluation of blood pressure was performed at the Faculty of Sport and Physical Education in Novi Sad. The data processing was done by the statistical package SPSS 20.0. Results. According to the obtained data it can be concluded that there are statistically significant differences in both individual and general system of the observed variables in different age groups. In addition, there are statistically significant differences between pairs of groups, which were observed when comparing with the oldest age group. Conclusion. The programmes of prevention and control of cardiovascular diseases should decrease the influence of risk factors and improve diagnostics and therapy of cardiovascular diseases.

**Key words:** Women's Health; Age Factors; Blood Pressure; Hypertension; Cardiovascular Disases; Risk Factors

#### Introduction

One of the risk factors for the occurrence of arteriosclerosis and coronary heart diseases is physical inactivity, as well as hypokinesia, overeating, age and other factors. Positive effects of physical activities have been proved in the primary, secondary and tertiary prevention of coronary heart diseases. It has also been accepted that physical activity is a significant factor in preservation of normal physical and mental health. Meyer et al. have shown that those who are in good shape have a twice lower risk of getting a cardiovascular disease even in the presence of main risk factors, such as hypertension, diabetes, smoking, etc. In addition, there has been

#### Sažetak

Uvod. Jedan od faktora rizika za nastanak ateroskleroze i srčanih oboljenja je fizička neaktivnost. Zajedno sa hipokinezijom, prekomernom ishranom, starosti i drugim faktorima, čine multifaktorijalni uzrok kardiovaskularnih bolesti. Pozitivni efekti fizičke aktivnosti su dokazani u primarnoj, sekundarnoj i tercijarnoj prevenciji srčanih oboljenja. Materijal i metode. Ova studija je obuhvatila 119 žena starosti od 20 do 76 godina. Sve ispitanice su bile nepušači i nisu imale kardiovaskularna oboljenja. Podeljene su u pet različitih starosnih grupa Sistolni i dijastolni krvni pritisak je meren digitalnom uređajem sa manžetnom OMRON M4-1. Merenje krvnog pritiska je izvedeno na Fakultetu sporta i fizičkog vaspitanja u Novom Sadu. Obrada podataka urađena je statističkim paketom SPSS 20.0. Rezultati. Prema dobijenim podacima može se primetiti da postoje statistički značajne razlike u individualnom i grupnom sistemu posmatranih varijabli kod različitih starosnih grupa. Takođe postoje statistički značajne razlike između parova grupa, gde smo zabeležili primetne razlike prilikom poređenja sa najstarijom starosnom grupom. Zaključak. Programi prevencije i kontrole kardiovaskularnih bolesti treba da smanje uticaj faktora rizika i unaprede dijagnostiku i terapiju kardiovasku-

**Ključne reči:** Zdravlje žene; Starosna dob; Krvni pritisak; Hipertenzija; Kardiovaskularna oboljenja; Faktori rizika

a significant decrease of people's physical activity in the modern civilization [1]. The trend of sedentary life-style has resulted from the occurrence and improvement of technological developments. The necessity to use physical force while performing various tasks tends to disappear very quickly and human work is being replaced by machines and new technological achievements, so people's energy loss during a working day has been reduced to its minimum. Such inactive lifestyle has added to the development of a range of associated diseases which mostly include chronic diseases of locomotor system and deterioration of the general body resistance, especially the cardio-respiratory system. One of the leading diseases of such inactive lifestyle is in-

<b>Table 1.</b> Multivariate and univariate analyses of variance for the differences in blood pressure.
<b>Tabela 1.</b> Multivarijantne i univarijantne analize varijanse za razlike u krvnom pritisku

	F=3.8	R1	P=0.	000		
	60+	23	78.04	9.01		
	50-59	28	73.21	10.38		
DBP	40-49	29	70.17	7.13	3.22	0.015
	30-39	23	71.08	9.64		
	20-29	16	69.37	7.50		
	60+	23	125.86	19.86		
	50-59	28	110.17	15.24		
SBP	40-49	29	112.41	13.60	5,96	0.000
	30-39	23	107.17	11.16		
	20-29	16	107.18	8.93		
Variable/ <i>Varijabila</i>	Groups/Grupe	N	AM	SD	f	p

Legend: SBP – Systolic blood pressure, DBP – Diastolic blood pressure, AM – arithmetic mean, SD- standard deviation, f – the value of f-test of the univariate analysis of the variance, p – the level of significance of the univariate analysis, F- the value of f-test of multivariate analysis of variance P- the level of significance of the multivariate analysis.

creased blood pressure. High blood pressure or hypertension increases the pressure on circulatory and excretion organs, simultaneously increasing the risk of heart attack, stroke and kidney diseases [2]. In some instances, high blood pressure causes a headache, ear tingling, dizziness, feeling of tension in chests and short breath, nausea, sight obstructions. However, the largest numbers of people with hypertension have no symptoms at all and do not know that they have high blood pressure since they

**Table 2.** T-test for independent samples of systolic and diastolic blood pressure between the pairs of all age groups. *Tabela 2. T-test za nezavisne uzorke sistolnog i dijastolnog krvnog pritiska između parova svih starosnih grupa* 

Variable/ <i>Varijabila</i>	Pairs/ <i>Parovi</i>	t	р
	20-29 - 30-39	0,00	0,997
	20-29 - 40-49	-1,37	0,175
	20-29 - 50-59	-0,31	0,478
	20-29 - 60+	-3,40	0,002
C . 1: DD/C: . 1 : 1	30-39 - 40-49	-1,49	0,142
Systolic B.P./Sistolni krvni pritisak	30-39 - 50-59	0,78	0,435
	30-39 - 60+	-3,76	0,001
	40-49 - 50-59	0,38	0,561
	40-49 - 60+	-2,64	0,012
	50-59 – 60+	-2,98	0,005
	20-29 - 30-39	-0,59	0,556
	20-29 - 40-49	0,35	0,726
	20-29 - 50-59	-1,29	0,002
	20-29 - 60+	-3,05	0,004
Diastalia P. D. Diigatalai lamusi puitia ale	30-39 - 40-49	0,39	0,696
Diastolic B.P/Dijastolni krvni pritisak	30-39 - 50-59	-0,75	0,456
	30-39 - 60+	-2,44	0,019
	40-49 - 50-59	-1,28	0,205
	40-49 - 60+	-3,28	0,002
	50-59 - 60+	-1,68	0,099

Legend: t – value of t-test, p – the level of significance of t-test Legenda: t – vrednost t-testa, p – nivo signifikantnosti t-testa

**Table 3.** Categorization of patients according to the values of their blood pressure (based on European Society for Hypertension and European Association of Cardiologists, 2007)

**Tabela 3.** Kategorizacija pacijenata prema vrednostima njihovog krvnog pritiska (na osnovu Evropskog društva za hipertenziju i Evropske asocijacije kardiologa, 2007)

Category/Kategorija	Systolic (mmHg)/Sistolni (mmHg)	Diastolic (mmHg)/Dijastolni (mmHg)
Optimal/Optimalne	< 120	< 80
Normal/Normalne	120 - 129	80 - 84
Increased/Povišene	130 - 139	85 - 89
Level 1 hypertension/Hipertenzija 1. nivoa	140 - 159	90 - 99
Level 2 hypertension/Hipertenzija 2. nivoa	160 - 179	100 - 109
Level 3 hypertension/Hipertenzija 3. nivoa	≥ 180	≥ 110

do not have regular medical check-ups. Besides, the majority of people do not know that hypertension can be successfully controlled by having a healthy lifestyle [3]

Cardiovascular diseases are the leading cause of premature deaths in Serbia. During 2008, heart and blood vessel diseases accounted for over half of all causes of death (55.8%); 57,343 people died, while this group of diseases occurred more often in women (54.9%) than in men (45.1%). In the period from 2002 to 2008, death rates for this disease increased by 5.5% in women and 0.2% in men. Risk factors for the occurrence of this disease are present in a high percentage in all citizens of Serbia. In addition, blood pressure is increased in 46.5% of adults. It is important to mention the fact that 67.7% of citizens of Serbia are inactive, which is very disturbing. There are over 4,500 cardiac interventions, while the number of interventions on blood vessels is significantly higher [4]. The aim of this study is to determine whether there are differences between different categories of females in blood pressure and to emphasize the importance of aging and its negative impact on cardiovascular system.

#### **Material and Methods**

The study sample consisted of 119 women from Novi Sad, aged 20-76. Regarding their education, 93 had high school certificate, 21 graduated from a faculty and 5 completed postgraduate studies (master or doctor of science and the majority of them were employed. Of 119 women, 75 had one or more births and 43 women were in menopause. The patients included in the study sample did not have a cardiovascular disease, and were not active smokers. The data obtained were used for the scientific research project called "The Anthropological Status and Physical Activity of the Citizens of Vojvodina" which was carried out by the Faculty of Sport and Physical Education in Novi Sad and financed by the Regional Secretariat for Science and Technological Development.

Systolic and diastolic blood pressure was measured with the digital blood pressure measuring device with cuff OMRON M4-1 (Omron Healthcare Europe BV, the Netherlands). The cuff was placed

firmly on the upper arm 2-3 cm above the elbow. During the measurement, the subjects were sitting for 15 minutes. Blood pressure was taken three times. The values of blood pressure varied at each measurement, being highest at the first measurement, and lowest at the third one. Since the measured values did not differ for more than 4.5 mmHg for diastolic pressure, the mean value was the average of all three measurements, not the average of the second and third measurement, as recommended by the World Health Organization (WHO, 2005) in order to increase the level of freedom for the mean values. The results are given in mmHg.

The evaluation of blood pressure was performed at the Faculty of Sport and Physical Education in Novi Sad. During the process of testing, all rules were followed. Transversal measurement was also performed.

The univariate and multivariate analyses of variance were applied in order to show the differences on the quantitative level. For all statistical analyses, the level of statistical significance was 0.05. The data processing was done by the statistical package "SPSS 20.0".

#### Results

The obtained data show that in the sample of women belonging to various age groups there were statistically significant differences in both individual and general system of the observed variables (**Table 1**).

Besides, there are statistically significant differences between pairs of groups, which can be observed when comparing with the oldest age group (**Table 2**).

If the values of arithmetic means of systolic and diastolic blood pressure from the first four age groups are taken into account and compared with the values from the Table 3 [5], it can be noticed that they belong to the category of optimal blood pressure, while the fifth group (aged 60+) has normal blood pressure. It is also important to say that differences between the pairs of groups only occurred when comparing younger groups with the oldest groups, 50-59 and 60+. The differences in the obtained values can be explained by a number of rea-

sons, such as inactivity, the type of regular diet, social status and many more.

#### Discussion

Hypertension is a disease with increased risk in older and obese population [6, 7]. The fact that physical activities can normalize blood pressure was confirmed in the research [8] where the decreased values in the final measurement after the experimental treatment were the confirmation that the exercising by using Nordic poles influenced the stability of heart rate during inactivity, as well as systolic and diastolic blood pressure.

According to Czech authors [9] there is a relationship between obesity, age and blood pressure. Their study included the sample of middle-aged men and women. They concluded that obesity was a reliable parameter of influence on blood pressure, but, the age could be a good predictor of high blood

pressure as well.

In the introduction to this article we can notice that large numbers of countries in the world, including Serbia, have a high rate of cardiovascular diseases, one of the most frequent being hypertension. In the developed countries, the programs of prevention and control over cardiovascular diseases are mainly aimed at decreasing the influence of risk factors, as well as the improvement of diagnostics and therapy of cardiovascular diseases. It has been established that 46.5% of adults have increased blood pressure [4]. Prevention of cardiovascular diseases includes education of people aimed at increasing the level of awareness and knowledge about risk factors and diseases related to heart and blood vessels, systematic medical check-ups for the people aged above 40, early detection of cardiovascular diseases and risk factors, implementation of contemporary diagnostic methods, therapy and control over cardiovascular diseases, etc. The programs of prevention and control of cardiovascular diseases ought to decrease the influence of risk factors and improve diagnostics and therapy of cardiovascular diseases [10]. One of the ways is taking up various physical exercises, especially those which contain natural movements and are therefore adequate for all age groups, especially the elderly [11].

The Ministry of Health of the Republic of Serbia has adopted the "National Program of Prevention and Control of Cardiovascular Diseases in the Republic of Serbia until 2020", with the purpose to decrease the number of premature deaths and reduce the diseases related to heart and blood vessels by taking integrated actions in order to improve the quality of life and prolong the life expectancy in the population in Serbia [12]. The program included a number of objectives and principles, among which the most important are the early recognition of cardio-vascular diseases, better diagnostics, reduced mortality and disability, improved quality of life of patients. One of the frames of the program is the prevention of risk factors primarily addressing the objective of this research which is to point out the significance of the consequences of aging on the cardiovascular system [13].

#### Conclusion

The results of our study confirmed presence of differences in blood pressure between the women of different age groups.

In addition to the efforts to prolong the life expectancy within the Program of Prevention and Control of Cardiovascular Diseases, it is important to follow the recommendations of the World Health Organization regarding the prevention of increased blood pressure.

#### References

- 1. Meyer KA, Kushi LH, Jacobs DRJ, Slavin J, Sellers TA, Folson AR. Carbohydrates, dietary fiber, and incident type 2 diabetes in older women. Am J Clin Hutr. 2000;71:921-30.
- 2. Petrović D, Obrenović R, Poskurica M, Stojimirović BB. Uticaj arterijskog krvnog pritiska na razvoj hronične slabosti bubrega. Medicus. 2002;3(1):13-6.
- 3. Oman F, Oman K. A case-control study of psychosocial and aerobic exercise factors in women with symptom of depresion. J Psychol. 2003;137(4):338-42.
- 4. Radojčić, S. Smrtnost od kardiovaskularnih oboljenja u Srbiji. Zdravstvena zaštita. 2010;9(4):51-6.
- 5. European Society of Hypertension and the European Society of Cardiology. Recommendations for the diagnosis and treatment of hypertension. J Hypertens. 2007;25:1105-87.
- 6. Cornoni-Huntley J, LaCroix AZ, Havlik RJ. Race and sex differentials in the impact of hypertension in the United States. The National Health and Nutrition Examination Survey I Epidemiologic Follow-up Study. Arch Intern Med. 1989;149: 780-8.

- 7. Redon J, Cifkova R, Laurent S, et al. Mechanisms of hypertension in the cardiometabolic syndrome. J Hypertens. 2009;27:441-51.
- 8. Mikalački M, Čokorilo N, Katić R. Uticaj nordijskog hodanja na funkcionalne sposobnosti i krvni pritisak kod starijih žena. Coll Anthropol. 2011;35(3):889-94.
- 9. Boledovicova M, Hendl J, Liškova L, Slamkova A, Matoulek M, Stranska Z, et al. Blood pressure relation to body composition and age: analysis of a nurse-led investigation and consultation program. Med Sci Monit. 2013;9:612-7.
- 10. Despotović N. Blood pressure circadian rhythm and obesity: Blood pressure variations and obesity. Med Pregl. 2002; 55(9-10):419-21.
- 11. Mikalački M, Čokorilo N. Nordic walking: an activity for the new age. III International Symposium of New Technologies in Sports. Sarajevo: Faculty of Sport and Physical Education; 2008. p. 144-51.
- 12. Ministarstvo zdravlja Republike Srbije. Nacionalni vodič dobre kliničke prakse za dijagnostikovanje i lečenje arterij-

ske hipertenzije. Beograd: Agencija za akreditaciju zdravstvenih ustanova Srbije, 2012.

13. World Health Organization. Obesity: Preventing and Managing the Global Epidemic. Report of a WHO Consultation (WHO Technical Report Series 894). Geneva: WHO, 2000.

Rad je primljen 31. VIII 2014. Recenziran 12. I 2015. Prihvaćen za štampu 12. III 2015. BIBLID.0025-8105:(2015):LXVIII:3-4:93-97. Institute for Cardiovascular Diseases of Vojvodina, Sremska Kamenica

Original study
Originalni naučni rad
UDK 616.1-084-057.874
DOI: 10.2298/MPNS1504098J

### THE LEVEL OF GRAMMAR SCHOOL STUDENTS' KNOWLEDGE ON CARDIOVASCULAR DISEASE RISK FACTORS

NIVO ZNANJA UČENIKA GIMNAZIJE O FAKTORIMA RIZIKA ZA KARDIOVASKULARNE BOLESTI

### Milana JARAKOVIĆ, Bojan MIHAJLOVIĆ, Snežana ČEMERLIĆ, Filip AÐIĆ, Miroslava SLADOJEVIĆ and Bogoljub MIHAJLOVIĆ

#### **Summary**

Introduction. Cardiovascular diseases are one of the leading causes of mortality and morbidity worldwide. The atherosclerotic process in the aorta starts in childhood, while atheroclerotic changes of coronary heart vessels start in adolescence. The aim of the study was to evaluate the knowledge of the students attending all four grades of grammar school about the risk factors for cardiovascular disease, with special attention to the risk factors that can be influenced by modification of life-style. Material and Methods. Data from the entrance and exit tests were collected from 197 students attending a grammar school in Novi Sad. Chi-square test and Student T-test or Mann-Whitney U test were used to examine the statistical difference between categorized variables and the continuous variables, respectively. Results. The difference between the number of correct answers for all the students on the entrance test and exit test was statistically significant (p<0.0005) and the overall knowledge level after lectures was increased by 29.4%. The lowest level of knowledge on the entrance tests was noted among the students of the third grade of grammar school and after the lectures, the student's knowledge level was increased by 82.3% (p<0.0005). Conclusion. Children and adolescents from Vojvodina and Serbia should be well informed about the cardiovascular disease risk factors and their prevention with special attention paid to the risk factors that can be influenced by changing lifestyle habits.

**Key words:** Cardiovascular Diseases; Risk Factors; Adolescent; Students; Life Style; Risk Reduction Behavior; Health Knowledge, Attitudes, Practice

#### Introduction

Cardiovascular diseases (CVD) are one of the leading causes of mortality and morbidity worldwide. In 2001, approximately one third of all mortality causes in the world were attributable to CVDs and they are predicted to become the leading cause of death in developed countries. In the United States of America (USA), CVD accounts for 35.2% of mortality in comparison with 48% in Europe [1]. According to the data of the Institute for Public Health of Vojvodina from 2011, the number of patients in Vojvo-

#### Sažetak

Uvod. Kardiovaskularne bolesti predstavljaju jedan od vodećih uzroka mortaliteta i morbiditeta širom sveta. Aterosklerotski proces na aorti počinje u detinjstvu, dok aterosklerotske promene koronarnih krvnih sudova počinju u adolescenciji. Cili studije je bila evaluacija znanja učenika od prvog do četvrtog razreda gimnazije o faktorima rizika za kardiovaskularne bolesti, sa posebnim osvrtom na faktore na koje se može uticati promenom stila života. Materijal i metode. Prikupljeni su podaci sa ulaznih i izlaznih testova za 197 učenika od prvog do četvrtog razreda jedne novosadske gimnazije. Za ispitivanje razlika između kategorisanih varijabli korišćen je χ2 test, a između kontinuiranih Studentov T test ili Mann-Whitney U test. Rezultati. Prema broju tačnih odgovora svih učenika na izlaznom u odnosu na ulazni test dokazana je statistički značajna razlika (p<0,0005) i ukupni nivo znanja nakon edukacije podignut je za 29,4%. Među učenicima trećeg razreda gimnazije zapažen je najniži nivo znanja na ulaznim tstovima, a nakon učinjenih predavanja, postignuto je najveće ukupno poboljšanje nivoa znanja od 82,3% (p<0,0005). Zaključak. Deca i omladina koja žive u Vojvodini treba da budu dobro informisana o faktorima rizika za nastanak kardiovaskularnih bolesti i njihovoj prevenciji, pre svih o faktorima rizika na koje se može uticati promenom stila

**Ključne reči:** Kardiovaskularna oboljenja; Faktori rizika; Adolescent; Studenti; Životni stil; Smanjenje rizičnog ponašanja; Znanje o zdravlju stavovi, praksa

dina with a registered diagnosis of CVD in Departments of General Medicine, Occupational Health and Inpatient Institutions was greater than 500 000 [2].

Although the average age of patients suffering from CVD has been increasing in recent years, even a greater number of young people get ill from CVD [3–7].

Coronary heart disease (CHD) develops slowly, insensibly and without any symptoms over the years, so that it is often diagnosed at an advanced stage.

The development of a CHD depends on the presence of risk factors that can be divided into two

#### Abbreviations

CVD - Cardiovascular disease CHD - Coronary heart disease USA - United States of America

groups. The first group consists of the risk factors that cannot be influenced and they include age, gender and inheritance. Particularly significant is the other group, which includes the risk factors that can be influenced by changing habits and lifestyle. These factors are: hypertension, diabetes, obesity, high serum lipoprotein level, alcohol, smoking, physical inactivity and stress. Risk factors for CVD can be individual, but they are mostly combined. The probability of developing a CVD tends to be greater with a higher number of associated risk factors.

Epidemiological studies conducted so far have shown that there is a high level of correlation between morbidity and mortality of CVD in adulthood and early atherosclerotic changes and the presence of risk factors among children and youth.

McGill and McMahan have proved in their studies that atherosclerosis is a "pediatric problem". The atherosclerotic process starts in the aorta in child-hood, while atheroclerotic changes of coronary heart vessels start in adolescence. It has also been proved that these changes appear earlier in the populations where the morbidity rate of CHD is higher. The changes on coronary heart vessels are reversible until the twenties [8–10].

Wissler has shown in his multicenter study, published in 1991, that risk factors contribute to the faster progression of the CHD, especially if they are cumulated. The cumulated effect of risk factors increases the risk of CHD as early as fifteen years of age. It has also been confirmed that most of the factors that are present in childhood have tendency to persist during adulthood, that being called a persistent phenomenon [11].

According to the data of the Institute for Public Health of Vojvodina from 2011, every eighth child in Vojvodina is overweight and every twentieth child is obese. It has been observed that 24.7% of those aged 15–19 do not have regular breakfast. In their free time, only 28.7% of the respondents have some daily sports activities. Most of them go to sleep late and thus, they have insufficient number of sleep hours during the night. In addition, 20% of those aged 15–19 smoke periodically or every day and only one out of five wants to quit that habit [2, 12–15].

These results point to the fact that it is necessary to stop the development of bad habits among children and adolescents and start the primary prevention of risk factors for CVD before the age of fifteen.

The aim of the study was to evaluate the knowledge of the students from 1st to 4th grade of grammar school about the risk factors for CVD, with special attention paid to the risk factors that can be influenced by changing life-style.

#### **Material and Methods**

During 2013, a pilot study was conducted in a grammar school in Novi Sad. More than 200 students from the 1st to the 4th grade were included in the study. All the students completed entrance tests consisting of 20 questions, and the results were used to determine the level of knowledge pertaining to the risk factors for the development of CVD. After the entrance tests, lectures were given by medical doctors, with special attention paid to the risk factors for the development of CVD which can be influenced by changing the lifestyle. After the lectures, the same students completed the exit test containing the same set of questions as the entrance tests. By analyzing the results of the exit tests, it was concluded that the knowledge of the students from the 1st to 4th grade of grammar school was at the lowest level regarding the risk factors for CVD that can be influenced, primarily obesity, high serum lipoprotein levels, alcohol, smoking and physical inactivity.

Based on the results of the conducted pilot study, the same study was conducted in the same grammar school in Novi Sad in 2014, this time including 197 students from the 1st to the 4th grade.

The data were analyzed statistically by the following standard descriptive methods: mean value, standard deviation, absolute and relative incidence. Chi-square test and Student T-test or Mann-Whitney U test were used to examine the statistical difference between categorized variables, and the continuous variables, respectively.

For all the tests, the level of statistical significance was analyzed and a p-value lower than 0.05 was considered statistically significant. All the data were collected in the specially created database and statistical analyses were performed using SPSS software. The results are shown in tables with a text comment.

#### Results

The difference between the number of correct answers for all the students on the entrance test and exit test was statistically significant (p<0.0005). The average students' knowledge level was 37.1% before the lectures and 48% after them. The overall knowledge level was increased by 29.4% (Table 1). The students attending the 1st grade of grammar school showed the highest level of knowledge before the educational lectures were given (48.2%), as well as the highest level of knowledge after the lectures (52.6%), thus their knowledge level was increased by 9.1% (p=0.024). Among the students of the 2nd grade, the level of knowledge was 35.4% and the percent of its increase after the lectures was only 8.5%, thus being the lowest one.

When comparing number of the correct answers between the grades, there was a statistically significant difference (p<0.0005) between the number of correct answers on the exit test compared with the number of correct answers on the entrance test

	Entrance test (%) <i>Ulazni test (%)</i>	Exit test (%)  Izlazni test (%)	P-value P-vrednost	Improvement (%) Poboljšanje (%)
Total/Ukupno	37.1	48.0	< 0.0005	29.4%
1st grade/1. razred	48.2	52.6	0.024	9.1%
2nd grade/2. razred	35.4	38.4	0.236	8.5%
3rd grade/3. razred	28.3	51.6	< 0.0005	82.3%
4th grade/4. razred	36.8	50.1	< 0.0005	36.1%

**Table 1.** Level of overall student's knowledge on the entrance and exit test *Tabela 1. Nivo ukupnog znanja učenika na ulaznom i izlaznom testu* 

among the students of 3rd and 4th grade. The lowest level of knowledge on the entrance tests was noted among the 3rd grade students (28.3%). After the lectures, the students' knowledge level was 51.6%, so that the knowledge level among the 3rd grade students was increased by 82.3%, which was the highest increase in knowledge among all the respondents. The 4th grade students answered correctly to 36.8% of all the asked questions on the entrance test, while 50.1% of them gave the correct answers to the same questions on the exit test, which led to the 36.1% increase in the knowledge level (**Table 1**).

As for the risk factors that can be influenced, the students showed the highest level of knowledge on the entrance test related to the questions connected with eating habits (55%) (**Table 2**). The highest number of the correct answers on the exit test was also connected to the eating habits (70%), which led to the overall improvement in the knowledge level of 27.3%, that being statistically highly significant (p<0.0005). In addition, the students showed a high knowledge level related to the questions concerning obesity. On the entrance test, 50% of examined students gave the correct answer about this risk factor. On the exit test, 62% of the examined students gave

the correct answer regarding obesity, which led to the overall improvement in knowledge level by 24%, that also being statistically highly significant (p<0.0005). As for cigarette smoking habit, the students' knowledge level on the entrance test was 32.5%, while on the exit test, the level of knowledge was 52.5%, that meaning that the knowledge was increased by 61.5% (p<0.0005). When the students were asked about everyday physical activity, 35% of them gave the correct answer on the entrance test, while 42.5% gave the correct answer on the exit test, which led to the 21.4% improvement in the knowledge level (p=0.007). Regarding the students' knowledge about elevated serum lipid level, high blood pressure and diabetes, there was no improvement in the level of knowledge on the exit test compared with the entrance test (Table 2).

On the entrance test, 32.5% of the students answered correctly the questions concerning the change of lifestyle in order to lower the risk of CVD. During the lectures, special attention was paid to the significance of everyday life habits in the primary prevention of CVD. On the exit test, 42.5% of the students gave the correct answer, which made the overall improvement of the knowledge level of 30.7% (p=0.059) (Table 2).

**Table 2.** Student's level of knowledge for the individual risk factors for cardiovascular disease *Tabela 2.* Nivo znanja učenika u odnosu na pojedinačne faktore rizika za nastanak kardiovaskularnih bolesti

	Tests/Testovi		P-value I	Improvement (%)	
	Entrance test (%)/Ulazni test (%)	Exit test (%)/Izlazni test (	${\%}$ P-vrednost	Poboljšanje (%)	
Obesity Gojaznost	50.0	62.0	< 0.0005	24	
Physical activity Fizička aktivnost	35.0	42.5	0.007	21.4	
Smoking/Pušenje	32.5	52.5	< 0.0005	61.5	
Eating habits <i>Ishrana</i>	55.0	70.0	< 0.0005	27.3	
Diabetes <i>Šećerna bolest</i>	14.2	19.0	0.275	33.8	
Hypertension <i>Hipertenzija</i>	36.0	21.3	0.003	- 40	
Serum lipid levels Nivo masnoća u krvi	38.1	36.2	0.792	- 5	
Life style/Stil života	32.5	42.5	0.059	30.7	
Total/Ukupno	42.1	47.4	< 0.0005	12.6	

#### Discussion

According to the contemporary recommendations regarding the CVD, special attention should be paid to the prevention of risk factors development (primordial prevention), as well as to the prevention of future CVD by effective management of identified risk factors (primary prevention) [16].

No multi-decade, population-based, longitudinal studies have been conducted that would link absolute levels of risk factors in childhood to incident clinical cardiovascular events in adult life. Moreover, no randomized clinical trials have demonstrated that reduction of risk factor levels in childhood prevents cardiovascular events in adult life. Such studies are difficult to undertake because large sample sizes are needed, and multi-decade follow-up period is necessary. In addition, costs of long-term interventions and monitoring would be rather high. Large cohort studies are possible and much is expected from the National Children's Study that started in 2011 in the USA that will examine the effect of environment and genetics on the growth, development and health of children across the USA. The study will follow the cohort from before birth until 21 years of age and it is expected to contribute to better understanding of the role played by various factors on health and disease [3].

Histopathological studies have shown that both the presence and extent of atherosclerotic lesions at autopsy after unexpected death of children and young adults correlate positively and significantly with the established risk factors, namely low density lipoprotein cholesterol, triglycerides, systolic and diastolic blood pressure, body mass index, and cigarette smoking habit. Multiple epidemiological studies have demonstrated a disturbing increase in the prevalence of obesity beginning in childhood, with at least 22% of 6- to 17-year-old subjects diagnosed as overweight. This is a cause for particular concern because of the strong association between obesity and hypertension, dyslipidemia, and type II diabetes mellitus beginning in childhood [17].

The Bogalusa study findings indicate that the number of cardiovascular risk factors increases, the amount of pathological evidence for atherosclerosis in the aorta and coronary arteries beginning in early childhood. Electron beam computed tomography of coronary artery calcium and increased carotid artery intima-media thickness, an ultrasound measure of carotid artery atherosclerosis, have been evaluated in 29- to 39-year-old subjects monitored from the age of 4 years. Significant risk predictors for coronary artery calcium were obesity and elevated blood pressure in childhood and increased body mass index and dyslipidemia in young adults [18].

According to the results of our study, it was concluded that the knowledge of the students attending the chosen grammar school in Novi Sad was the least about CVD risk factors that could be influenced by changing the lifestyle, including obesity, unhealthy pattern of eating, high blood serum lipoprotein level, physical inactivity, smoking, alcohol use and stress. As a result, it has been concluded that it is necessary to repeat lectures and analysis of the entrance and exit tests among students of the same grammar school.

The study conducted among grammar school students by comparing the results from the tests done before and after the lectures showed a statistically significant increase in the students' knowledge about CVD risk factors. Particularly good results were achieved by the 3rd grade students of this grammar school, who showed the lowest knowledge level on the entrance test, but a very high level of knowledge about the CVD risk factors, especially those factors that can be influenced by the change of the lifestyle on the exit test with the increase in the overall knowledge level by more than 80% (p<0.0005).

The change of the lifestyle among children and youth by reducing or eliminating risk factors that can be influenced would include the following: an overall healthy eating pattern, reduced intake of salt, alcohol and fatty substances, appropriate body weight, desirable lipid profile, desirable blood pressure, control of fasting plasma glucose level, no new initiation of cigarette smoking, no exposure to environmental tobacco smoke, complete cessation for those who smoke, being physically active every day, reduced sedentary time (television watching, computer, video games, or time on the phone), avoidance of stressful situations whenever possible.

The study included a relatively small number of participants from a single high school in Novi Sad. Further research should obtain results and conclusions that could be extrapolated to wider population.

#### Conclusion

By analyzing the results of the performed study, we came to the conclusion that healthy lifestyle should be popularized among children and adolescents not only from Novi Sad, but also from Vojvodina and Serbia. Children and youth should be well informed about the cardiovascular disease risk factors. Lectures on the prevention of risk factors development, as well as the prevention of future cardiovascular disease by effective management of identified risk factors should be given. Special attention should be paid to the risk factors that can be influenced by changing the life style habits. That could be a way to have healthier adult population and the morbidity and mortality from cardiovascular diseases would be lowered.

#### References

- 1. Willis A, Davies M, Yates T, Khunti K. Primary prevention of cardiovascular disease using validated risk scores: a systematic review. J R Soc Med. 2012;105:348-56.
- Nićiforović Šurković O. Holistički pristup oceni zdravstvenog stanja školske dece i omladine [dissertation]. Novi Sad: Medical faculty. University of Novi Sad; 2012.
- 3. Weintraub WS, Daniels SR, Burke LE, et al; American Heart Association Advocacy Coordinating Committee, Council on Cardiovascular Disease in the Young, Council on the Kidney in Cardiovascular Disease, Council on Epidemiology and Prevention, Council on Cardiovascular Nursing, Council on Arteriosclerosis, Thrombosis and Vascular Biology, Council on Clinical Cardiology, and Stroke Council. Value of primordial and primary prevention for cardiovascular disease: a policy statement from the American Heart Association. Circulation.2011;124:967-90.
- 4. Lloyd-Jones D, Adams RJ, Brown TM, et al; American Heart Association Statistics Committee and Stroke Statistics Subcommittee. Heart disease and stroke statistics-2010 update: a report from the American Heart Association. Circulation. 2010;121:e46-e215.
- 5. Centers for Disease Control and Prevention (CDC). Prevalence of abnormal lipid levels among youths: United States, 1999–2006. MMWR Morb Mortal Wkly Rep. 2010;59:29-33.
- 6. Din-Dzietham R, Liu Y, Bielo MV, Shamsa F. High blood pressure trends in children and adolescents in national surveys, 1963 to 2002. Circulation. 2007;116:1488-96.
- 7. Ogden CL, Carroll MD, Flegal KM. High body mass index for age among US children and adolescents, 2003–2006. JAMA. 2008;299:2401-5.
- 8. McGill HC, McMahan CA, Gidding SS. Preventing heart disease in the 21st century. Implications of the Pathobiological

Rad je primljen 25. XII 2014. Recenziran 27. XII 2014. Prihvaćen za štampu 29. XII 2014. BIBLID.0025-8105:(2015):LXVIII:3-4:98-102.

- Determinants of Atherosclerosis in Youth (PDAY) Study. Circulation. 2008;117:1216-27.
- 9. McMahan CA, Gidding SS, Malcom GT, Tracy RE, Strong JP, McGill HC. Pathobiological determinants of atherosclerosis in youth risk scores are associated with early and advanced atherosclerosis. Pediatrics. 2006;118(4):1447-55.
- 10. McGill HC, Herderick EE, McMahan CA, et al. Atherosclerosis in youth. Minerva Pediatr. 2002;54(5):437-47.
- 11. Wissler RW: USA multicenter study of the pathobiology of atherosclerosis in youth. Ann N Y Acad Sci. 1991;26-39.
- 12. Mijailović V, Micić D, Mijailović M, et al. Uticaj jednogodišnjeg programa redukcione ishrane i dozirane fizičke aktivnosti na prateće bolesti gojaznosti. Med Pregl. 2004;57(1-2):55-9.
- 13. Crnobrnja V, Srdić B, Stokić E, Dujmović F, Andrejić B. Analiza učestalosti rizičnih oblika gojaznosti kod studenata Novosadskog univerziteta. Med Pregl. 2012;65(3-4):133-7.
- 14. Grujić V, Martinov-Cvejin M, Ač-Nikolić EF, Nićiforović-Šurković O. Epidemiologija gojaznosti odraslog stanovništva Vojvodine. Med Pregl. 2005;58(5-6):292-5.
- 15. Stokić EJ, Srdić B, Peter A, Ivković-Lazar TA. Masna masa tela u normalnoj uhranjenosti. Med Pregl. 2002;55(9-10):407-11.
- 16. Expert panel on integrated guidelines for cardiovascular health and risk reduction in children and adolescents: summary report. Pediatrics 2011;128 Suppl 5:S213-56.
- 17. Kavey RW, Daniels SR, Lauer RM, et al. American heart association guidelines for primary prevention of atherosclerotic cardiovascular disease beginning in childhood. Circulation. 2003;107:1562-6.
- 18. Berenson GS, Srinisavan SR, Bao W, et al. Association between multiple cardiovascular risk factors and atherosclerosis in children and young adults: The Bogalusa Heart Study. N Engl J Med. 1998;338:1650-6.

Clinical Center of Vojvodina, Department of Medical Rehabilitation, Novi Sad<sup>1</sup> University of Novi Sad, Faculty of Medicine, Novi Sad<sup>2</sup> Clinical Center of Vojvodina, Novi Sad Department of Orthopedic Surgery and Traumatology<sup>3</sup>

Original study

Originalni naučni rad

UDK 616.718-089.873:613

DOI: 10.2298/MPNS1504103K

### ASSESSMENT OF QUALITY OF LIFE IN PATIENTS AFTER LOWER LIMB AMPUTATION

PROCENA KVALITETA ŽIVOTA PACIJENATA NAKON AMPUTACIJE DONJIH EKSTREMITETA

### Aleksandar KNEŽEVIĆ<sup>1</sup>, Tatjana SALAMON<sup>2</sup>, Miroslav MILANKOV<sup>2,3</sup>, Srđan NINKOVIĆ<sup>2,3</sup>, Milica JEREMIĆ KNEŽEVIĆ<sup>2</sup> and Snežana TOMAŠEVIĆ TODOROVIĆ<sup>1,2</sup>

#### Summary

**Introduction.** Lower extremity amputation is a surgical procedure resulting in important anatomical, functional, psychological, and social consequences that can influence the quality of life of these patients. The aim of this research was to compare the quality of life of patients with lower extremity amputation and people without amputation taking into account gender differences as well as the amputation level. Material and Methods. The study was designed as a cross-sectional study which included 56 subjects. The patients from the experimental group underwent prosthetic rehabilitation treatment at the Department of Medical Rehabilitation, Clinical Centre of Vojvodina. The experimental group included 28 patients (21 male, 7 female) with lower extremity amputation, their average age being 65.36±13.64. The control group consisted of 28 age and gender matching subjects without amputation. Research ANd Development (RAND) 36 - Item Health Survey 1.0 (SF - 36) was used to measure the quality of life. Results. The results showed that patients with lower extremity amputation scored lower than the control group on all SF- 36 variables (p<0.05). None of the SF-36 variables differed between the genders (p>0.05). Seventeen (61%) patients were with transfemoral, and 11 (39%) with transtibial level of amputation. The patients with transtibial amputations scored higher on physical functioning and general health status variables (p<0.05). Conclusion. The patients with lower extremity amputations have numerous limitations compared to the control group, regardless of gender, while the patients with lower level of amputation have a higher level of physical functioning.

**Key words:** Quality of Life; Lower Extremity; Amputation; Questionnaires; Sex Characteristics; Motor Activity; Adaptation, Psychological

#### Introduction

Amputation is a surgical method by which a part or the whole extremity is being removed. Anatomical loss is also manifested by the consequential loss of the function, change of the distribution of body mass, coordination disorder and psychosocial dis-

#### Sažetak

**Uvod.** Amputacija donjih ekstremiteta predstavlja hiruršku metodu koja dovodi do značajnih anatomskih, funkcionalnih, psiholoških i socijalnih posledica koje mogu da utiču na kvalitet života ovih pacijenata. Cili studije je procena kvaliteta života osoba sa unilateralnom amputacijom donjih ekstremiteta u odnosu na osobe sa intaktnim donjim ekstremitetima kao i u odnosu na pol i nivo amputacije. Materijal i metode. Ispitivanje je koncipirano kao studija preseka i sprovedeno je nakon protetičke faze rehabilitacije na Klinici za medicinsku rehabilitaciju Kliničkog centra Vojvodine. Istraživanje je uključilo 56 osoba. Eksperimentalnu grupu je činilo 28 pacijenata (21 muškarac, 7 žena) sa jednostranom amputacijom donjih ekstremiteta, prosečne starosti 65,36 ± 13,64 godina. Kontrolnu grupu činilo je 28 osoba bez amputacije, homogenih po polu i starosti. Za procenu kvaliteta života korišćen je upitnik Research ANd Development 36 - Item Health Survey 1.0 (SF-36) preveden na srpski jezik. **Rezultati.** Dobijeni rezultati ukazuju da pacijenti sa amputacijom donjih ekstremiteta imaju statistički značajno umanjen kvalitet života u odnosu na kontrolnu grupu prema svim varijablama SF-36 (p < 0,05). Ne postoji statistički značajna razlika između vrednosti varijabli SF-36 kod različitih polova u ekperimentalnoj grupi (p > 0,05). Bilo je 17 pacijenata (61%) sa transfemoralnim i 11 (39%) sa transtibijalnim nivoom amputacije. Pacijenti sa transtibijalnim nivoom amputacije postižu značajno više vrednosti kada su u pitanju varijable fizičko funkcionisanje i opšte zdravstveno stanje (p < 0,05). **Zaključak.** Pacijenti sa amputacijom donjih ekstremiteta imaju brojna ograničenja usled emocionalnih problema i lošije fizičko funkcionisanje u odnosu na kontrolnu grupu, nezavisno od pola, dok viši nivo fizičkih sposobnosti imaju pacijenti sa nižim nivoom amputacije.

**Ključne reči:** Kvalitet života; Donji ekstremiteti; Amputacija; Upitnici; Polne karakteristike; Fizička aktivnost; Psihološka adaptacija

orders. The most common causes of surgical amputations are the complications caused by diabetes (diabetic foot) including a number of vascular complications in the form of ischemia and peripheral artery disease [1–3]. Different types of prostheses and good training to use them properly enable the

lower extremity amputees to walk normally and carry out their daily activities independently.

The World Health Organization defines the quality of life as one's own perception of their own life in the context of the culture and value systems in which they live, but also in relation to their own goals, expectations, standards and interests. The quality of life is a broad concept and consists of physical, mental and social health of an individual, his/her financial independence, i.e. level of independence and the personal attitude towards important developments in the society [4-7]. The highest number of lower extremity amputations is performed due to complications caused by a vascular disease in the old age, often followed by more comorbidities which further complicate the rehabilitation treatment and impede the normal functioning of a patient [8]. Additional problems that amputees are faced with are phantom pain, stump pain and numerous infections [9]. Proper personal hygiene, every day activities, getting in and out of cars and normal functioning are often difficult or impossible because the patients are faced with the loss of independence and need to depend on others, which considerably contributes to a poor physical, psychological, social and financial aspect of their lives [10]. The aim of this study is to assess the quality of the life of the patients with lower extremity amputation in relation to the control group, as well as to examine their quality of life, depending on the gender and the level of amputation.

#### **Material and Methods**

The study was designed as a cross sectional study and it included 56 subjects, aged 30 to 83 years. The experimental group consisted of 28 patients, their average age being  $65.36 \pm 13.64$ , with unilateral amputation of lower extremities, while the control group consisted of 28 people (average age  $63 \pm 13.74$ ) with intact lower extremities. After amputation, the patients went through prosthetic rehabilitation phase at the Department of Medical Rehabilitation, Clinical Center of Vojvodina. The

criteria for inclusion of the patients into the study were: unilateral transtibial or transfemoral amputation of lower extremities, the ability to walk with the help of prosthesis with or without aids, period of ≥ 6 months after the completion of rehabilitation treatment at the Department of Medical Rehabilitation to the time of questionnaire completion. The inclusion criteria for the control group included the presence of lower extremities, ability to walk independently, homogeneity in relation to age and gender in the experimental group and having two chronic diseases at most.

The quality of life was assessed with Research ANd Development (RAND) 36-Item Health Survey 1.0 (SF - 36) - the version translated into Serbian. The SF-36 version consists of 36 questions with multiple choice answers relating to 8 different domains (divided into two groups: the physical health and mental health component): physical functioning, limitations of their usual roles due to the physical health, pain, general health, limitations of their usual roles due to the emotional problems, energy/fatigue, emotional well-being and social functioning. The score for each scale ranges from 0 to 100, the higher score indicating a higher level of functioning or a higher level of well-being [11].

Statistical analysis of the data was performed by the statistical program STATISTICA 5.5. The results are presented using standard statistical measures of central tendency and range of results. T-test was used to test the statistical significance of independent samples.

#### Results

The conducted study included 28 patients: 21 (75%) men and 7 (25%) women) with unilateral transtibial or transfemoral amputation of lower extremities. Seventeen patients (11 men and 6 women) had transfemoral and 11 patients (10 men and 1 woman) had transtibial amputation (**Graph 1**).

The control group consisted of 28 subjects without amputations, homogenous regarding gender and

**Table 1.** The SF-36 questionnaire results (experimental and control group) *Tabela 1. Rezultati SF-36 upitnika* 

SF-36 questionnaire/Group	Experimental group	Control group	р	Т
SF-36 Upitnik/Grupa	Eksperimentalna grupa	Kontrolna grupa		
Physical functioning/Fizičko funkcionisanje	$40.18 \pm 24.47$	$84.10 \pm 17.9$	0.00	-7.66
Role limitation due to physical health <i>Ograničenje usled fizičkog zdravlja</i>	$25.89 \pm 39.37$	75.89 ±35.01	0.00	-5.02
Pain/Bol	$49.46 \pm 22.99$	$62.03 \pm 14.63$	0.017	-2.44
General health status/Opšte zdravstveno stanje	$50.14 \pm 23.89$	$69.28 \pm 18.49$	0.001	-3.35
Role limitation due to emotional problems Ograničenje usled emocionalnih problema	$38.08 \pm 41.29$	$86.90 \pm 31.87$	0.00	-4.95
Vitality/Energija/Umor	$48.57 \pm 23.37$	$70.71 \pm 14.95$	0.00	-4.22
Emotional wellbeing/Emocionalno blagostanje	56.92 ±26.43	$76.60 \pm 18.82$	0.001	-3.34
Social relations/Socijalno funkcionisanje	$62.05 \pm 26.67$	$89.28 \pm 18.23$	0.00	-4.46

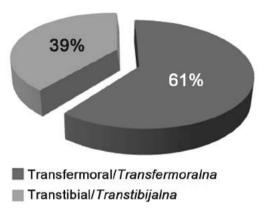

**Graph 1.** Amputation level *Grafikon 1.* Nivo amputacije

age (t = 0.809, p = 0.421) in relation to the experimental group.

The youngest subjects in both groups were 30 and the oldest were 83 years old.

The obtained results have shown a statistically significant difference in the quality of life of the patients with lower extremity amputations compared to the quality of life of the control group, present in both domains of research: the physical component of quality of life consisting of questions about their physical state, activities and pain and the mental component of their quality of life, which is explicit regarding the social functioning, vitality and emotions of the subjects (**Table 1**).

When compared to the men, the women in the experimental group attained lower scores in all tested variables, except in the variable of physical functioning of SF-36 questionnaire. This difference, however, did not reach a statistical significance (**Table 2**).

The results of the SF-36 questionnaire pertaining to different levels of amputations are shown in **Table 3.** The patients with below-knee amputations have less limitations in physical functioning (52.27  $\pm$  3.25) compared to the patients with above-knee amputations (32.35  $\pm$  21:29) (p < 0.05). A statistically significant difference is present in the domain of general health where below-knee amputees

achieve better results when their physical functioning and their own perception of their health are taken into consideration (**Table 3**).

#### Discussion

Amputation brings a major change in an individual's life, whose image of their own body is changed; movement activities and self-care are made more difficult; the psycho-social status of the patient's life is changed as well and the performance of professional and other activities are significantly affected. The most affected function is walking, especially in different terrains and slopes [10].

Lower extremities amputations are more often done on men, usually at the age between their fifties and seventies [12, 13]. In our research, the experimental and control group did not differ demographically. There were more men than women (3 times more) in both groups, and the average age of the patients with amputation was 65 years.

The biggest difference in the obtained results of the SF-36 questionnaire was in the domain of physical functioning; however, the tested subjects achieved significantly lower scores of the SF-36 questionnaire in all tested variables when compared to the control group. These results could be expected, although some authors did not find that the patients with lower extremity amputations had such deteriorated quality of life [14]. The reason for this discrepancy can probably be found in the fact that transfemoral amputations in these studies are represented in a smaller number (16%), compared to our 61% [14]. It is very likely that the ability to move has the greatest impact on a group of variables related to physical health component. We must bear in mind that a large number of factors affect these people's ability to move, as well as their overall quality of life [8, 15, 16]. Patients with lower extremity amputations usually have associated chronic diseases, such as diabetes and cardiovascular disease. The reason for such worse scores of the SF-36 questionnaire can be found in the limitations resulting from these diseases [17–23].

**Table 2.** Comparison of the SF-36 questionnaire results between men and women *Tabela 2.* Rezultati SF-36 upitnika u odnosu na pol pacijenata

SF-36 questionnaire/Gender/SF- 36 upitnik/Pol	Men/Muškarci	Women/Žene	p	T
Physical functioning/Fizičko funkcionisanje	$40 \pm 25$	$40.7 \pm 24.73$	0.94	-0.66
Role limitation due to physical health Ograničenje usled fizičkog zdravlja	$29.76 \pm 42.29$	$14.28 \pm 28.34$	0.38	0.89
Pain/Bol	$50.48 \pm 24.97$	$46.43 \pm 16.88$	0.69	0.39
General health status/Opšte zdravstveno stanje	$53.80 \pm 25.09$	$39.14 \pm 16.79$	0.16	1.43
Role limitation due to emotional problems Ograničenje usled emocionalnih problema	$44.43 \pm 43.8$	$19.02 \pm 26.2$	0.16	1.44
Vitality/Energija/umor	$52.38 \pm 23.48$	$37.14 \pm 20.38$	0.14	1.53
Emotional wellbeing Emocionalno blagostanje	$59.47 \pm 26.61$	$48.85 \pm 26.17$	0.36	0.91
Social relations/Socijalno funkcionisanje	$63.09 \pm 25.45$	$58.92 \pm 32.04$	0.73	0.35

SF-36 questionnaire/Level of amputation	Transtibial	Transfemoral	n	
SF -36 upitnik/Nivo amputacije	Transtibijalne l	Transfemoralne	p	1
Physical functioning/Fizičko funkcionisanje	$52.27 \pm 25.03$	$32.35 \pm 21.29$	0.03	2.26
Role limitation due to physical health Ograničenje usled fizičkog zdravlja	$40.90 \pm 47.79$	$16.17 \pm 30.54$	0.1	1.68
Pain/Bol	$57.95 \pm 26.36$	$43.97 \pm 19.38$	0.11	1.62
General health status/Opšte zdravstveno stanje	$61.36 \pm 25$	$42.88 \pm 20.73$	0.04	2.12
Role limitation due to emotional problems Ograničenje usled emocionalnih problema	$54.54 \pm 45.39$	$27.43 \pm 35.8$	0.08	1.76
Vitality/Energija/umor	$56.36 \pm 29.94$	$43.53 \pm 19.10$	0.16	1.44
Emotional wellbeing/Emocionalno blagostanje	$60.73 \pm 29.05$	$54.29 \pm 25.18$	0.54	0.62
Social relations/Socijalno funkcionisanje	$67.77 \pm 30.52$	$60.29 \pm 24.69$	0.67	0.42

**Table 3.** Comparison of the SF-36 questionnaire results between transfibial and transfemoral amputation level *Tabela 3. Rezultati SF-36 upitnika u odnosu na nivo amputacije* 

Compared to the control group, the patients with lower extremities amputations achieve significantly lower scores in the part of the SF-36 questionnaire pertaining to the pain variable. Such results are expected, given that the amputees experience phantom pain, pain in residual and intact extremities and back pain [9]. From this point of view, the study results of Kazemi et al. are very interesting as they found there was a greater degree of anxiety and depression in the patients with chronic pain than in the patients with phantom pain [24]. When we compared the values of variables SF-36 in the patients with lower extremity amputations in our study with the values of the same variables of the patients with rheumatoid arthritis or lumbar radiculopathy, we discovered some interesting facts [25, 26]. Some variables related to the physical component of the quality of life in our experimental group had higher values than the same variables in the patients with radiculopathy at the beginning of treatment [26]. The reason for this probably lies in the fact that these patients were examined in the acute phase of radicular disease when the symptoms (especially pain) are most prominent. Due to the existence of numerous emotional problems such as the feeling of guilt, anxiety and depressive behavior, patients with lower extremity amputations have numerous limitations caused by their emotional state [14, 27–29]. The results of the questionnaire SF-36 for assessing the quality of life in the domain of mental health indicate numerous emotional and social problems the amputees are faced with. Of these problems, the lack of energy and depression particularly stand out as they significantly contribute to the reduction in physical functioning besides the existing limitations caused by amputation [30, 31].

Literature offers scarce data concerning the differences between functional enabling of men and women after lower extremities amputation [32]. In our study, the women had lower scores of the SF-36 questionnaire in all tested variables (except the physical functioning), although this difference does

not have a statistical significance. One of the possible reasons why the women in the experimental group had lower results may be a higher number of transfemoral amputations when compared to the men. Lafebvre et al. also reported a higher number of transfemoral level of amputations in women in their research [33]. Hirsh et al. found no significant difference in the presence of pain between the genders in their study [13]. Frlan-Vrgoč et al. found no significant difference between men and women regarding their ability to walk, while Singh et al. found that the prosthetic rehabilitation was rarely successful in women when compared to men [32, 34].

The patients with transtibial amputation level are much more mobile than the patients with transfemoral amputation level [8, 35–37]. This is probably one of the reasons why the results of individual domains of the SF-36 had significantly higher values (in physical functioning and general health) in the people with transtibial amputations compared to the ones with transfemoral level of amputation. When compared to the people suffering from chronic rheumatic disease such as rheumatoid arthritis, the patients with above-knee amputations achieved lower functional status, while the patients with below-knee amputations were much more functional [25].

#### Conclusion

The quality of life of patients with lower extremity amputations is significantly reduced compared to the control group, despite quite successful and satisfactory restitution of walking function and relative independence in everyday activities. In the overall physical and mental function there is no significant difference between the genders, while the patients with different levels of amputation vary in the domain of physical function and general health. The patients with transtibial level of amputations are more functional and are of better general health compared to the patients with transfemoral amputation level.

#### References

- 1. Feinglass J, Shively VP, Martin GJ, Huang ME, Soriano RH, Rodriguez HE, et al. How 'preventable' are lower extremity amputations? A qualitative study of patient perceptions of precipitating factors. Disabil Rehabil. 2012;34(25):2158-65.
- 2. Petrovic-Oggiano G, Damjanov V, Gurinovic M, Glibetic M. Physical activity in prevention and reduction of cardiovascular risk. Med Pregl. 2010;63(3-4):200-7.
- 3. Chalya PL, Mabula JB, Dass RM, Kabangila R, Jaka H, McHembe MD, et al. Surgical management of Diabetic foot ulcers: a Tanzanian university teaching hospital experience. BMC Res Notes. 2011;4:365.
- 4. Ilic I, Milic I, Arandjelovic M. Procena kvaliteta životasadašnji pristupi. Acta Medica Medianae. 2010;49(4):52-60.
- 5. Vitterso J. Subjective well-being versus self-actualization: Using the flow-simplex to promote a conceptual clarification of subjective quality of life. Soc Indic Res. 2004;65(3):299-332.
- 6. Stewart AL, Verboncoeur CJ, McLellan BY, Gillis DE, Rush S, Mills KM, et al. Physical activity outcomes of CHAMPS II: a physical activity promotion program for older adults. Gerontol A Biol Sci Med Sci. 2001;56(8):M465-70.
- 7. Wan C, Tu X, Messing S, Li X, Yang Z, Zhao X, et al. Development and validation of the general module of the system of quality of life instruments for chronic diseases and its comparison with SF-36. J Pain Symptom Manage. 2011;42(1):93-104.
- 8. Knežević A. Faktori koji utiču na nivo osposobljenosti za hod uz pomoć proteze nakon amputacije donjih ekstremiteta. Novi Sad: University of Novi Sad; 2014.
- 9. Ephraim PL, Wegener ST, MacKenzie EJ, Dillingham TR, Pezzin LE. Phantom pain, residual limb pain, and back pain in amputees: results of a national survey. Arch Phys Med Rehabil. 2005;86(10):1910-9.
- 10. Gitter A, Bosker G. Upper and Lower Extremity Prosthetics. In: DeLisa J, editor. Physical medicine & rehabilitation: principles and practice. Philadelphia: Lippincott Williams & Wilkins; 2005. p. 1326-55.
- 11. Hays RD, Sherbourne CD, Mazel RM. The RAND 36-Item Health Survey 1.0. Health Econ. 1993;2(3):217-27.
- Peek ME. Gender differences in diabetes-related lower extremity amputations. Clin Orthop Relat Res. 2011;469(7):1951-5.
- 13. Hirsh AT, Dillworth TM, Ehde DM, Jensen MP. Sex differences in pain and psychological functioning in persons with limb loss. J Pain. 2010;11(1):79-86.
- 14. Zidarov D, Swaine B, Gauthier-Gagnon C. Quality of life of persons with lower-limb amputation during rehabilitation and at 3-month follow-up. Arch Phys Med Reh. 2009;90(4):634-45.
- 15. Fleury AM, Salih SA, Peel NM. Rehabilitation of the older vascular amputee: a review of the literature. Geriatr Gerontol Int. 2013;13(2):264-73.
- 16. Schoppen T, Boonstra A, Groothoff JW, de Vries J, Goeken LN, Eisma WH. Physical, mental, and social predictors of functional outcome in unilateral lower-limb amputees. Arch Phys Med Reh. 2003;84(6):803-11.
- 17. Bosic-Zivanovic D, Medic-Stojanoska M, Kovacev-Zavisic B. The quality of life in patients with diabetes mellitus type 2. Vojnosanit Pregl. 2012;69(10):858-63.
- 18. Hogg FR, Peach G, Price P, Thompson MM, Hinchliffe RJ. Measures of health-related quality of life in diabetes-related foot disease: a systematic review. Diabetologia. 2012;55(3):552-65.

- 19. Fusetti C, Senechaud C, Merlini M. Quality of life of vascular disease patients following amputation. Ann Chir. 2001;126(5):434-9.
- 20. Eckert K. Impact of physical activity and bodyweight on health-related quality of life in people with type 2 diabetes. Diabetes Metab Syndr Obes. 2012;5:303-11.
- 21. Balestroni G, Omarini G, Omarini P, Zotti AM. EuroQol-5D FOR quality of life assessment in cardiac rehabilitation. G Ital Med Lav Ergon. 2007;29(3 Suppl B):B56-62.
- 22. Oliva J, Fernandez-Bolanos A, Hidalgo A. Health-related quality of life in diabetic people with different vascular risk. BMC Public Health. 2012;12:812.
- 23. Bošković K, Zamurović A, Grujić V, Cigić T, Naumović N, Savić M, et al. Značaj praćenja kvaliteta života kod pacijenata sa lumbalnom radikulopatijom. Aktuelnosti iz neurologije, psihijatrije i graničnih područja. 1998;3(4):6-13.
- 24. Kazemi H, Ghassemi S, Fereshtehnejad SM, Amini A, Kolivand PH, Doroudi T. Anxiety and depression in patients with amputated limbs suffering from phantom pain: a comparative study with non-phantom chronic pain. Int J Prev Med. 2013;4(2):218-25.
- 25. Tomasevic-Todorovic S, Boskovic K, Matijevic R, Demesi-Drljan C, Pantelinac S, Knezevic A. Assessment of life quality in patients with Rheumatoid Arthritis. HealthMed. 2011;5(6):2186-90.
- 26. Boskovic K, Todorovic-Tomasevic S, Naumovic N, Grajic M, Knezevic A. The quality of life of lumbar radiculopathy patients under conservative treatment. Vojnosanit Pregl. 2009;66(10):807-12.
- 27. Horgan O, MacLachlan M. Psychosocial adjustment to lower-limb amputation: a review. Disabil Rehabil. 2004;26(14-15):837-50.
- 28. Asano M, Rushton P, Miller WC, Deathe BA. Predictors of quality of life among individuals who have a lower limb amputation. Prosthet Orthot Int. 2008;32(2):231-43.
- 29. Demet K, Martinet N, Guillemin F, Paysant J, Andre JM. Health related quality of life and related factors in 539 persons with amputation of upper and lower limb. Disabil Rehabil. 2003;25(9):480-6.
- 30. Singh R, Hunter J, Philip A. The rapid resolution of depression and anxiety symptoms after lower limb amputation. Clin Rehabil. 2007;21(8):754-9.
- 31. Singh R, Ripley D, Pentland B, Todd I, Hunter J, Hutton L, et al. Depression and anxiety symptoms after lower limb amputation: the rise and fall. Clin Rehabil. 2009;23(3):281-6.
- 32. Singh R, Hunter J, Philip A, Tyson S. Gender differences in amputation outcome. Disabil Rehabil. 2008;30(2):122-5.
- 33. Lefebvre KM, Chevan J. Sex disparities in level of amputation. Arch Phyl Med Rehabil. 2011;92(1):118-24.
- 34. Frlan-Vrgoc L, Vrbanic TS, Kraguljac D, Kovacevic M. Functional outcome assessment of lower limb amputees and prosthetic users with a 2-minute walk test. Coll Antropol. 2011;35(4): 1215-8.
- 35. Fletcher DD, Andrews KL, Butters MA, Jacobsen SJ, Rowland CM, Hallett JW. Rehabilitation of the geriatric vascular amputee patient: a population-based study. Arch Phyl Med Rehabil. 2001;82(6):776-9.

36. Raya MA, Gailey RS, Fiebert IM, Roach KE. Impairment variables predicting activity limitation in individuals with lower limb amputation. Prosth Orthot Int. 2010;34(1):73-84.

37. Behr J, Friedly J, Molton I, Morgenroth D, Jensen MP, Smith DG. Pain and pain-related interference in adults with

Rad je primljen 24. IX 2014. Recenziran 19. XI 2014. Prihvaćen za štampu 12. I 2015. BIBLID.0025-8105:(2015):LXVIII:3-4:103-108. lower-limb amputation: comparison of knee-disarticulation, transtibial, and transfemoral surgical sites. J Rehabil Res Dev. 2009;46(7):963-72.

### PROFESSIONAL ARTICLES STRUČNI ČLANCI

Oncology Institute of Vojvodina, Sremska Kamenica, Serbia Department of Nuclear Medicine<sup>1</sup> Clinical Center of Vojvodina, Department of Nuclear Medicine, Novi Sad, Serbia<sup>2</sup> Professional article Stručni članak UDK 616.681-006.6-073 DOI: 10.2298/MPNS1504109N

### RELIABILITY OF POSITRON EMISSION TOMOGRAPHY-COMPUTED TOMOGRAPHY IN EVALUATION OF TESTICULAR CARCINOMA PATIENTS

POUZDANOST POZITRONSKE EMISIONE TOMOGRAFIJE - KOMPJUTERIZOVANE TOMOGRAFI-JE U EVALUACIJI OBOLELIH OD KARCINOMA TESTISA

### Katarina NIKOLETIĆ<sup>1</sup>, Jasna MIHAILOVIĆ<sup>1</sup>, Emil MATOVINA<sup>1</sup>, Radmila ŽERAVICA<sup>2</sup> and Dolores SRBOVAN<sup>1</sup>

#### Summary

Introduction. The study was aimed at assessing the reliability of 18Ffluorodeoxyglucose positron emission tomography-computed tomography scan in evaluation of testicular carcinoma patients. Material and Methods. The study sample consisted of 26 scans performed in 23 patients with testicular carcinoma. According to the pathohistological finding, 14 patients had seminomas, 7 had nonseminomas and 2 patients had a mixed histological type. In 17 patients, the initial treatment was orchiectomy+chemotherapy, 2 patients had orchiectomy+chemotherapy+ retroperitoneal lymph node dissection, 3 patients had orchiectomy only and one patient was treated with chemotherapy only. Abnormal computed tomography was the main cause for the oncologist to refer the patient to positron emission tomography-computed tomography scan (in 19 scans), magnetic resonance imaging abnormalities in 1 scan, high level of tumor markers in 3 and 3 scans were performed for followup. Positron emission tomography-computed tomography imaging results were compared with histological results, other imaging modalities or the clinical follow-up of the patients. Results. Positron emission tomography-computed tomography scans were positive in 6 and negative in 20 patients. In two patients, positron emission tomography-computed tomography was false positive. There were 20 negative positron emission tomography-computed tomography scans performed in 18 patients, one patient was lost for data analysis. Clinically stable disease was confirmed in 18 follow-up scans performed in 16 patients. The values of sensitivity, specificity, accuracy, and positive- and negative predictive value were 60%, 95%, 75%, 88% and 90.5%, respectively. Conclusion. A high negative predictive value obtained in our study (90.5%) suggests that there is a small possibility for a patient to have future relapse after normal positron emission tomography-computed tomography study. However, since the sensitivity and positive predictive value of the study are rather low, there are limitations of positive positron emission tomography-computed tomography scan to suggest persistent disease. **Key words:** Testicular Neoplasms; Positron Emission Tomography;

**Key words:** Testicular Neoplasms; Positron Emission Tomography; Fluorodeoxyglucose 18F; Diagnostic Imaging; Predictive Value of Tests; Sensitivity and Specificity

#### Sažetak

Uvod. Cilj rada bio je utvrđivanje pouzdanosti pozitronske emisione tomografije - kompjuterizovane tomografije primenom 18F-fluorodeoksiglukoze u evaluaciji obolelih od karcinoma testisa. Materijal i metode. Istraživanjem je obuhvaćeno ukupno 26 skenova načinjenih kod 23 pacijenta obolela od karcinoma testisa. Prema patohistološkom nalazu bilo je 14 seminoma, 7 neseminoma a dva pacijenta imala su mešoviti histološki tip karcinoma. Kod 17 obolelih inicijalni tretman je podrazumevao orhiektomiju + hemioterapiju; kod dva pacijenta načinjena je orhiektomija + hemioterapija + disekcija retroperitonealnih limfnih čvorova; kod 3 pacijenta urađena je samo orhiektomija, dok je jedan pacijent tretiran samo hemioterapijom. Patološki nalaz kompjuterizovane tomografije bio je najčešća indikacija za upućivanje na pozitronsku emisionu tomografiju - kompjuterizovanu tomografiju (kod 19 skenova), patološki nalaz magnetne rezonance kod jednog skena, povišene vrednosti tumorskih markera kod 3 skena dok je kod 3 skena indikacija za snimanje bilo praćenje. Nalaz pozitronsku emisionu tomografiju - kompjuterizovanu tomografiju poređen je sa patohistološkim nalazom, drugim dijagnostičkim metodama ili kliničkim praćenjem obolelih. Rezultati. Pozitronska emisiona tomografija - kompjuterizovana tomografija bila je pozitivna kod 6 i negativna kod 20 pacijenata. Kod 2 pacijenta nalaz je bio lažno pozitivan. Bilo je 20 negativnih nalaza pozitronske emisione tomografije - kompjuterizovane tomografije načinjenih kod 18 pacijenata, jedan pacijent izgubljen je u daljem praćenju zbog čega je analizirano preostalih 19 skenova kod 17 pacijenata. Kod 18 skenova (načinjenih kod 16 pacijenata) u daljem praćenju (6-36 meseci) registrovana je klinički stabilna bolest. Senzitivnost studije bila je 60%, specifičnost 95%, tačnost 75%, pozitivna predikitivna vrednost 88%, a negativna prediktivna vrednost 90,5%. Zaključak. Visoka negativna prediktivna vrednost naše studije (90,5%) ukazuje na malu verovatnoću da kod pacijenta sa urednom pozitronskom emisionom tomografijom - kompjuterizovanom tomografijom nastane relaps oboljenja. Međutim, imajući u vidu relativno niske vrednosti senzitivnosti i pozitivne prediktivne vrednosti, zaključak je da su mogućnosti ove metode u detekciji perzistentog oboljenja ograničene. Ključne reči: Karcinomi testisa; PET-CT; Fluorodeoksiglukoza 18F; Dijagnostički imidžing; Prediktivna vrednost testova; Senzitivnost i specifičnost

#### Abbreviations

AFP  $-\alpha$ -fetoprotein

HCG - human chorionic gonadotropin

LDH – lactate dehydrogenaze

MRI – magnetic resonance imaging

CT – computed tomography

MIBI – methoxyisobutyl isonitrile

FDG – fluorodeoxyglucose

PET-CT – positron emission tomography - computed

tomography

PH – pathohistology

RPLND - retroperitoneal lymph node dissection

# Introduction

Testicular carcinoma represents 1% of all cancers in men and it is most common in the age group from 15 to 35 years. Although it is a significant cause of death in this age population, testicular carcinoma is considered curable in more than 90% of all cases [1]. The incidence of testicular cancer has doubled in the last 40 years, with the highest rates in developed countries especially affecting population of white Caucasians [2, 3]. In Europe, the highest incidence has been observed in Denmark with 9.2/100,000 [4].

Generally, all testicular carcinomas are divided into seminomas and nonseminomas. The accurate classification is important because it determines the type of treatment [5]. Seminomas originate from immature reproductive cells; they are usually well differentiated and most commonly seen in the fourth decade of life. Nonseminomas are developed from mature reproductive cells, usually seen in the third decade of life and histologically they represent a mixed type of tumors, such as embryonal cell carcinoma, choriocarcinoma, yolk sac tumor and teratoma. Teratomas are further divided into mature and immature teratomas [5, 6].

Alfa-fetoprotein (AFP), human chorionic gonadotropin (HĈG) and lactate dehydrogenaze (LDH) are routinely used tumor markers to make diagnosis, determine prognosis and follow up testicular cancer. AFP is synthesized in the liver cells and the gastrointestinal tract of the fetus. High values of this marker in adults raise suspicion of nonseminoma (AFP is elevated in 65% of patients with nonseminoma), although it can be elevated in seminoma with some elements of nonseminoma [7]. AFP is usually not elevated in pure seminomatous tumors. Placental trophoblast produces HCG immediately after the implantation of a fertilized egg into the uterine wall. HCG is a more specific tumor marker for nonseminomas (elevated in 60% of patients with advanced nonseminoma), but is also raised in 10-20% of seminomas [8, 9]. Although LDH is a less specific marker, its level reflects the growth rate and tumor burden. A high level of LDH is seen in most patients with the advanced stage of seminoma or nonseminoma [10].

In addition to the levels of AFP, HCG and LDH, physical examination of the patient and testicuar ultra-

sound are necessary to diagnose testicular cancer. It has been reported that magnetic resonance imaging (MRI) can distinguish between seminomas and non-seminomas; however, this is not clinically relevant since orchiectomy is performed as primary treatment [11, 12].

Computed tomography (CT) is still the imaging modality of choice in determining the stage of testicular cancer. The main pattern of metastatic spread for testicular cancer is through the lymphatic system from testicular lymph vessels to the retroperitoneal lymph nodes. The size of metastatic lymph node can be from 1 cm up to the large retroperitoneal masses. Huge retroperitoneal masses are easily seen and diagnosed by CT scan, but the determination of a small single lymph node suspicious for metastatic disease is usually extremely difficult. This problem is critical in situations when further patient management depends on a distinction like this, such as distinguishing of stage I from stage II. In the patients with stage I disease, only surveillance is recommended, but the patients with stage II usually need chemotherapy. A great number of studies have reported that between 25% and 30% of patients with testicular cancer have occult metastatic lymph node disease that cannot be detected by CT [13–15].

Rare testicular neoplasms, such as testicular lymphoma, could be evaluated using technetium-99m methoxyisobutyl isonitrile (99mTc-MIBI). This radiopharmaceutical, known for its role in myocardial perfusion scintigraphy, has demonstrated an increased uptake in the skeletal/bone marrow metastases as diffuse and/or focal increased uptake, especially focal/tubular MIBI activity of the femoral marrow [16, 17].

New imaging modalities, such as fluoro-deoxy-glucose (<sup>18</sup>F-FDG) positron emission tomography-computed tomography (PET-CT) may overcome these limitations of CT in detecting small lymph node metastases. Although <sup>18</sup>F-FDG is inferior to other tracers for primary staging of cancers such as testicular, prostate and bladder one, it may be useful in the selected patients with suspected high-grade cancer [18]. The main advantage of <sup>18</sup>F-FDG PET-CT compared to CT is that it is a functional imaging thus providing information about metabolically active lymph nodes. A potential advantage is the ability of <sup>18</sup>F-FDG PET-CT to detect small lymph node metastases that are not identified as enlarged on CT, which could influence the future clinical decision.

The aim of this study was to assess if <sup>18</sup>F-FDG PET-CT scan is reliable in evaluation of testicular carcinoma patients. The study represents a retrospective review of <sup>18</sup>F-FDG PET-CT scans which were recommended by oncologists to be performed in the patients with testicular cancer.

### **Material and Methods**

This retrospective study included the patients with testicular carcinoma referred for PET-CT scan to the Oncology Institute of Vojvodina in a 3-year

period (from 2011-2014). A total of 1090 <sup>18</sup>F-FDG PET-CT scans were performed in 850 patients, among them were 26 studies in 23 patients (aged 20-54, their mean age being 35.5 years) with testicular carcinoma. PET-CT was performed following the injection of 241-370 megabecquerel (MBq) of <sup>18</sup>F-FDG. The patients were prepared according to the instructions for fasting for at least 6 hours before the injection, with glucose level from 2.9 – 8.2 mmol/l at the time of injection. The patients were scanned according to the principles of previously described methodology [19]. All PET-CT scans were performed on 64-slice hybrid PET-CT scanner (Biograph, Siemens) 60-120 minutes after the injection. A 3-dimensional PET scan and lowdose unenhanced CT scan were acquired from the base of the scull to the proximal parts of the femur. CT, PET (attenuation-corrected) and combined PET-CT images were displayed for analysis and interpreted by two nuclear medicine physicians.

The clinical history data were examined in order to compare <sup>18</sup>F-FDG PET-CT results with the pathohistology (PH) reports, clinical examination, CT or any other imaging modality for a minimum of 6 months after <sup>18</sup>F-FDG PET-CT scanning. If there were no data of pathohistology, a stable disease was assumed if CT scan showed no progression of previously known abnormality or if the serum tumor markers were not elevated (AFP, HCG or LDH). Progressive disease was assumed in the patients with an enlargement of previously known CT abnormality, detection of new lesions on any imaging modality or elevation of tumor markers.

The sensitivity, specificity, accuracy, positive and negative predictive values were calculated to determine the diagnostic significance of <sup>18</sup>F-FDG PET-CT in the evaluation of testicular carcinoma.

### Results

Clinical data were collected for 23 patients; only one patient was lost for follow up. In most patients, the initial treatment prior to PET-CT was orchiectomy + chemotherapy (17 patients; 73.9%), 2 patients (8.7%) had orchiectomy + chemotherapy + retroperitoneal lymph nodes dissection (RPLND), 3 patients (13.1%) had orchiectomy only (followed by chemotherapy after PET-CT) and only one patient (4.3%) was treated with chemotherapy only (extragonadal seminoma). The pathohistology type of cancer included seminoma (14 patients; 60.9%), nonseminoma (7 patients; 30.4%) and a mixed histological type (2 patients; 8.7%).

The total number of scans performed in 23 patients was 26. The main cause for having been referred to <sup>18</sup>F-FDG PET-CT scan by an oncologist was an abnormality registered on CT (in 19 scans; 73.1%), MRI abnormalities in 1 scan (3.8%), high level of tumor markers in 3 scans (11.5%) and 3 scans (11.5%) were performed for follow-up. Tumor markers were elevated in 3 patients, and two of them

had elevated both AFP and HCG (mixed type, and in nonseminoma) and only AFP was elevated in one patient (seminoma). One patient with elevated tumor markers had positive PET scan, he was operated and pathohistology (PH) results confirmed metastases of testicular carcinoma. Two patients had negative scans, one was later assumed to have progressive disase according to much higher levels of tumor markers than at the time of the scan and one was clinically stable.

The results showed positive <sup>18</sup>F-FDG PET-CT scan in 6 (23.1%) and normal in 20 (76.9%) patients. A true positive scan was found in 4 (66.7%), and PET-CT was false positive in two patients (33.3%). True positive <sup>18</sup>F-FDG PET-CT findings were confirmed pathohistologically in two patients (one with seminoma and the other one with nonseminoma), and two patients (both seminoma) were treated with chemotherapy with a significant reduction in the size of retroperitoneal lymph nodes (**Figures 1** and **2**). The sites of <sup>18</sup>F-FDG accumulation were retroperitoneal, inguinal lymph nodes and a bone (a rib).

A false positive <sup>18</sup>F-FDG PET-CT scan (a patient with embryonal cell carcinoma) registered <sup>18</sup>F-

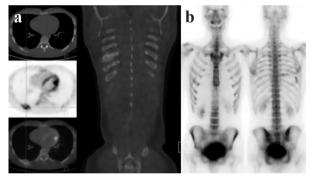

**Figure 1**. A 30-year-old man with right-sided nonseminoma (PH: mature teratoma+immature teratoma+embrional cell carcinoma with elements of Yolk sac differentiation+trophoblastic cells). Initial treatment – right orchiectomy followed by chemotherapy. Reffered to PET for evaluation of elevated tumor markers. a) <sup>18</sup>F-FDG PET-CT scan revealed FDG-avid focus in the posterior part of the right 8th rib with local thickening of the pleura (SUV max 4.8). b) bone scintigraphy with <sup>99m</sup>Tc-diphosphonate shows osteolitic lesion of the same rib. He was operated (resection of the rib), PH: Mature teratoma with elements of immature teratoma.

Slika 1. 30-godišnji pacijent sa desnostranim nonseminomom (PH: mature teratoma+immature teratoma+karcinom embrionalnih ćelija sa elementima Yolk sac diferencijacije+trofoblastične ćelije). Početna terapija – desna orhiektomija praćena hemioterapijom. Upućen na PET radi evaluacije eleviranih tumorskih markera. a) <sup>18</sup>F-FDG PET-CT ukazuje na FDG-avidan fokus na posteriornom delu VIII-og rebra desno uz evidentno lokalno zadebljanje pleure (SUV max 4,8). b) scintigrafija skeleta sa <sup>99m</sup>Tc-difosfonatom ukazuje na osteolitičke lezije istog rebra. Operisan (resekcija rebra). PH: Mature teratoma sa elementima immature teratoma.

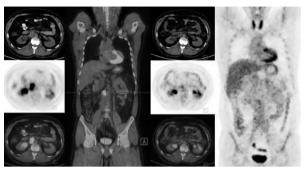

**Figure 2**. A 42-year-old man with stage IIC disease from right-sided seminoma. Initial treatment – right orchiectomy followed by chemotherapy. Reffered to PET for evaluation of CT abnormality. a) First <sup>18</sup>F-FDG PET-CT scan (left part of the figure) revealed FDG-avid aortocaval lymph nodes (SUV max 11.3). b) Second <sup>18</sup>F-FDG PET-CT scan (right side of the figure), performed after chemotherapy, was normal suggesting complete response to therapy.

Slika 2. 42-godišnji pacijent sa desnostranim seminomom u stadijumu IIC. Početna terapija – desna orhiektomija praćena hemioterapijom. Upućen na PET radi evaluacije patološkog CT nalaza. a) Prvi <sup>18</sup>F-FDG PET-CT (leva strana slike) ukazuje na FDG-avidan aortokavalni limfni čvor (SUV max 11,3). b) Drugi <sup>18</sup>F-FDG PET-CT (desna strana slike), načinjen nakon aplikovane hemioterapije, uredan je i ukazuje na kompletan odgovor na primljenu terapiju

FDG-avid retroperitoneal lymph nodes, after PET-CT RPLND was performed and there was no evidence of tumor cells (PH: necrosis) in the PH report (**Figure 3**). Another false positive <sup>18</sup>F-FDG PET-CT scan reported <sup>18</sup>F-FDG-avid mediastinal lymph nodes, mediastinoscopy of the paratracheal lymph nodes was performed and PH confirmed lymphadenitis granulomatosa non necroticans.

Twenty negative PET-CT scans were performed in 18 patients, one patient was lost for data analysis and the remaining 19 scans in 17 patients were further analyzed. The further follow up (6-36 months) showed clinically stable disease in 18 scans (performed in 16 patients) (88.9%) and those scans were considered to be true negative. Pathohistological proof of a 18F-FDG non-avid CT abnormality was found in one patient. Following a biopsy using bronchoscopy the histopathology showed no evidence of tumor (**Figure 4**). The patient with false negative <sup>18</sup>F-FDG PET-CT scan (PH: yolk sac choriocarcinoma+mature teratoma) was reffered to <sup>18</sup>F-FDG PET-CT because he had elevated tumor markers (HCG, 12 mU/mL; AFT, 14 IU/mL; LDH was normal). During the 13-month follow-up, tumor markers significantly increased: AFP was reported to be five times higher and HCG 150 times higher.

After <sup>18</sup>F-FDG PET-CT, one out of 23 patients was lost for follow-up and the data were collected for 22 patients. When there was regression or no progression on CT abnormality and no elevation of

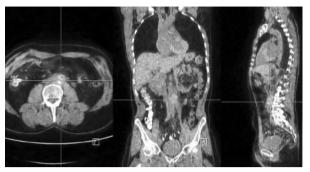

**Figure 3**. A 36-year-old man with stage IV disease from left-sided nonseminoma (embryonal cell carcinoma). Initial treatment: right orchiectomy + chemotherapy + RPLND. Reffered to PET for evaluation of CT abnormality. <sup>18</sup>F-FDG PET-CT scan revealed FDG-avid left paraaortic lymph node (SUV max 5.5). He was operated (RPLND), PH: Necrosis.

Slika 3. 36-godišnji pacijent sa levostranim nonseminomom (karcinom embrionalnih ćelija) u stadijumu IV. Početna terapija: desna orhiektomija + hemioterapija + RPLND. Upućen na PET radi evaluacije patološkog CT nalaza. <sup>18</sup>F-FDG PET-CT ukazuje na FDG-avidan limfni čvor paraaortalno levo (SUV max 5,5). Operisan (RPLND), PH: Nekroza.

tumor markers, the disease was clinically stable (14 patients; 63.6%). One of patients from this group was with negative <sup>18</sup>F-FDG PET-CT scan but treated with chemotherapy after the scan because he was referred to chemotherapy by his urologist. If tumor markers continued to rise (1 patient; 4.5%) or there was evidence of progression previously diagnosed or newly detected abnormality on any imaging modality (none of the patients), the patient was considered to have clinically progressive disease. When the patient received chemotherapy after PET-CT with significant regression of tumor mass on any imaging modality, he was considered to have clinical response to therapy (2 patients after chemotherapy; 9.1%). In five patients (22.7%), PH was obtained as a result of operation (3) or invasive diagnostic procedures (2) (Table 1). The sensitivity, specificity, accuracy, positive and negative predictive values were 60%, 95%, 75%, 88% and 90.5%, respectively.

#### **Discussion**

The main way of metastatic spread of testicular carcinoma is through the lymphatic vessels. Most frequently, right-sided tumors spread to the aortocaval nodes, precaval nodes and right paracaval and retrocaval nodes, while left-sided tumors usually spread to the left paraaortic nodes and preaortic nodes. CT is still the main imaging modality for staging, evaluation and follow-up of testicular carcinoma patients [20, 21]. However, there are some limitations in the ability of CT to diagnose small volume metastatic disease [22, 23]. Further develop-

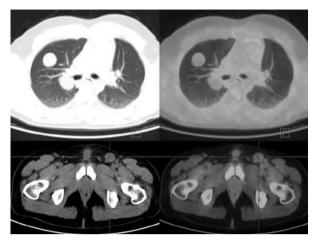

Figure 4. A 30-year-old man with right-sided nonseminoma (embryonal cell carcinoma). Initial treatment – right orchiectomy followed by chemotherapy. Reffered to PET because of CT abnormality. <sup>18</sup>F-FDG PET-CT scan showed FDG-nonavid pulmonary node and non-avid left inguinal lymph node. Bronchoscopy was performed, PH: no presence of tumor cells; in follow-up period inguinal lymph node clinicaly decreased.

Slika 4. 30-godišnji pacijent sa desnostranim nonseminomom (karcinom embrionalnih ćelija). Početna terapija – desna orhiektomija praćena hemioterapijom. Úpućen na PET radi evaluacije patološkog CT nalaza. <sup>18</sup>F-FDG PET-CT ukazuje na FDG-neavidan plućni čvor i FDG-neavidan ingvinalni limfni čvor levo. Načinjena je bronhoskopija, PH: nema tumorskih ćelija; tokom kliničkog praćenja evidentira se smanjenje ingvinalnog limfnog čvora levo.

ment in imaging methods may overcome these limitations, specially in the possibility to diagnose small metastases in retroperitoneal lymph nodes, such as <sup>18</sup>F-FDG PET-CT and MRI with lymphotrophic nanoparticles. An important advantage of <sup>18</sup>F-FDG PET-CT as a functional imaging over CT

is the possibility to identify metabolically active disease. Albers et al. compared <sup>18</sup>F-FDG PET-CT with CT in staging testicular carcinoma and have suggested that <sup>18</sup>F-FDG PET-CT is useful for detecting viable tumor in lesions detected with CT and it may prevent false-positive diagnosis in stage II [24]. In the patients with testicular cancer in stage I, the same study has shown that PET does not improve

staging over the CT [24].

The results of our study have shown that two patients with positive <sup>18</sup>F-FDG PET-CT scan (both seminoma) were successfully treated with chemotherapy after PET-CT scan. Seminoma is very sensitive to chemotherapy, and after the completion of treatment, residual mass (necrosis, fibrosis) is sometimes present. <sup>18</sup>F-FDG PET-CT has shown to be the best imaging modality in differentiation of such residual mass [25]. De Santis et al. performed PET scan in this group of patients with PH verification after the scan and reported no false-positive findings, suggesting that PET scan is highly specific for tumor viability [25]. In our group of patients, there were two cases with false positive result, when PH confirmed necrotic or granulomatous tissue in <sup>18</sup>F-FDG-avid lymph nodes of retroperitoneum and mediastinum. In the study of 24 PET scans performed in 19 patients, Lewis et al. reported that out of 12 positive scans there were 4 false positive scans that led to surgical resections of residual masses revealing only fibrosis, necrosis or inflammation [26]. Muggia et al. reported a case of false positive mediastinal finding in a patient with seminoma [27]. Many investigators have reported a certain number of false positive PET-CT findings in the follow-up of seminoma cancer patients [26, 28, 29]. In our study, there were 18 normal <sup>18</sup>F-FDG PET-CT scans performed in 16 patients, and most of them (15; 93.75%) were true negative, which suggests that normal PET scan was a good predictor of future stable disease. A high negative predictive

**Table 1.** Characteristics of patients with testicular carcinoma (S=seminoma, NS=nonseminoma, M=mixed type) according to type of follow up.

**Tabela 1.** Karakteristike pacijenata sa testikularnim karcinomom (S = seminom, NS = nonseminom, M = mešoviti tip) prema vrsti praćenja

Patients Pacijenti	PH tumor type PH tip tumora			Type of follow up Vrsta praćenja	Follow up (months)  Praćenje (meseci)	Diagnostic significance Dijagnostička signifikantnost
(22)	S	NS	M			
5	2	3	-	PH verification PH verifikacija	6-28	TP=2 FP=2 TN=1
1	-	1	-	Clinical progression Klinička progresija	13	FN
14	10	2	2	Clinically stable disease Klinički stabilna bolset	6-36	TN
2	2	-	-	Clinical response to therapy Klinički odgovor na terapiju	10-15	TP

value of our study (90.5%) suggests that there is a very small possibility for a patient to have future relapse of the disease after negative PET-CT study. Many studies recommend surveillance as a method of choice in the follow-up of patients with negative PET-CT scan because they are unlikely to relaps and do not require any further treatment [30, 31]. However, there are other studies, such as the study performed by Huddart et al, that report a high relapse rate in this group of patients [32]. In our study group, only one false negative <sup>18</sup>F-FDG PET-CT scan was noted in a patient of nonseminoma who was reffered to PET-CT because he had elevated tumor markers. In the 13-month follow-up period, his tumor markers significantly increased since the time of <sup>18</sup>F-FDG PET-CT scan, thus suggesting that the scan was false negative. However, we did not have a chance to perfom a follow-up scan, which is why this false negative scan should be understood tentativley. Hain et al. investigated 23 scans of testicular carcinoma with elevated tumor markers, and found that a subsequent PET-CT was positive in three out of five false negative cases and PET-CT was the first imaging technique to identify the site of recurrence [33]. Therefore, when tumor markers are elevated and imaging findings are normal (including negative PET-CT scan), the most appropriate follow-up imaging may be to repeat PET-CT.

Since patients suffering from testicular carcinoma are mainly young, they should be spared radiation burden as much as possible which is why it is important to choose those imaging techniques providing most appropriate information for future treatment options. Therefore, although CT is still a crucial technique, PET-CT can be helpful in certain clinical situations.

The major limitation of our investigation is a small number of patients as a result of not so frequent pathology among those who are referred to PET-CT. Another limitation is the fact that in some cases etiology was obtained with clinical follow-up instead of pathohistology report. We will try to overcome these limitations in our additional future research work.

#### Conclusion

The results of our study indicate that <sup>18</sup>F-fluoro-deoxyglucose positron emission tomography-computed tomography scan is recommended in the follow-up of patients with testicular carcinoma particularly due to the high probability of normal scan to assure oncologist of low likelihood of relapse of the disease. However, since the sensitivity and positive predictive values of the study are rather low, there are limitations of positive <sup>18</sup>F-fluorodeoxyglucose positron emission tomography-computed tomography scan to suggest persistent disease. Therefore, the oncologist should not rely only on the results of the positron emission tomography-computed tomography scan in making decisions about future treatment of patients with positive positron emission tomography-computed tomography findings.

#### References

- 1. Bosl GJ, Motzer RJ. Testicular germ-cell cancer. N Engl J Med. 1997;337(4):242-53.
- 2. Huyghe E, Matsuda T, Thonneau P. Increasing incidence of testicular cancer worldwide: a review. J Urol. 2003;170(1):5-11.
- 3. Ferlay J, Shin HR, Bray F, Forman D, Mathers C, Parkin DM. Estimates of worldwide burden of cancer in 2008: GLO-BOCAN 2008. Int J Cancer. 2010;127(12):2893-917.
- 4. McGlynn KA, Devesa SS, Sigurdson AJ, Brown LM, Tsao L, Tarone RE. Trends in the incidence of testicular germ cell tumors in the United States. Cancer. 2003;97(1):63-70.
- 5. Mostofi FK, Sesterhenn IA, Davis CJ Jr. Immunopathology of germ cell tumors of the testis. Semin Diagn Pathol. 1987;4(4):320-41.
- 6. Collins DH, Pugh RC. Classification and frequency of testicular tumours. Br J Urol. 1964;36:Suppl:1-11.
- 7. Ruoslahti E, Seppälä M. Alpha-Fetoprotein in cancer and fetal development. Adv Cancer Res. 1979;29:275-346.
- 8. Mann K, Saller B, Hoermann R. Clinical use of HCG and hCG beta determinations. Scand J Clin Lab Invest Suppl. 1993;216:97-104.
- 9. Berger P, Sturgeon C, Bidart JM, Paus E, Gerth R, Niang M, et al. The ISOBM TD-7 Workshop on hCG and related molecules. Towards user-oriented standardization of pregnancy and tumor diagnosis: assignment of epitopes to the three-dimensional structure of diagnostically and commercially relevant monoclonal antibodies directed against human chorionic gonadotropin and derivatives. Tumour Biol. 2002;23(1):1-38.

- 10. Gori S, Porrozzi S, Roila F, Gatta G, De Giorgi U, Marangolo M. Germ cell tumours of the testis. Crit Rev Oncol Hematol. 2005;53:141-64.
- 11. Tsili AC, Tsampoulas C, Giannakopoulos X, Stefanou D, Alamanos Y, Sofikitis N, et al. MRI in the histologic characterization of testicular neoplasms. AJR Am J Roentgenol. 2007;189(6):W331-7.
- 12. Kim W, Rosen MA, Langer JE, Banner MP, Siegelman ES, Ramchandani P. US MR imaging correlation in pathologic conditions of the scrotum. Radiographics. 2007;27(5):1239-53.
- 13. Thompson PI, Nixon J, Harvey VJ. Disease relapse in patients with stage I nonseminomatous germ cell tumor of the testis on active surveillance. J Clin Oncol. 1988;6(10):1597-603.
- 14. Nicolai N, Pizzocaro G. A surveillance study of clinical stage I nonseminomatous germ cell tumors of the testis: 10-year followup. J Urol. 1995;154(3):1045-9.
- 15. Read G, Stenning SP, Cullen MH, Parkinson MC, Horwich A, Kaye SB, et al. Medical research council prospective study of surveillance for stage I testicular teratoma. Medical Research Council Testicular Tumors Working Party. J Clin Oncol. 1992;10(11):1762-8.
- 16. Mihailovic J, Stefanovic Lj, Zecevic D. Myocardial perfusion imaging using 99mTc-MIBI in patients with dilated cardiomyopathy: methodology and its clinical use. Med Pregl. 1993;46 Suppl 1:14-6.
- 17. Shih WJ1, Kwolek DS, Lahr B. Testicular lymphoma with bone/bone marrow metastases illustrated by scrotal sono-

- graphy, spinal MRI, and total body Tc-99m HMDP and Tc-99m MIBI images. Ann Nucl Med. 1999;13(5):293-7.
- 18. Balenovic A, Mihailovic J, Jazvic M, Tabain A, Grbac-Ivankovic S. PET/CT in renal and bladder cancers. Arch Oncol 2012;20(3-4):97-102.
- 19. Sobic-Saranovic D, Grozdic I, Videnovic-Ivanov J, Vucinic-Mihailovic V, Artiko V, Saranovic D, et al. The utility of 18F-FDG PET/CT for diagnosis and adjustment of therapy in patients with active chronic sarcoidosis. J Nucl Med. 2012;53(10):1543-9.
- 20. Williams RG, Koehler PR. Normal anatomy and limitations in CT interpretation of lymph node disease. J Comput Tomogr. 1979;3(3):190-6.
- 21. Brunereau L, Bruyère F, Linassier C, Baulieu JL. The role of imaging in staging and monitoring testicular cancer. Diagn Interv Imaging. 2012;93(4):310-8.
- 22. Freedman LS, Parkinson MC, Jones WG, Oliver RT, Peckham MJ, Read G, et al. Histopathology in the prediction of relapse of patients with stage I testicular teratoma treated by orchidectomy alone. Lancet. 1987;2(8554):294-8.
- 23. Peckham MJ, Barrett A, Husband JE, Hendry WF. Orchidectomy alone in testicular stage I non-seminomatous germcell tumours. Lancet. 1982;2(8300):678-80.
- 24. Albers P, Bender H, Yilmaz H, Schoeneich G, Biersack HJ, Mueller SC. Positron emission tomography in the clinical staging of patients with Stage I and II testicular germ cell tumors. Urology. 1999;53(4):808-11.
- 25. De Santis M, Becherer A, Bokemeyer C, Stoiber F, Oechsle K, Sellner F, et al. 2-18fluoro-deoxy-D-glucose positron emission tomography is a reliable predictor for viable tumor in postchemotherapy seminoma: an update of the prospective multicentric SEMPET trial. J Clin Oncol. 2004;22(6):1034-9.
- 26. Lewis DA, Tann M, Kesler K, McCool A, Foster RS, Einhorn LH. Positron emission tomography scans in postche-Rad je primljen 6. VIII 2014.

Recenziran 12. I 2015. Prihvaćen za štampu 18. II 2015. BIBLID.0025-8105:(2015):LXVIII:3-4:109-115.

- motherapy seminoma patients with residual masses: a retrospective review from Indiana University Hospital. J Clin Oncol. 2006;24(34):e54-5.
- 27. Muggia FM, Conti PS. Seminoma and sarcoidosis: a cause for false positive mediastinal uptake in PET? Ann Oncol. 1998;9(8):924.
- 28. Siekiera J, Małkowski B, Jóźwicki W, Jasiński M, Wronczewski A, Pietrzak T. Can we rely on PET in the follow-up of advanced seminoma patients? Urol Int. 2012;88(4):405-9.
- 29. Karapetis CS, Strickland AH, Yip D, Steer C, Harper PG. Use of fluorodeoxyglucose positron emission tomography scans in patients with advanced germ cell tumour following chemotherapy: single-centre experience with long-term follow up. Intern Med J. 2003;33(9-10):427-35.
- 30. Lassen U, Daugaard G, Eigtved A, Højgaard L, Damgaard K, Rørth M. Whole-body FDG-PET in patients with stage I non-seminomatous germ cell tumours. Eur J Nucl Med Mol Imaging. 2003;30(3):396-402.
- 31. Cremerius U, Wildberger JE, Borchers H, Zimny M, Jakse G, Günther RW, et al. Does positron emission tomography using 18-fluoro-2-deoxyglucose improve clinical staging of testicular cancer?--Results of a study in 50 patients. Urology. 1999;54(5):900-4.
- 32. Huddart RA, O'Doherty MJ, Padhani A, Rustin GJ, Mead GM, Joffe JK, et al. 18fluorodeoxyglucose positron emission tomography in the prediction of relapse in patients with high-risk, clinical stage I nonseminomatous germ cell tumors: preliminary report of MRC Trial TE22: the NCRI Testis tumour clinical study group. J Clin Oncol. 2007;25(21):3090-5.
- 33. Hain SF, O'Doherty MJ, Timothy AR, Leslie MD, Harper PG, Huddart RA. Fluorodeoxyglucose positron emission tomography in the evaluation of germ cell tumours at relapse. Br J Cancer. 2000;83(7):863-9.

Clinical Center of Vojvodina, Novi Sad Department of Orthopedic Surgery

Professional article Stručni članak UDK 616.728.3-08:613.7 DOI: 10.2298/MPNS1504116N

# INFLUENCE OF DIFFERENT LEVELS OF SPORTS ACTIVITIES ON THE QUALITY OF LIFE AFTER THE RECONSTRUCTION OF ANTERIOR CRUCIATE LIGAMENT

UTICAJ RAZLIČITIH NIVOA SPORTSKE AKTIVNOSTI NA KVALITET ŽIVOTA POSLE REKON-STRUKCIJE PREDNJEG UKRŠTENOG LIGAMENTA

# Srđan NINKOVIĆ, Snežana AVRAMOV, Vladimir HARHAJI, Mirko OBRADOVIĆ, Miodrag VRANJEŠ and Miroslav MILANKOV

#### Summary

Introduction. The goal of this study was to examine the nature and presence of influence of different levels of sports activity on the life quality of the patients a year after the reconstruction of anterior cruciate ligament. Material and Methods. The study included 185 patients operated at the Department of Orthopedic Surgery and Traumatology of the Clinical Centre of Vojvodina, who were followed for twelve months. Data were collected using the modified Knee Injury and Osteoarthritis Outcome Score questionnaire which included the Lysholm scale. Results. This study included 146 male and 39 female subjects. The reconstruction of anterior cruciate ligament was equally successful in both gender groups. In relation to different types of sports activity, there were no differences in the overall life quality measured by the questionnaire and its subscales, regardless of the level (professional or recreational). However, regarding the level of sports activities, there were differences among the subjects engaged in sports activities at the national level as compared with those going in for sports activities at the recreational level, and particularly in comparison with physically inactive population. A significant correlation was not found by examining the aforementioned relationship between sports activities. Conclusions. This study has shown that the overall life quality a year after the reconstruction of the anterior cruciate ligament does not differ in relation to either the gender of the subjects or the type of sports activity, while the level of sports activity does have some influence on the quality of life. Professional athletes have proved to train significantly more intensively after this reconstruction than those going in for sports recreationally.

**Key words**: Sports: Ouality of Life: Anterior Cruciate Ligament: Anterior Cruciate Ligament Reconstruction; Recreation; Athletes; Sex Characteristics

#### Introduction

Sports has become a global game in the modern society and the number of sports injuries is increasing as a result of the imposed requirement to achieve top sports results often not regarding the psychological and physical possibilities of an individual

#### Sažetak

Uvod. Cili ove studije bio je ispitivanje prirode i postojanja uticaja različitih nivoa sportske aktivnosti na kvalitet života pacijenata, godinu dana nakon rekonstrukcije prednjeg ukrštenog ligamenta. Materijal i metode. Studija je obuhvatila 185 pacijenata Klinike za ortopedsku hirurgiju i traumatologiju Kliničkog centra Vojvodine, praćenih tokom perioda od 12 meseci. Podaci su prikupljani pomoću modifikovanog Knee Injury and Osteoarthritis Outcome Score upitnika koji sadrži Lišolmovu skalu. Rezultati. Studija je obuhvatila 146 muških i 39 ženskih ispitanika. Rekonstrukcija prednjeg ukrštenog ligamenta bila je podjednako uspešna u obe populacije. U odnosu na različite tipove sportskih aktivnosti, nije bilo razlika u ukupnom kvalitetu života merenim upitnikom i njegovim supskalama, nezavisno od nivoa (profesionalni ili rekreativni). Bolji kvalitet života u odnosu na nivo sporskih aktivnosti, pokazali su ispitanici na nacionalnom nivou u poređenju sa onima na rekreativnom nivou, a svi nivoi sportskih aktivnosti poređeni su sa neaktivnima. Značajna korelacija nije pronađena ispitivanjem navedenih odnosa između sportskih aktivnosti. Zaključak. Sprovođenjem ove studije pokazano je da se ukupni kvalitet života godinu dana nakon rekonstrukcije prednjeg ukrštenog ligamenta ne razlikuje u odnosu na pol ispitanika ili tip sportske aktivnosti, dok nivo sportskih aktivnosti ima neki uticaj na kvalitet života. Značajno intenzivnije treniraju profesionalni sportisti u odnosu na rekreativne nakon rekonstrukcije. Ključne reči: Sport; Kvalitet života; Prednji ukršteni ligament; Rekonstrukcija prednjeg ukrštenog ligamenta; Rekreacija; Sportisti; Polne karakteristike

[1]. The most frequent injuries are injuries of the knee ligaments, especially of the anterior cruciate ligament (Ligamentum cruciatum anterius – LCA). Anterior cruciate ligament (ACL) maintains the stability of the knee and prevents anterior sliding of the tibia relative to femur thus contributing to nor-

mal function of the knee [2, 3] Injuries of the ante-

#### Abbreviations

ACL – anterior cruciate ligament

KOOS - Knee Injury and Osteoarthritis Outcome Score

BTB - bone-to-bone

rior cruciate ligament require special attention in training and competition of athletes because they induce serious consequences and are one of the leading risk factors for early development of degenerative processes in the knee joint [4, 5]. They lead to difficulties in walking, running and jumping especially during the change of direction and thus reduce the quality of patients' life. The level of activities which the injured athlete will regain after the therapy is the most significant. The aim of the ACL reconstruction is to regain the knee stability, increase the quality of life, maintain the range of motion and thus protect the knee from further damage. A successful ACL reconstruction is the "quality of life" operation which enables young people to return to their professional, life and sports activities [1].

According to the World Health Organization (WHO), the quality of life presents a personal observation of one's own position in life in the cultural value system in which an individual lives related to his own aims, expectations, standards and interests [6]. It is made of physical health of an individual, one's psychological status, financial independence, social relations and their relations to significant characteristics of the environment [7]. In the contemporary clinical practice, the concept of quality of life is gaining a great significance in analysis of problems in various clinical situations [8]. The evaluation of quality of life can be subjective or personal and objective or an evaluation done by an observer. The scales are designed to measure the range in which a person is satisfied by the quality of life.

The aim of our study was to measure the quality of life of professional and recreational athletes as well as to determine whether different levels of sports activities influence the quality of life a year after the ACL reconstruction.

#### **Material and Methods**

A registry was introduced at the Department of Orthopedic Surgery and Traumatology, Clinical Center of Vojvodina in Novi Sad in 2012 in order to provide the insight into the quality of life after the ACL reconstruction. The quality of life questionnaire provides an objective image a year after the surgery and the patients express their opinion and evaluation of the treatment results and the quality of life.

of the treatment results and the quality of life.

The research was approved by the Ethics Committee of the Clinical Center of Vojvodina in Novi Sad and it was conducted as a cross-sectional study. The study provided the insight into the quality of life of professional and recreational athletes at different levels of sports activity. The data were collected from the registry of patients operated at the Department of Orthopedic Surgery and Traumatology and the questionnaire was sent to the patients by e-mail during the period from January 1st, 2013 to December 31st, 2013. The exclusion criteria were the patient's wish not to participate and not replying to e-mail or telephone call.

The variables were operationalized through the questionnaire which consisted of three segments - after general information, the first part included questions about closer description of the injury characteristics, the second part was the Knee Injury and Osteoarthritis Outcome Score (KOOS) questionnaire with some added questions relevant for the research, and the third part was the Lysholm score.

The KOOS questionnaire [9] is used for injuries of the knee which may lead to posttraumatic osteoarthritis - ACL, meniscal and cartilage injuries. It consists of 43 questions in five subscales. It is constructed as a Likert type multilevel scale where lower score means better or higher result. The questionnaire is divided into five sections. The first section refers to the quality of life after the ACL reconstrucion, the second section refers to data regarding the pain during various activities, the third section refers to daily activities, the fourth section refers to the level of physical activity and the fifth section refers to the patient's own awareness about the quality of life and the way he perceives his injury. The term "during the past week" is the time on which the participant has to focus.

The Lysholm scale is one-dimensional and consists of eight questions which are scored by the previously determined system. In this case, a higher score means a higher result. The score spans from 0 to 100 and has four grades: poor (<65), fair (66-83), good (84-90), and excellent (>90).

**Table 1**. Gender differences in the KOOS questionnaire *Tabela 1*. *Polna razlika u KOOS upitniku* 

GENDER (male/female)/POL (muški/ženski)	t-test	p
Life quality/Kvalitet života	-0,79	0.46 (>0.05)
Pain intensity/Intenzitet bola	1,09	0.27 (>0.05)
Usual activities/Uobičajene aktivnosti	-0,05	0.95 (>0.05)
Sports activities/Sportske aktivnosti	-0.6	0.53 (>0.05)
Life quality awareness/Svest o kvalitetu života	-1.08	0.27 (>0.05)
KOOS	-0.60	0.54 (>0.05)
Lysholm score/Lišolmov skor	1.89	0.06 (>0.05)

**Table 2**. Differences in the KOOS questionnaire score according to the type of sports activities and intensity of training

Tabela 2. Razlika u rezultatu KOOS upitnika prema tipu sportskih aktivnosti i intenzitetu treninga

Sports activity	AA		SD	
(professional/amateur athletes) Sportske aktivnosti (profesionalni sportisti/amateri,	Professional athletes Professionalni sportisti		es Professional athletes Profesionalni sportisti	
Intensity of training Intenzitet treninga	2.13	2.52	0.91	0.97
KOOS	112.37	107.16	17.96	19.16
Lysholm score/Lišolmov skor	90.27	89.39	8.52	8.25

Out of 185 patients included in the study, 146 were males and 39 females. The average age of the whole group was 26.1 (16-55), being 26.9 for males and 23.3 for females. The ACL reconstruction was performed between January 1st, 2012 and December 31st, 2012. The follow-up period lasted 12 months. The left knee was injured in 73 and the right knee in 112 cases. The injuries occurred during recreational sports activities (95), professional sports activities (84), walking (4), training (1) and one participant injured his knee in a traffic accident. According to the level of sports activity, all participants were graded to international (26), state (43), regional (28), recreational level (82) and amateurs (6). In almost all cases (99%), the bone-to-bone (BTB) surgical technique was performed and the "Hamstring" technique was performed in 1% of the cases.

The first assignment, i.e. the display of the sample structure and relevant characteristics which caused the nature of the variables in this research, was carried out by descriptive statistics. The t-test for independent samples was used for the second assignment, i.e. determination of differences in questionnaire and its subscales of measured life quality related to gender, sports activity and training intensity prior to surgery. F-test was used for the third assignment, i.e. determining the differences of life quality related to the level of sports activity. The correlation (Spearman's Rho) was used for the fourth assignment, i.e. determining the correlation of the aforementioned relationship between sports activities. The data were processed by the software IBM SPSS Statistics 21.0 of the statistical software package IBM SPSS (Statistical Package for the Social Sciences) and are displayed by tables and graphs.

## Results

The overall level of reliability of the complete questionnaire is very satisfactory. There were no differences in the KOOS questionnaire score related to the gender, while the difference on the Lysholm scale occurred due to the unevenness of the gender distribution of the sample (**Table 1**). The male population prevailed in this study sample. When the subjects were compared according to the type of sports activity, there was no difference in the questionnaire subscales nor in the Lysholm scale, no matter whether they were professional or recreational athletes (**Tables 2** and **3**).

A year after the reconstruction, the average value of the training intensity by the groups was AA=2.13 for professional athletes and AA=2.52 for recreational athletes (**Table 2**) according to the scale 1-4 (where 1 represents higher training intensity after the reconstruction, 2 represents the same intensity, 3 represents the poorer intensity and 4 represents the absence of training activity). There was a difference in the training intensity compared to the period prior to the surgery (p<0.05) meaning that the professional athletes train significantly more intensively than recreational athletes after the surgery (**Table 3**).

As for the level of sports activity, this study included the subjects on international, national, regional and recreational level as well as amateurs. F test showed statistically significant difference (p<0.05) in the KOOS questionnaire score between the amateurs and all other groups as well as a difference in life quality between the state level athletes and recreational athletes (**Graph 1**). Lysholm scale did not show any difference. The Sports activities subscale showed the difference between the amateurs and the state level athletes as well as be-

**Table 3**. Differences in the KOOS questionnaire score according to the type of sports activities and intensity of training

Tabela 3. Razlika u rezultatu KOOS upitnika prema tipu sportskih aktivnosti i intenzitetu treninga

Sport activity (professional/amateur athletes) Sportske aktivnosti (profesionalni sportisti/amateri)	t-test	p value p vrednost	
Intensity of training/Intenzitet treninga	2.78	0.005 (<0.05)	
KOOS	-1.86	0.06 (>0.05)	
Lysholm score/Lišolmov skor	-0.70	0.48(>0.05)	

Correlations/Korelacije		Spearman Rho Spearmanov Rho	p - value p - vrednost *>0.05
KOOS	Sports activity/Sportska aktivnost	0.102	0.16*
	Level of sports activity/Nivo sportske aktivnosti	0.083	0.26*
Lysholm sc	ore Sports activity/Sportska aktivnost	0.055	0.45*
Lisholmov s	skor Level of sports activity/Nivo sportske aktivnosti	0.086	0.24 *

**Table 4**. Correlation of the KOOS questionnaire score and the Lysholm score with type and level of sports activity *Tabela 4*. Korelacija rezultata KOOS upitnika i Lysholm skora sa tipom i nivoom sportske aktivnosti

tween the amateurs and the international level athletes (**Graph 2**). All other subscales as well as the Lysholm scale did not show any differences.

The examination of correlation between the quality of life and the type and level of sports activity as well as the correlation of the Lysholm score and the mentioned relations was not statistically significant in this study sample (**Table 4**).

#### **Discussion**

The main reason for the ACL reconstruction is to regain the ability of going in for sports activities at the same level without limitations, to return to daily activities as well as to prevent secondary degenerative changes [10] Sports activities have a positive effect on health of an individual indicating the importance of the level of sports activity and the participation in an organized sports training [11].

During the last few years, the measurements of the "health-related quality of life" are introduced into the overall outcome of orthopedic surgical procedures. These measurements provide the patient's perspective and serve as an addition to other measurements of the outcome of knee injuries and contribute to make a more complete picture of how an injury or an illness affects all spheres of life [12, 13], thus providing an opportunity to compare the outcome in the patients with different injuries or illnesses which affect the musculoskeletal system.

The male population prevails in this as well as in some other studies performed worldwide [14, 15]. This

can be contributed to the fact that men more often participate in professional sports as well as in contact sports where forces which are exerted to the joints are extremely strong. In the study done by Ott SM et al. [16], where the follow-up period was 5 years, (74 male and 77 female participants), women had a much higher Lysholm score. As opposed to that, other gender-related differences were not identified.

The quality of life evaluation was done by the KOOS questionnaire which was developed in the 1990s as an instrument for evaluating the patient's opinion about his/her knee and related problems. It consists of five subscales and the term "during the last week" is the time on which the participant has to focus while answering the questions [9]. In the study performed by Swirtun L.R and Renstro P. [17], the average follow-up was 5.6 years and women had lower score on the Sports activity subscale of the KOOS questionnaire than men while there were no significant differences on other subscales.

Participation in sports activities in the modern society is growing into a game on the global scale. In that social climate, sports is distinguished as a recreational activity which has the purpose to establish and preserve psychological and physical balance of an individual, and professional sports which starts at ever younger age and with an increasing number of trainings with its essential feature – providing evidence of the relativity of the final frontier of man's psychological and physical abilities [1]. The absence of difference in life quality related to the type of sports activity in our sample can be

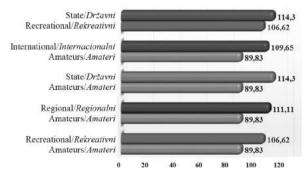

**Graph 1.** Differences in the KOOS questionnaire score according to the level of sports activity

Grafikon 1. Razlike u rezultatu KOOS upitnika prema nivou sportskih aktivnosti

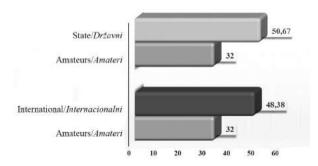

**Graph 2.** Differences on the subscale of sports activity in the KOOS questionnaire according to the level of sports activity

**Grafikon 2.** Razlike na supskali sportskih aktivnosti u KOOS upitniku prema nivou sportskih aktivnosti

explained by the performance of the same surgical technique (99% BTB) and the same and well-con-

ducted physical rehabilitation program.

One of the most important reasons of the ACL reconstruction is to enable the patient to regain his sports activity to the level prior to injury. A statistically significant difference in the KOOS questionnaire score was observed in this study between the amateurs and all other groups as well as differences in the life quality of state and recreational level athletes. The state level athletes had better life quality compared to the recreational athletes, and that can be explained by bigger muscle mass before the surgery, earlier diagnosis and reconstruction as well as the more intense rehabilitation program because state level athletes are supposed to get back to full activity as soon as possible. One more reason for these results could be that some recreational athletes ceased to train sports after the ACL reconstruction. The study done by Kostogiannis et al. [18] showed a statistically significant difference on Lysholm scale 15 years after the injury which was not the case in our one-year follow-up. In their study, the lower life quality score in the KOOS questionnaire was reported among the subjects who had injured their knee in sports involving contact than those subjects who had injured their knee in a sport without contact. Our study did not include the evaluation of life quality related to the type of sports but it may certainly be one of the aims of our future studies.

On the Sports activities subscale, the statistically significant difference (p<0.05) is between amateurs (AA=32) and international level athletes (AA=48.38), as well as between amateurs (AA=32) and state level athletes (50.67). In our sample, there was a high unevenness in the number of amateurs and athletes and that may produce these results. Regarding the fact that the Sports activity scale included the questions regarding the level of sports activity (How much time passed from surgery to sports activity? How intensive is your training now? Do you have problems with the operated leg during standing, running, etc.), there is a possibility that amateurs did not answer these questions or answered them inadequately, which may be one more reason for these results. International and state athletes showed satisfactory results on this subscale.

By going through different phases from the moment of injury to the moment of healing, which include the proper medical intervention and rehabilitation, an athlete goes through different emotional reactions. Emotions such as fear, anger or depression may cause an athlete to stop training as well as to develop chronic fatigue and muscle tension. All of that can affect the injury in terms of intensifying experience of pain and prolonging the recovery period [19]. The ability of athletes to cope with stress shows a result in recovery and advancement through the rehabilitation program [20]. Maladjusted psychological mechanisms may be harmful

and have negative effect on the athlete's ability to regain the level of sports activity and may also affect the quality of sports performances thus increasing the make for injury [21]

ing the risk of re-injury [21].

The difference in training intensity related to the preoperative period showed a statistically significant difference in our study sample. Professional athletes train significantly more intensively than recreational athletes after surgery. We believe that the information on the frequency of level of training is an important descriptor of the sample because it indicates the level of success of the ACL reconstruction and requires a follow-up because Arden et al. [22] have stated in their study that persons who regain their level of sports activity in the first 12 months cannot retain the same level during the later follow-up of seven and more years. Therefore, the 12-month period is considered to be too short for assessing the precise level of activity and the quality of life.

The anterior cruciate ligament reconstruction is a successful surgical procedure with rare complications, which enables patients to return to their daily and work activities more quickly, lowers the overall expenses and shortens the time of healing [23, 24]. The general goal is to restore the biomechanics of the knee, allow activities that were possible prior to the injury and optimize the quality of life related to health [25]. No statistically significant correlation was found between the quality of life and the Lysholm score with the type and level of sports activity in our 1-year follow-up. As far as we know, other authors have not examined the existence of correlations.

Having had access to the current world literature, we can conclude that future studies should be conducted for five or more years and expand the sample which will provide an insight into the possible existence of differences in the quality of life as well as the difference in the quality of life related to whether the subjects injured their knee in a sport with contact or in a sport without contact, or related to a period of returning to competition after the ACL reconstruction which may be one more reason for further follow-up. One-year follow-up is considered to be too short for the precise evaluation of quality of life.

# Conclusion

By analyzing the data we collected in this research, we have found that the quality of life a year after the reconstruction does not differ regarding the gender and the type of sports activity. Different level of sports activity affects the quality of life. There is a difference between training intensity before and after the surgery – professional athletes train much more intensively after surgery than recreational athletes. The examination of correlation of quality of life and the Lysholm score with type and level of sports activity is not statistically significant in our sample.

#### References

- 1. Mitrović M. Psihološke reakcije sportista na operaciju prednjeg ukrštenog ligamenta kolena [diplomski rad]. Novi Sad: Filozofski fakultet; 2005.
- 2. Ristić V, Ninković S, Harhaji V, Stanković M, Savić D, Milankov M. Reconstruction of anterior cruciate ligament by using two different techniques. Med Pregl. 2010;63:845-50.
- 3. Ristic V, Ninković Š, Harhaji V, Milankov M. Analiza uzroka povređivanja prednjeg ukštenog ligamenta kolena. Med Pregl. 2010;63:541-5.
- 4. Ninković S, Milicić A, Savić D, Stanković M, Radić S, Milankov M. Correlation between radiological and clinical findings after anterior cruciate ligament reconstruction. Med Pregl. 2006;59:421-5.
- 5. Griffin LY, Agel J, Albohm MJ, Arendt EA, Dick RW, Garrett WE, et al. Noncontact anterior cruciate ligament injuries: risk factors and prevention strategies. J Am Acad Orthop Surg. 2000;8:141-50
- 6. The WHOQOL Group. Development of the World Health Organization WHOQOL-Bref quality of life assessment. Physhol Med. 1998;28:551-8.
- 7. Spilker B. Quality of life trials. In: Guide to clinical trials. New York: Raven Press; 1991. p. 370-8.
- 8. Stewart A. Conceptual and methodologic issues in defining quality of life: state of the atr. Prog Cardiovasc Nurs. 1992;7:3-11.
- 9. Rodriguez Merchan EC. Knee instruments and rating scales designed to measure outcomes. J Orthop Traumatol. 2012:13:1-6.
- 10. Franke K. Clinical experience in 130 cruciate ligament reconstructions. Orthop Clin North Am. 1970;7:101-2.
- 11. Lorge M, Mraković S, Hraski M. Quality of life factors for young athletes. Croatian journal of education. 2012;359-85.
- 12. Sullivan M, Karlsson J. The Swedish SF-36 Health Survey III. Evaluation of criterion-based validity: results from normative population. J Clin Epidemio. 1998;51:1105-13.
- 13. Paradowski PT, Bergman S, Sunden-Lundius A, Lohmander LS, Roos EM. Knee complaints vary with age and gender in the adult population: population-based reference data for the knee injury and osteoarthritis outcome score (KOOS). BMC Musculoskelet Disord. 2006;7:38.

Rad je primljen 8. XII 2014. Recenziran 14. I 2015. Prihvaćen za štampu 22. I 2015. BIBLID.0025-8105:(2015):LXVIII:3-4:116-121.

- 14. Salavati M, Akhbari B, Mohammadi F, Mazaheri M, Khorrami M. Knee injury and osteoarthritis outcome score (KOOS); reliability and validity in competitive athletes after anterior cruciate ligament reconstruction. Osteoatrhritis Cartilage. 2011;19(4):406-10.
- 15. Buzzi R, Aglietti P. Lateral Collateral Ligament Reconstruction Using a Semitendinosus Graft. Knee Surg Sport Traumatol Arthros. 2004;12:36-42.
- 16. Ott SM, Ireland MR, Ballantyne BT, Willson JD, McClay, Davis IS. Comparison of outcome between males and females after anterior cruciate ligament reconstruction. Knee Surg Sports Traumatolo Arthros. 2003;11(2):75-80.
- 17. Swirtun LR, Renstron P. Factors affecting outcome after anterior cruciate ligament injury: a prospective study wizh a six-year follow-up. Scand J Med Sci Sports. 2008;18:318-24.
- 18. Kostogiannis I, Ageberg E, Neuman P, Dahlberg L, Friden T, Roos H. Activity level and subjective knee function 15 years after anterior cruciate ligament injury: a prospective, longitudinal study of nonreconstructed patients. Am J Sports Med. 2007;35:1135-43.
- 19. Quackenbush N, Crossman J. Injured athletes: a study of emotional responses. J Sport Behav. 1994;17:178.
- 20. Crossman J. Psychological rehabilitation from sports injuries. Sports Med. 1997;23:333-9.
- 21. Williams JM. Applied sport psychology: personal growth to peak performance. 5th ed. North Ryde, New South Wales, Australia: McGraw-Hill; 2006.
- 22. Ardern CL, Webster KE, Taylor NF, Feller JA. Return to sport flowing anterior cruciate ligament reconstruction surgery: a systematic review and meta-analysis of the state of play. Am J Sports Med. 2011;45(7):596-606.
- 23. Ristić V, Maljanović M, Harhaji V, Milankov M. Infekcije posle rekonstrukcija prednjeg ukrštenog ligamenta. Med Pregl. 2014;67(1-2):11-5.
- 24. Milankov M, Miličić A, Savić D, Stanković M, Ninković S, Matijević R, et al. Revision anterior cruciate ligament reconstruction due to knee instability. Med Pregl. 2007;60:587-92.
- 25. Ardern CL, Webster KE, Taylor NF, Feller JA. Return to sport following anterior cruciate ligament reconstruction surgery: a systematic review and meta-analysis of the state of play. Br J Sports Med. 2011;45(7):596-606.

Institute of Public Health of Vojvodina, Novi Sad<sup>1</sup> University of Novi Sad, Faculty of Medicine<sup>2</sup> Clinical Center of Vojvodina, Novi Sad Clinic of Infectious Disease<sup>3</sup>

Professional article *Stručni članak* UDK 616.988:595.771]-036.22 i 616.988:595.771]-07/-08 DOI: 10.2298/MPNS1504122H

#### CHIKUNGUNYA – A SERIOUS THREAT FOR PUBLIC HEALTH

ČIKUNGUNIJA VIRUS – OZBILJNA PRETNJA ZA JAVNO ZDRAVLJE

# Ivana B. HRNJAKOVIĆ CVJETKOVIĆ<sup>1,2</sup>, Dejan CVJETKOVIĆ<sup>2,3</sup>, Aleksandra PATIĆ<sup>1,2</sup>, Nataša NIKOLIĆ<sup>1,2</sup>, Sandra STEFAN MIKIĆ<sup>2,3</sup> and Vesna MILOŠEVIĆ<sup>1,2</sup>

#### Summary

**Introduction**. Chikungunya is a contagious disease caused by Chikungunya virus, an arbovirus from the *Togaviridae* family. This infection is mostly spread by mosquitoes from the genus Aedes, especially Aedes albopictus, which have spread from Asia to America and Europe including some countries surrounding Serbia. Epidemiologic Features. The outbreak of epidemics has been reported in Philippines, Sumatra, Java, Indonesia, West Africa region (from Senegal to Cameroon), Congo, Nigeria, Angola, Uganda, Guinea, Malawi, Central African Republic, Burundi, South Africa and India. At the beginning of the 21st century, large outbreaks were recorded on the island of Réunion. During 2006, 1.400.000 cases of chikungunya infection were recorded in India. Local transmission of infection in continental Europe was reported from Northeast Italy (254 suspected and 78 laboratory confirmed cases in Emilia-Romagna region) and France (two cases in 2010). From December 2013 to June 2014, 5.294 confirmed cases and more than 180.000 suspected cases of chikungunya were reported in the Caribbean. Clinical Findings. The disease presents suddenly with fever, rush and arthralgia. In general, chikungunya is a mild self - limited disease. Less often, it may be presented with signs of meningoencephalitis or fulminant hepatitis, sometimes with fatal outcome. Conclusion. Fast developing international traffic and booming tourism as well as the vector spreading from its homeland make chikungunya a real threat to our country.

**Key words:** Chikungunya Fever; Chikungunya virus; Serbia; Signs and Symptoms; Diagnosis; Epidemiology; Risk Factors; Public Health; Aedes

### Introduction

Chikungunya is a disease of viral origin, and until recently it has been geographically connected with tropical areas of Africa, Southeast Asia and

## Acknowledgment:

The article was written within the projects TR31084 and TR43007 financed by the Ministry of Education and Science of the Republic of Serbia and the project 114-451-2142/2001-01 (2011-2014) of the Secretariat for Science and Technological Development of the Autonomous Province of Vojvodina.

#### Sažetak

Uvod. Čikungunija je zarazna bolest izazvana arbovirusom čikungunija iz porodice *Togaviridae*. U širenju infekcije presudna je uloga vektora komarca Aedes albopictus koji se iz postojbine Azije proširio i na Ameriku i Evropu, uključujući i zemlje u našem okruženju. Epidemiološke karakteristike. Epidemijska pojava bolesti registrovana je na Filipinima, Sumatri, Javi, Timoru, u Indoneziji, Zapadnoj Africi od Senegala do Kameruna, Kongu, Nigeriji, Angoli, Ugandi, Gvineji, Malaviju, Centralnoj Afričkoj Republici, Burundiju, Južnoj Africi i Indiji. Početkom 21. veka registrovane su velike epidemije na ostrvu Reinion (Le Réunion). U Indiji je registrovano 1 400 000 slučajeva čikungunije tokom 2006. godine. U nekoliko evropskih zemalja registrovani su importovani slučajevi ovoga oboljenja. U severoistočnoj Italiji u oblasti Emilija-Romanja registrovana je prva epidemija u umerenom klimatskom pojasu sa 254 suspektna i 78 laboratorijski potvrđenih slučajeva. Dva slučaja lokalne transmisije registrovana su i u Francuskoj 2010. godine. Od decembra 2013. do juna 2014. godine, 5 294 potvrđena slučaja i 180 000 verovatnih slučajeva čikungunje registrovano je na Karibima. Klinički nalazi. Bolest se klinički manifestuje akutnim početkom s groznicom, osipom po koži i artralgijama. Generalno, čikungunja je blaga bolest koja prolazi sama, bez komplikacija. Registrovani su i slučajevi meningoencefalitisa i fulminantnog hepatitisa. Smrtni ishod je redak. Zaključak. Sve intenzivniji saobraćaj i razvoj turizma, uz širenje vektora iz njegove postojbine, čine ovu bolest realnom pretnjom i za našu zemlju.

**Ključne reči:** Čikungunija groznica; Čikungunija virus; Srbija; Znaci i simptomi; Dijagnoza; Epidemiologija; Faktori rizika; Javno zdravlje; Komarac Aedes albopictus

the region of the Indian Ocean [1]. Chikungunya presents with an abrupt onset, fever, skin rash and heavy arthralgia. The term originates from the word which in Swahili and Maconde language means "the one that is folded". Chikungunya has become the subject of increased interest at the beginning of the 21st century due to a number of large outbreaks with a lot of severe clinical forms of disease in India and on the islands in the Indian Ocean. Until recently, there were no outbreaks of chikungunya in Europe and America. However, an outbreak of chikungunya in Northeast Italy, expansion of

#### Abbreviations

RT-PCR – Real-time polymerase chain reaction ELISA – enzyme linked immunosorbent assay

IgM - immunoglobulin class M
IgG - immunoglobulin class G
MRC-5 - human lung fibroblast cell cuture

DNK – deoxyribonucleic acid

ECDC – European Centre for Disease Prevention and Control

USA - United States of America

chikungunya virus infection in the Caribbean and in South America in addition to fast international transportation and developed tourism requires from the Serbian health professionals to be aware of the possibility of professional exposure to chikungunya virus [2, 3]. Chikungunya virus is an arbovirus, a member of the Alphavirus genus in the family Togaviridae, 60-70 nm in diameter, with icosahedral symmetry and single-stranded ribonucleic acid - positive genome of 11 - 12 kilobases. Nucleocapsid is enveloped by phospholipid layer with glycoprotein antigens E1 and E2 inserted onto this layer. Those glycoproteins play a role in virus adsorption to the cell membrane receptor; they are responsible for the production of neutralizing antibodies. According to antigenic structure, genus Alphavirus can be divided into 7 serocomplexes. Chikungunya virus belongs to antigenic complex IV (Semliki Forest complex). The virus was discovered in a serum sample of a patient in Tanzania in 1953. Since then, two viral lines have been registered: Central-South-East-African line and West-African line including Asian genotype [4].

## **Epidemiologic Features**

The primates are the natural reservoir of chikungunya virus. The Aedes mosquitoes transmit this virus to humans. The Aedes aegypti and the Aedes albopictus are the vectors of infection in Africa and Asia [5, 6]. It is believed that the *Aedes albopictus* is transmitted from Asia to other continents by importing used tires contaminated with mosquito eggs. Due to remarkable adaptability to urban life conditions, the *Aedes albopictus* has settled Belgium, Bosnia, Croatia, France, Greece, the Netherlands, Spain, Switzerland as well as Central America, Brazil and the United States of America (USA) [7]. In addition to mutations in viral genome, which increase contagiousness of virus for Aedes albopictus, vector expansion represents main factors that contribute to spreading this virus worldwide [8]

In geographic areas where the reservoirs and the vectors are widely distributed and human population possesses protective immunity to a high degree, sporadic cases and small outbreaks occur. Massive outbreaks occur in population with no protective immunity. Epidemic appearance of disease was reported in the Philippines, Sumatra, Java, Timor, Indonesia, West Africa from Senegal to Cameroon, Congo, Nigeria, Angola, Uganda, Guinea, Malawi,

Central African Republic, Burundi, South Africa and India [9]. More than 1.400.000 cases of chikungunya virus infection were recorded in India in 2006 [10]. Reunion, an island in the Indian ocean, was hit by a chikungunya outbreak in 2005; the estimated incidence of 40.000 cases per week was reached there in 2006 [11].

In the first decade of the 21st century, imported cases of chikungunya among passengers arriving from areas with a high incidence of chikungunya virus infection were reported in Europe and the USA. The appearance of imported cases in areas where the vectors are maintained concomitantly with the presence of specific climate features of environment creates the conditions for the occurrence of local autochthonous cases [12]. The first outbreak with autochthonous cases in Europe was recorded in Northeast Italy, Emilia-Romagna region, in July 2007 with a total of 254 suspected and 78 laboratory confirmed chikungunya cases [13]. Two autochthonous cases of chikungunya infection were recorded in southeastern part of France in 2010 [14]. The first autochthonous viral transmission in America was recorded on December 6, 2013, when two cases of chikungunya infection were confirmed in laboratory on Saint Martin island (located in the Caribbean). In the next few months, chikungunya infection spread across the majority of Caribbean islands and South America. More than 100.000 probable cases and 4.182 confirmed cases of disease were reported in June 2014 [15]. Experts from the European Center of Control and Prevention of Diseases have estimated that there is a considerable risk of disease spreading across the continental America where the Aedes aegypti is endemic, as well as to European continent where the Aedes albopictus exists and to the island of Madeira where there is a high risk to get infected by chikunguya virus. Two factors which contribute to virus spreading on the island of Madeira are the native presence of vector and appropriate climate features for its growth [3]. Is it a repetition of epidemiologic scenario already seen during the expansion of the West Nile virus that has been only an exotic member of arboviruses for a long time which has subsequently spread and become endemic in America and Europe provoking several outbreaks, two of which occurred in Serbia in 2012 and 2013 [16].

# **Clinical Findings**

Incubation period ranges from 1 to 12 days (2-4 days on average). Asymptomatic infection may occur, but its incidence is still unknown. Clinically manifested disease begins abruptly with fever, headache, back pains, myalgia and arthralgia. The most common sites of pains are ankles, wrists and interphalangeal joints of hand; big joints may be involved less often. Skin rash is present in half of the cases. In adults, rash may be maculopapular, pruriginous and most dense on the thorax. In children, rash most often has bullous presentation, followed by

crusting. Facial edema may appear as well as localized petechiae and gingival hemorrhages [17, 18]. The analysis of 504 patients in the outbreak on Reunion island showed that fever and arthralgias were present in all of them, as well as headache (70%), myalgia (60%) and rash (39%). In the outbreak in Malaysia in 1998, all of 51 patients were febrile, a half of them manifested rash, myalgia, headache and back pains, 78% of patients presented with small joint arthralgias, whereas 18% had large joint arthralgias. The patients' complaints resolved within 7–10 days except rigidity and arthralgias, which lasted for a longer period of time [19]. The main characteristic of chikungunya is the presence of recurrent arthralgia and arthritis, which persist in 73–80% of cases with serologic confirmation of disease. In one-third of cases the duration of arthralgia/arthritis is 4 months, whereas in 10% of cases it lasts from 3 to 5 years. Pathogenesis of joint manifestations is unclear. Radiographs of affected joints are normal, while biologic inflammatory markers are normal or show moderately elevated values [20].

Chikungunya is most often associated with favorable prognosis quoad vitam. During the outbreak of chikungunya on Reunion islands, 3.9% of patients were admitted to hospital [21]. Meningoencephalitis cases from this outbreak confirm neurotropism of chikungunya virus. Those cases were recorded in the outbreak of chikungunya on Reunion islands at a rate of 1.7/1000 cases of chikungunya [21].

Infection of pregnant women is possible during the whole pregnancy. Transmission of infection during the first trimester of pregnancy may be ended by miscarriage. Viral transmission from the mother to her fetus usually occurs through maternal viremia during the delivery. Transplacental and perinatal transmission of infection was first described in relation to the outbreak on Reunion island. In 159 pregnant women with clinically manifested disease, etiology was confirmed by serologic testing or real-time polymerase chain reaction (RT-PCR). Out of 35 pregnant women who were ill at the time of delivery, 30 gave birth to an infected child. The disease in pregnant women is not more severe than in non-pregnant ones. Neonatal chikungunya is severe disease and clinically resembles neonatal dengue virus infection [9]. So far there has been no prospective study to examine the risk for embryopathies, fetopathies and late sequelae in infected children.

# **Laboratory Diagnosis**

RT-PCR with reversal transcription performed on serum sample of patient is suitable to make the diagnosis early (the first week of disease) [3]. Among serologic tests, hemagglutination inhibition reaction, complement fixation test, fluorescent antibody test and enzyme linked immunosorbent assay (ELISA) could be applied. Immunoglobulin M (IgM) chikungunya antibodies can be proved as early as on the second day of disease and persist for 3 months. In all imported cases, IgM and IgG

chikungunya antibodies were proved after the 5th day since the onset of disease [22]. IgM antibodies persist for a number of years. Evaluation of serological results should not ignore cross-reactivity to dengue virus and o'nyong-nyong virus. The diagnosis can also be made either by virus isolation on suitable cell cultures or in mice. Cell cultures of mammals are suitable. The virus may be isolated by intracerebral inoculation into baby mice [4].

# **Immunity and Vaccination**

After recovering from natural chikungunya virus infection, humans acquire solid immunity. There is no commercial vaccine for humans. However, studies on live vaccine developed in United States Army Medical Research Institute of Infectious Diseases were conducted until 2000; as vaccinia virus, the "15561" virus isolated in a Thai patient and then attenuated by serial passages in MRC-5 cells was used. Since the 1970s, the investigational efforts on developing inactivated vaccine have been made. Inactivated by formaldehyde and tested on volunteers, this dead vaccine has been shown as efficient and safe [23]. In an experimental work with mice, a solid humoral and cellular immune response has been achieved by use of a deoxyribonucleic acid (DNA) vaccine. In order to get this vaccine, gene sequences encoding capsid and envelope glycoprotein E1 and E2 have been used [24].

## **Prevention**

Vector control and individual protection from mosquitoes in the absence of active immunization represent major measures for prevention of chikungunya infection. A network of research laboratories capable of prompt diagnosing of arbovirus infections should be developed worldwide wherever *Aedes albopictus* exists in order to control chikungunya.

## **Treatment**

Treatment of chikungunya is symptomatic. Bed rest, rehydratation and analgesics (among which ibuprofen, naproxen or acetaminophen are recommended) are needed. Acetylsalicylic acid should be avoided. Combination of alpha-interferon and ribavirin appears to have synergistic effect [25]. Chloroquine has successfully helped with chronic arthralgia caused by chikungunya virus, but has not been useful for acute arthralgia [4].

# Conclusion

Considering expansion of chikungunya virus in the Caribbean and in South America, growing transportation, commercial and touristic connections of Serbian population and the presence of vector in the surrounding countries alerts to potential risk of chikungunya appearance in our country. Serbian health professionals must be educated on this arbovirus infection and its significance for public health. In addition, it may be useful to design programs for monitoring the vector and virus activities, on the basis of which a program of disease control and prevention should be created. This would be a multidisciplinary task for physicians, veterinarians, biologists and entomologists.

#### References

- 1. Brooks GF, Carroll KC, Butel JS, Morse SA, Mietzner TA. Jawetz Melnick Adelberg's. Medical Microbiology. 26th ed. New York: McGraw-Hill Lange; 2013.
- 2. Angelini R, Finarelli AC, Angelini P, Po C, Petropulacos K, Silvi G, et al. Chikungunya in north-eastern Italy: a summing up of the outbreak. Euro Surveill. 2007;12(47):pii=3313. Available from: http://www.eurosurveillance.org/ViewArticle.aspx?ArticleId=3313
- 3. European Centre for Disease Prevention and Control (ECDC). Rapid Risk Assessment. Chikungunya outbreak in Caribbean region, 25 June 2014. [Internet]. Stockholm: ECDC; 2014. Available from: http://ecdc.europa.eu/en/publications/Publications/chikungunya-caribbean-june-2014-risk-assessment.pdf
- 4. Burt FJ, Rolph MS, Rulli NE, Mahalingam S, Heise MT. Chikungunya: a remering virus. Lancet. 2012;379(9816):662-71.
- 5. Paupy C, Kassa Kassa F, Caron M, Nkoghe' D, Leroy EM. A chikungunya outbreak associated with the vector aedes albopictus in remote villages of Gabon. Vector Borne Zoonotic Dis. 2012;12(2):167-9.
- 6. Kumar NP, Sabesan S, Krishnamoorthy K, Jambulingam P. Detection of Chikungunya virus in wild populations of aedes albopictus in Kerala State, India. Vector-Borne Zoonoic Dis. 2012;12 (10):907-11.
- Depoortere E, Coulombier D, ECDC Chikungunya risk assessment group. Chikungunya risk assessment for Europe: recommendations for action. Euro Surveill. 2006;11(5):E06011.2.
- 8. Higgs S. Chikungunya virus: a major emerging threat. Vector Borne Zoonotic Dis. 2014;14(8):535-6.
- 9. Pialoux G, Gaüzere BA, Jaureguiberry S, Strobel M. Chikungunya, an epidemic arbovirosis. Lancet Infect Dis. 2007;7:319-27.
- 10. Ravi V. Re-emergence of cikungunya virus in India. Indian J Med Microbiol. 2006;24:83-4.
- 11. Cordel H, the Investigation Group. Chikungunya outbreak on Réunion: update. Euro Surveill. 2006;11(3):E060302.3.
- 12. Noël H, Rizzo C. Spread of chikungunya from the Caribbean to mainland Central and South America: a greater risk of spillover in Europe? Euro Surveill. 2014;19(28):20855.
- 13. Charrel RN, De Lamballerie X, Raoult D. Seasonality of mosquitoes and chikungunya in Italy. Lancet Infect Dis 2008; 8(1):5-6.

Rad je primljen 3. X 2014. Recenziran 26. XI 2014. Prihvaćen za štampu 5. XII 2014. BIBLID.0025-8105:(2015):LXVIII:3-4:122-125.

- 14. Gould EA, Gallian P, De Lamballerie X, Charrel RN. First cases of autochthonous dengue fever and chikungunya fever in France: from bad dream to reality! Clin Microbiol Infect. 2010;16(12):1702-4.
- 15. European Centre for Disease Prevention and Control. Epidemiological update: autochthonous cases of chikungunya fever in the Caribbean region and South America [Internet]. Available from: http://www.ecdc.europa.eu/en/press/news/\_layouts/forms/News\_DispForm.aspx?List=8db7286c-fe2d-476c-9133-18ff4cblb568&ID=1018).
- 16. Popović N, Milošević B, Urošević A, Poluga J, Lavadinović L, Nedeljković J, et al. Outbreak of West Nile virus infection among humans in Serbia, August to October 2012. Euro Surveill. 2013;18(43):pii=20613.
- 17. Lam SK, Chua KB, Hooi PS. Chikungunya infection an emerging disease in Malaysia. Southeast Asian J Trop Med Public Health. 2001;32:447-51.
- 18. Fourie ED, Morrison JG. Rheumatoid arthritic syndrome after chikungunya fever. S Afr Med J. 1979;56:130-2.
- 19. Brighton SW, Prozesky OW, de la Harpe AL. Chikungunya virus infecton. A retrospective study of 107 cases. S Afr Med J. 1983:63:313-5.
- 20. Kennedy AC, Fleming J, Solomon L. Chikungunya viral arthropathy: a clinical description. J Rheumatol. 1980;7:231-6.
- 21. Paquet C, Quatresous I, Solet JL, Sissoko D, Renault P, Pierre V, et al. Chikungunya outbreak in Réunion: epidemiology and surveillance, 2005 to early January 2006. Euro Surveill. 2006;11(2):E060202.3.
- 22. Panning M, Grywna K, van Esbroeck M, Emmerich P, Drosten C. Chikungunya fever in travelers returning to Europe from the Indian Ocean Region, 2006. Emerg Infect Dis. 2008; 14:416-22.
- 23. Weaver SC, Osorio JE, Livengood JA, Chen R, Stinchcomb DT. Chikungunya virus and prospects for a vaccine. Expert Rev Vaccines. 2012;11(9):1087-101.
- 24. Muthumani K, Lankaraman KM, Laddy DJ, Sundaram SG, Chung CW, et al. Immunogenicity of novelconsensus-based DNA vaccines against Chikungunya virus Vaccine 2008;26:5128-34.
- 25. Briolant S, Garin D, Scaramizzino N, Jouan A, Crance JM. In vitro inhibition of Chikungunya and Semliki Forest viruses replication by antiviral compounds synergistic effect of interferonalpha and ribavirin combination. Antiviral Res. 2004;61:111-7.

# PRIKAZI SLUČAJEVA CASE REPORTS

Faculty of Medicine, Institute of Pathology, Skopje, Macedonia<sup>1</sup> University Clinic of Orthopedic Surgery, Skopje<sup>2</sup> Clinic for Surgery "St. Naum Ohridski", Skopje, Department of Radiology<sup>3</sup> Faculty of Medicine, Institute of Anatomy, Skopje<sup>4</sup> PHO Clinical Hospital – Tetovo, Tetovo, Department of Pathology<sup>5</sup>

Case report

Prikaz slučaja

UDK 616.718.7/.8-006.3-06

DOI: 10.2298/MPNS1504127J

# FROM ANEURYSMAL BONE CYST TO TELANGIECTATIC OSTEOSARCOMA WITH METASTASIS IN INGUINAL LYMPH NODES – CASE REPORT

OD ANEURIZMALNE KOŠTANE CISTE DO TELANGIEKTATIČNOG OSTEOSARKOMA SA METASTAZOM U INGVINALNIM LIMFNIM ČVOROVIMA – PRIKAZ SLUČAJA

# Vesna JANEVSKA<sup>1</sup>, Liljana SPASEVSKA<sup>1</sup>, Milan SAMARDZISKI<sup>2</sup>, Violeta NIKODINOVSKA<sup>3</sup>, Julija ZHIVADINOVIK<sup>4</sup> and Elizabeta TRAJKOVSKA<sup>5</sup>

#### Summary

Introduction. Aneurysmal bone cyst is a benign bone lesion composed of blood filled cystic cavities lined by fibrous septa. Its malignant transformation of is a rare event. Case report. We report a case of a lesion in the second metatarsal bone in a 29-year-old male, presented as a slight swelling of the right foot. After the curettage had been done, the diagnosis of aneurysmal bone cyst was made but the recurrence occurred 4 years later. The biopsy of the recurrent tumor showed compact neoplastic tissue consistent with diagnosis of giant cell tumor with malignancy. The malignant component was recognized as a high grade sarcoma with osteoid production. A tumor mass with the whole II metatarsal bone was extirpated and a resected part of fibula was transplanted. A year later, another recurrence occurred, an amputation was performed and a teleangiectatic osteosarcoma with ingvinal lymph nodes metastases was diagnosed. No other tumor mass was confirmed, either clinically or by imaging techniques at the time of his third operation. He died 4 months later with multiple pulmonary metastases. Conclusion. We emphasize the importance of team work in order to achieve the accurate diagnosis, highlighting careful radiological examinations, good sampling and awareness of unusual cases in bone tumor pathology.

**Key words:** Bone Cysts, Aneurysmal; Osteosarcoma; Neoplasm Metastasis; Lymph Nodes; Adult; Giant Cell Tumors; Metatarsal Bones; Diagnosis

#### Introduction

Aneurysmal bone cyst (ABC) is a benign bone lesion composed of blood filled cystic cavities lined by fibrous septa. The septa are composed of mesenchymal tissue containing fibroblasts, multinucleated giant cells and osteoid or immature trabeculae of reactive

#### Sažetak

Uvod. Aneurizmalna koštana cista je benigna lezija sastavljena od cističnih šupljina razdvojenih fibroznim pregradama. Veoma je retka njena maligna transformacija. Prikaz slučaja. Prikazujemo slučaj lezije u drugoj metatarzalnoj kosti kod muškarca starog 29 godina u vidu blagog otoka na desnom stopalu. Posle urađene kiretaže, postavljena je dijaganoza aneurizmalne koštane ciste i recidiv se javio četiri godine kasnije. Biopsija recidivnog tumora je pokazala kompaktno neoplastično tkivo koje odgovara dijagnozi tumora džinovskih ćelija sa malignitetom. Maligna komponenta je prepoznata kao sarkom visokog stepena sa stvaranjem osteoida. Tumorska masa sa celom drugom metatarzalnom kosti je izvađena i deo fibule je transplantiran. Godinu dana kasnije, došlo je do još jednog recidiva, izvedena je amputacija i dijagnostikovan je telangiektatični osteosarkom sa metastazama u ingvinalnim limfnim čvorovima. Tokom treće operacije, nije potvrđena neka druga tumorska masa, bilo klinički bilo nekim tehnikama snimanja. Pacijent je preminuo četiri meseca kasnije sa multiplim metastazama u plućima. Zaključak. Naglašen je značaj timskog rada u cilju dobijanja tačne dijagnoze, važnost pažljivog radiološkog pregleda, pravilnog uzimanja uzorka i saznanja o postojanju neuobičajenih slučajeva tumora kostiju.

Ključne reči: Aneurizmalna koštana cista; Osteosarkom; Metastaze; Limfni čvorovi; Odrasli; Tumori gigantskih ćelija; Metaatarzalne kosti; Dijagnoza

bone. It may be a primary or secondary lesion developing into other benign and malignant tumors [1–3].

Malignant transformation of ABC is a rare event and has been described as a result of previous treatment, more often radiation than curettage. Malignant tumors developed from ABC are recognized as malignant fibrous histiocytoma or osteosarcoma [4–6].

#### Abbreviations

ABC – aneurysmal bone cyst GCT – giant cell tumor

COSS - Cooperative Osteosarcoma Study Group

Metastatic dissemination in osteosarcoma occurs haematogenously, though the regional lymph node involvement is rarely reported [7].

We present a patient with aneurysmal bone cyst of foot who developed a telangiectatic osteosarcoma with metastases in the inguinal lymph nodes four years later.

# **Case Report**

A 29-year-old male was admitted to the hospital because of the pain lasting for a few months and a slight swelling of his right foot. Radiography showed a lytic lesion with benign radiographic characteristics in the proximal part of the second metatarsal bone. The differential diagnosis, based on radiographic examination, was giant cell tumor (GCT) or aneurysmal bone cyst (Figure 1). Curettage was performed and the histological analysis confirmed aneurysmal bone cyst (Figure 2).

aneurysmal bone cyst (**Figure 2**).

Four years later in October 2008, the patient was admitted to the same hospital because of a local recurrence manifested as a large swelling of the foot, followed by severe pain during walking. Imaging studies showed a lytic lesion that expanded the bone and destroyed the cortex (**Figure 3**).

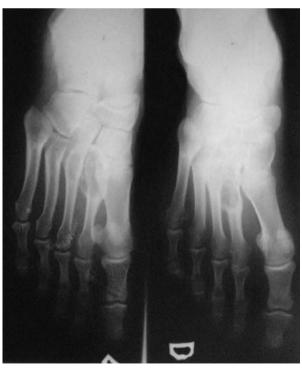

**Figure 1**. Lytic lesion with benign radiographic characteristics consistent with ABC

Slika 1. Litična lezija sa benignim radiografskim karakteristikama koje odgovaraju aneurizmalnoj koštanoj cisti

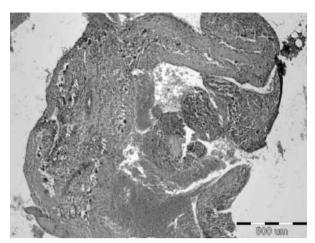

**Figure 2.** Microphotograph of ABC (H.E. 10 x 10) *Slika 2.* Mikrofotografija aneurizmalne koštane ciste (H.E. 10 x 10)

After a needle biopsy had been performed and malignant cytology confirmed, a surgical intervention was done. A tumor mass with the whole II metatarsal bone was extirpated and a resected part of fibula was transplanted (**Figure 4**). The microscopic analysis confirmed giant cell tumor with malignancy (**Figure 5**).

The patient refused any other therapy except surgery and was disease-free till 2009.

Recurrent tumor mass was found in October 2009, affecting the first and third metatarsal bone as well. An inguinal lymph node enlargement was present at the same side. The amputation and lymphadenectomy were performed and the histological examina-

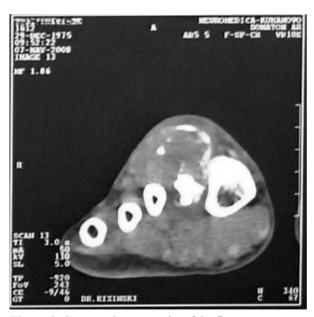

**Figure 3.** Computed tomography of the first recurrence; a lytic lesion that expanded the bone and destroyed the cortex *Slika 3. Kompjuterizovana tomografija prvog recidiva; litična lezija koja je uvećala kost i uništila korteks* 

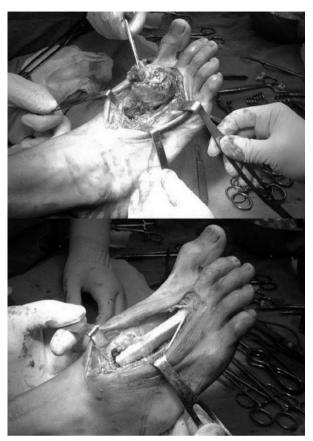

**Figure 4.** a) Extirpation of the tumor b) fibula transplant *Slika 4.* a) Ekstirpacija tumora, b) transplantacija dela fibule

tion confirmed telangiectatic osteosarcoma with lymph node metastases (**Figure 6**).

No other tumor mass was confirmed, either clinically or by imaging techniques at the time of his third operation. He died 4 months later with multiple pulmonary metastases. Autopsy was not performed.

# Histological Examination

Tissue samples were taken from the operative material, fixed in formalin and cut in 5 microns thin sections for routine light microscopy.

## Pathologic Findings

The first operation: The curettage material was composed of numerous bone and soft tissue fragments, with different shapes merged in coagulated blood.

Microscopically, the tumor tissue was composed of multiple fibrous septa containing capillary vessels, fibroblasts, myofibroblasts, giant cells, some hemosiderin loaded macrophages, osteoblasts and osteoid. They enclosed the vascular spaces filled with blood

They enclosed the vascular spaces filled with blood.

The second operation: The operative material was composed of 10 tissue fragments (cut by the surgeon), which were recognized as parts of metatarsal bone measuring 9x4x3.7 cm and meaty tumor tis-

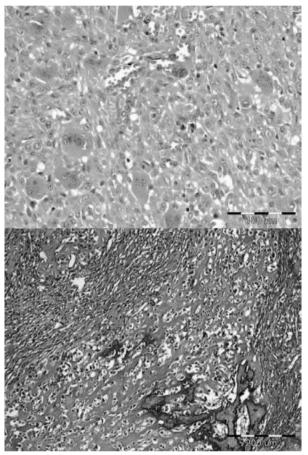

**Figure 5.** a) Areas with morphological features of GCT (H.E 10 x 20), b) Malignancy in GCT (the same tumor) with morphological features of osteosarcoma (H.E. 10 x 10) **Slika 5.** a) Površine sa morfološkim odlikama tumora džinovskih ćelija (H.E 10 x 20), b) Malignitet u istom tumoru sa morfološkim odlikama osteosarkoma (H.E 10 x 10)

sue having reddish-gray color, firm consistency merged with soft yellow areas and areas of hemorrhage.

Microscopically the tumor tissue contained 2 different components. The first was recognized as GCT and the second as a high grade sarcoma with osteoid production. The first type of tissue was composed of round and elongated mononuclear cells mixed with multinuclear osteoclast-like giant cells. The nuclei of mononuclear and giant cells were identical. Cytological and nuclear atypia were mild and there were no atypical mitoses, although some mitotic activity was present. Spindle cell rich areas with fascicular and storiform pattern and areas of hemorrhage were also found, but no cystic spaces or any other certain morphological signs of preexisting ABC was found. The second type of tissue, juxtaposed to GTC, was recognized as a malignant neoplasm with the characteristics of osteosarcoma with areas of heavy deposition of osteoid. There were some giant cells in the sarcomatous stroma.

The third operation: The amputated right lower extremity had a large tumor mass at the dorsal site

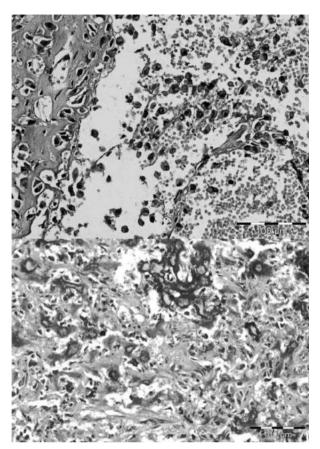

**Figure 6.** a) Typical morphology of telangiectacic osteosarcoma in the second recurrence (H.E. 10 x 20) b) lymph node metastasis (H.E. 10 x 20)

Slika 6. a) Tipična morfologija teleangiektatičnog osteosarkoma u drugom recidivu (H.E10 x 20), b) metastaza u limfnom čvoru (H.E 10 x 20)

of the foot measuring 18 x 10 cm. There were 3 ulcerations of the skin due to tumor infiltration and a 20 cm long scar from an old surgical incision over it. After the dissection of the soft tissues, a highly vascular tumor mass was found. The blood-filled cyst at the centre and some more solid tissue at the periphery with necrosis were macroscopically recognized.

Microscopically large part of the tumor was composed of blood and necrotic tissue, in which some malignant cells could be found. Small amount of the tumor tissue from the periphery contained blood-filled spaces separated by thin cell rich septa and areas of more solid tissue. The septa contained benign looking giant cells and mononuclear cells with malignant cytological characteristics. Deposition of osteoid was found in some tumor areas.

Two lymph nodes extirpated from the right inguinal region were enlarged, measuring 6 x 3 and 1.5 x 1.5 cm. Gray-white tumor tissue was present at the cut surface in both of them

A metastatic osteosarcoma was confirmed microscopically in both lymph nodes.

#### Discussion

Aneurysmal bone cyst is a benign, locally destructive lesion of bone that was first described as a distinct entity in 1942 by Jaffe and Lichtenstein [1]. In about 79% of cases, it develops as a primary tumor without any recognized precursor bone lesion or, in about 30% of cases, as a secondary lesion when a preexisting osseous lesion can be identified [5]. ABC of a metatarsal is relatively uncommon, despite the predilection of this lesion for long bones [1, 8, 9].

The natural course of ABC involves a continued local growth and destruction, although the tumor is not considered to be a premalignant lesion [1, 10]. From a diagnostic standpoint, ABC is widely confused with other giant cell containing tumors of the bone. The differential diagnosis includes other more prevalent giant cell tumors of the bone such as giant cell tumor, giant cell reparative granuloma, brown tumor of hyperparathyroidism, and the less common but ominous telangiectatic osteosarcoma [1, 11].

There is a strong association of ABC and GTC [3]. Giant cell tumor is a neoplasm composed of mononuclear, plump, round, oval or spindle – shaped stromal cells and osteoclast-like multinucleated giant cells. The tumor has unpredictable potential of growth with possibility of recurrence and metastases [4, 12, 13]. GTC of bone accounts for about 5% of all bone tumors and 20% of all benign tumors. It most frequently occurs in the epiphysis of long bones around the knee, and in distal radius and proximal humerus. It rarely occurs in other bones.

GCT usually affects skeletally mature young adults and adults between the third and fourth decade of life, predominantly women. Rare examples of multifocal GCT have also been reported [4].

Radiographically, GCT is a lytic lesion with relatively well defined margins, ecentrically located within the bone. The bone is often expanded and the cortex thinned. There is a little or no periosteal reaction. There are no specific radiological features that predict malignancy in GCT [4].

The malignant transformation of GCT of bone is a relatively rare phenomenon. Malignant GCTs are divided into primary and secondary forms. Primary malignant GCTs are those with malignant sarcomatous components that are present de novo in conjunction with a giant cell tumor of bone and are exceedingly rare [5]. The term 'dedifferentiated GCT' is also used to describe these tumors [5]. Secondary malignant GCTs are high-grade sarcomas occurring at the sites of previously treated GCT of bone. Most malignancies in GCTs fall into the latter category and occur several years after radiation therapy or, much less frequently, after surgery [5, 14, 15].

Histologically, malignancy in giant cell tumors is recognized as malignant fibrous histiocytoma, fibrosarcoma or osteosarcoma [4–6, 16]]. Heffernan et al. summarize the frequency at which each of these has been encountered in published cases of malignant transformation of GCT. Osteosarcoma occurred

most frequently, both primarily and secondarily, and was seen in 23 of the 42 cases reviewed. Fibrosarcoma and malignant fibrous histiocytoma were found in 10 and 7 of the 42 cases, respectively [5].

Osteosarcoma is a primary malignant bone tumour that affects both adults and children [7]. Metastatic dissemination in osteosarcoma usually occurs hematogenously, the lung and bones being the most common metastatic sites [17–20].

Regional lymph node involvement has been reported in patients with osteosarcoma in multiple case reports and case series, and is thought to be rare, with incidence rates varying from <1% to 10% [7]. Tobias et al. reported an incidence of regional lymph node involvement of 2.3% in their patients (4/176) [7]. They found that the patients with lymph node involvement did not differ by race, sex or age. The presence of regional lymph node involvement was found to be a poor prognostic factor. In their study, overall survival was poor for the patients, with median survival of only 8.5 months after diagnosis, which was similar to the patients with distant metastatic disease in their series. Thampi et al. reported the incidence rate of lymph node involvement to be 2.7%, with no significant difference between histologic subtypes. The Cooperative Osteosarcoma Study Group (COSS) reported the incidence of lymph node involvement in osteosarcoma of 0.8% (15/1702). In addition, the COSS found that the patients with the lymph node involvement had osteoblastic osteosarcoma subtype [7]. Case reports of regional node involvement have also been described in patients with osteoblastic osteosarcoma [7].

We present this case as a rare case of an eurysmal bone cyst transformation into telangictatic osteosarcoma passing through a solid tumor phase in which the neoplastic tissue had the morphological features of giant cell tumor with malignancy having the morphological features of osteosarcoma. The second rarity of this case was the inguinal lymph node metastasis from the secondary developed osteosarcoma.

Another possible aspect of this case is worth considering.

Is there a possibility of a different order of events? It can be assumed that the primary lesion was underdiagnosed due to an extraordinary localization for osteosarcoma or scant curettage material. Since the second recurrence of the primary lesion was a clear and undoubted telangiectatic osteosarcoma, one can assume that the primary lesion was not ABC but osteosarcoma.

In this situation the first relapse becomes interesting for discussing the histopathological point of view. The diagnosis of malignant GCT was made at an institution other than the first one where the pathologist could not get the insight into the slides from the first lesion.

We revised the archived radiological data and all our histological slides. During the repeated analysis of the first lesion diagnosed as ABC we did not find any solid areas suggesting a preexisting giant cell tumor. There were no other morphological features except those consistent with ABC.

Immunohistochemical stains against CD68 and actin revealed CD68 positive giant cells and some actin positive fusiform cells in the septa.

Careful examination of the slides by three independent pathologists did not reveal any morphological features of malignancy or even a field that would be suspected for telangiectatic osteosarcoma.

We made a review of the radiologic findings: the lesion was intraosseous, the osteolysis was of geographic type, there was no periosteal reaction, the cortex was intact, and there was a slight osteosclerotic rim at one site - all the features characteristic for benign lesion. Computed tomography was also consistent with benign lesion.

The revision of slides of the second lesion did not reveal any certain signs of preexisting ABC or typical telangiectatic osteosarcoma. The neoplasm consisted mostly of solid tumor parts. The greatest percentage of tumor tissue had features of a GCT which interfered with a lower percentage of high grade sarcoma with osteoid production.

From here it seems logical that GCT with malignancy is diagnosed, although it seems that a diagnosis of osteosarcoma would be more appropriate.

The parts of osteosarcoma were quite evident, but without certain morphological signs of telangiectatic type. Careful examination of the osteosarcomatous areas showed the presence of giant cells. It is not an unexpected finding of giant cells in this situation to be attributed to the GCT component instead to a giant cell rich osteosarcoma. In most areas, osteosarcomatous tissue was composed of small and atypical osteoblasts embedded in abundant osteoid. There were parts of tumor tissue in which hemorrhages were present; however, they were not identified as blood field cysts but as an ordinary hemorrhage.

It can be assumed that if the pathologist who diagnosed GCT with malignancy had had the access to the first diagnosis, he should have made an effort to make abundant sampling in order to prove telangiectatic osteosarcoma.

The revision of radiological findings showed the characteristics for malignant bone tumor. The cortex was destroyed and tumor spreading to the soft tissue was evident. No fluid levels were found.

The revision of the slides from the second recurrence (third lesion) showed the presence of tissue typical of telangiectatic osteosarcoma in most parts of the tumor. The infiltrating parts of tumor in the dermis showed abundant osteoid deposition. Atypical, predominantly small osteoblasts were embedded in the osteoid; a tissue very similar to that which was found in the previous lesion diagnosed as GCT with malignancy.

Basic precondition for the accurate diagnosis of bone tumors is the team approach which requires close cooperation between the pathologist, orthopedic surgeon and radiologist.

Clinical presentations of most malignant bone tumors are rather unspecific, but some of them, such as localization and age, together with the insight into the radiographic findings, provide the pathologist some rational differential diagnostic possibilities. Radiographic findings of bone tumors should be an integral part of histological examination and diagnosis of these lesions.

A serious problem may appear in diagnosing telangiectatic osteosarcoma and giant cell rich osteosarcoma because of their similarity to the aneurysmal bone cyst and giant cell tumor. Extensive sampling should provide a correct diagnosis especially in cases in which radiography suggests malignancy.

In our case, radiologic findings in the first and second relapse correspond to the histopathological diagnosis.

The radiological characteristics of the primary lesion are consistent with benign tumor.

Is there a possibility that there are rare osteosarcomas presented with unusual radiological features and is the order of events that we propose possible?

Supported by X-ray findings, the primary lesion in our case seems to have been ABC that underwent malignant transformation.

Malignant transformation of ABC is a rare event and has been described as a result of previous treatment, more often radiation than curettage; in our case the previous treatment was curettage.

We report this case as an interesting example of different possibilities and as a case in which many unusual events happened: a) a malignant transformation of ABC or possible non representative tissue sample, b) a solid tumor phase in which the neoplastic tissue had morphological features of giant cell tumor with malignancy or osteosarcoma c) inguinal lymph node metastasis from the secondary developed osteosarcoma or late lymph node metastasis from the first misdiagnosed lesion instead a pulmonary one.

#### Conclusion

We emphasize the importance of team work in order to achieve the accurate diagnosis, highlighting careful radiological examinations, good sampling and awareness of unusual cases in bone tumor pathology.

#### References

- 1. Iltar S, Alemdaroglu KB, Karalezli N, Irgit K, Çaydere M, Aydogan NH. A Case of an aneurysmal bone cyst of a metatarsal: review of the differential diagnosis and treatment options. J Foot Ankle Surg. 2009;48(1):74-9.
- 2. Urs AB, Augustine J, Arora S, Kumar P. Rare pediatric presentation of aneurysmal bone cyst with trabecular juvenile ossifying fibroma and ossifying fibroma. Int J Pediatr Otorhinolaryngol. 2013;77:576-80.
- 3. Triantafillidou K, Venetis G, Karakinaris G, Iordanidis F, Lazaridou M. Variable histopathological features of 6 cases of aneurysmal bone cysts developed in the jaws: review of the literature. J Craniomaxillofac Surg. 2012;40:e33-8.
- 4. Lucas DR. Giant cell tumor of bone. Surgical Pathology. 2012;5:183-200.
- 5. Heffernan EJ, O'Sullivan PJ, Adibeig M, et al. Primary malignant transformation of giant cell tumor of bone. Eur J Radiol Extra. 2007;62:89-93.
- 6. Cowan RW, Singh G. Giant cell tumor of bone: a basic science perspective. Bone. 2013;52:238-46.
- 7. Thampi S, Matthay KK, Goldsby R, DuBois SG. Adverse impact of regional lymph node involvement in osteosarcoma. Eur J Cancer. 2013;49:3471-6.
- 8. Cottalorda J, Bourelle S. Modern concepts of primary aneurysmal bone cyst. Arch Orthop Trauma Surg. 2007;127(2):105-14.
- 9. Mirzanlı C, Tezer M, Öztürk Ç, Ortak Ö, Yalçınkaya U, Aydog`an M. Aneurysmal bone cyst of the third metatarsal treated by using free non-vascular transfer of the fibula. Eur J Orthop Surg Traumatol. 2006;16:89-93.

- 10. Hsu CS, Hentz VR, Yao J. Tumours of the hand. Lancet Oncol. 2007;8(2):157-66.
- 11. Saito T, Oda Y, Kawaguchi K, et al. Five-year evolution of a telangiectatic osteosarcoma initially managed as an aneurysmal bone cyst. Skeletal Radiol. 2005;34(5):290-4.
- 12. Murata A, Fujita T, Kawahara N, et al. Osteoblast lineage properties in giant cell tumors of bone. J Orthop Sci. 2005;10(6):581-8.
- 13. Ghert M, Simunovic N, Cowan RW, et al. Properties of the stromal cell in giant cell tumor of bone. Clin Orthop Relat Res. 2007;459:8-13.
- 14. Grote HJ, Braun M, Kalinski T, et al. Spontaneous malignant transformation of conventional giant cell tumor. Skeletal Radiol. 2004;33:169-75.
- 15. Bertoni F, Bacchini P, Staals EL. Malignancy in giant cell tumor of bone. Cancer. 2003;97:2520-9.
- 16. Gong L, Liu W, Sun X, Sajdik C, Tian X, Niu X, et al. Histological and clinical characteristics of malignant giant cell tumor of bone. Virchows Arch. 2012;460:327-34.
- 17. Hattori H, Yamamoto K. Lymph node metastasis of osteosarcoma. J Clin Oncol. 2012;30:e345-9.
- 18. Mirabello L, Troisi RJ, Savage SA. Osteosarcoma incidence and survival rates from 1973 to 2004. Cancer. 2009;115:1531-43.
- 19. Alacacioğlu A, Bengi G, Öztop I, Canda T, Balci P, Osma E, et al. Metastasis of giant cell tumor to the breast: case report and review of the literature. Tumori. 2006;92:351-3.
- 20. Cai G, Ramdall R, Garcia R, Levine P. Pulmonary metastasis of giant cell tumor of the bone diagnosed by fine-needle aspiration biopsy. Diagn Cytopathol. 2007;35:358-62.

Rad je primljen 11. XI 2014. Recenziran 24. XI 2014. Prihvaćen za štampu 26. XI 2014. BIBLID.0025-8105:(2015):LXVIII:3-4:127-132. Clinical Center of Vojvodina, Novi Sad, Serbia Department of Plastic and Reconstructive Surgery<sup>1</sup> University of Novi Sad, Faculty of Medicine of Novi Sad<sup>2</sup> Case report Prikaz slučaja UDK 616.5-002.3/.4-07/-08 DOI: 10.2298/MPNS1504133O

## PYODERMA GANGRENOSUM IN BURNED PATIENT - CASE REPORT

PIODERMA GANGRENOZUM KOD PACIJENTA SA OPEKOTINAMA - PRIKAZ SLUČAJA

# Milana OBRADOVIĆ TOMAŠEV<sup>1,2</sup>, Mladen JOVANOVIĆ<sup>1,2</sup> and Aleksandra POPOVIĆ<sup>1</sup>

#### Summary

Introduction. Pyoderma gangrenosum is a rare, chronic, destructive, ulcerating skin disease of uncertain etiology. It develops most frequently in patients between 25-45 years of age and affects both sexes equally. Case report. We present a case of pyoderma gangrenosum in a young female patient who sustained a burn injury of 40% total body surface area. She underwent four operations. She developed a wound infection and urinary infection during her hospital stay. By the end of hospitalization, the papules followed with coalesce of ulcerations formed on the previously epithelized areas of her legs. The patient complained of the intensive pain localized on these surfaces. Since pyoderma gangrenosum was suspected, a dermatologist was included in treatment. Therapy was initiated (methylprednisolone 60 mg per day intravenously) with gradual reduction of the dosage. The patient was discharged from hospital two weeks later with almost fully complete cicatrization and epithelization. Conclusion. Pyoderma gangrenosum is still difficult to be diagnosed in the absence of specific and sensitive diagnostic methods; however, it is crucial to be suspected as early as possible and to start treatment immediately. Multidisciplinary approach is essential for optimal results.

**Key words:** Pyoderma Gangrenosum; Burns; Wounds and Injuries; Skin Transplantation; Pain; Signs and Symptoms; Therapeutics; Early Diagnosis

#### Introduction

Pyoderma gangrenosum was first described and named by Brunsting, Goeckman and O'Leary in 1930. They believed that streptococcal infection was responsible for secondary cutaneous gangrene and hence the name pyoderma gangrenosum was given. Today it is known that it is a misnomer [1].

It is a rare and serious disease. It develops most frequently in patients between 25 and 45 years of age and affects both sexes equally. Diagnosis is set empirically by the method of exclusion.

# **Case Report**

A 24-year old female was admitted with a severe burn injury of 40% total body surface area (TBSA).

## Sažetak

Uvod. Pioderma gangrenozum je retka, hronična, destruktivna, ulcerozna bolest kože nepoznate etiologije. Najčešće se javlja u grupi pacijenata između 25 i 45 godina starosti i podjednako je zastupljena kod oba pola. Prikaz slučaja. Prikazujemo slučaj pioderme gangrenozum kod mlade pacijentkinje koja je pretrpela opekotine od 40% telesne površine. Operisana je četiri puta. Tokom boravka u bolnici došlo je do razvoja lokalne infekcije i urinarne infekcije. Pri kraju hospitalizacije, na prethodno epitelizovanim regijama na donjim ekstremitetima, došlo je do formiranja papula koje su se potom stapale u ulceracije. Pacijentkinja se žalila na intenzivne bolove lokalizovane na tim površinama. Postavljena je sumnja na piodermu gangrenozum, te je dermatolog bio uključen u lečenje. Započeta je terapija (metilprednizolon 60 mg dnevno intravenozno) uz postupno smanjivanje doze. Pacijentkinja je otpuštena iz bolnice nakon dve nedelje s gotovo potpunom cikatrizacijom i epitelizacijom ranjavih površina. Zaključak. Postavljanje dijagnoze pioderme gangrenozum je i dalje teško zbog nepostojanja specifičnih i senzitivnih dijagnostičkih metoda. Presudno je da se na vreme posumnja na ovo oboljenje i da se odmah započne s terapijom. Multidisciplinarni pristup je od suštinskog značaja da bi se postigli optimalni rezultati lečenja.

**Ključne reči:** Pioderma gangrenozum; Opekotine; Rane i povrede; Transplantacija kože; Bol; Znaci i simptomi; Terapija; Rana dijagnoza

The burn was a combination of full thickness and partial thickness depth of the skin. She sustained it during a seizure in the bath-tub with hot water. On admittance, the primary surgical revision of burns was done and appropriate therapy initiated. During the 92-day hospital stay, she had three more operations in order to cover all burned skin with split thickness skin grafts. Laboratory analyses revealed anemia and hypoproteinemia which were in correlation with the depth and extent of burns. After the first necrectomy of 15% TBS burned area (on the sixth day of hospital care) due to profound coagulation disturbance (which was resolved with recombinant coagulation factor VIIa), an autoimmune disorder was suspected. Testing was done (anti nuclear antibodies, anti-mitohondrial antibodies, anti-parietal antibodies, anti-smooth muscle antibodies and anti-

#### Abbreviations

TBSA – total body surface area Ig – immunoglobulin

nuclear antibodies on HEP-2 cells) and results came out negative. Graft acceptance was low due to a poor contact with the underlying tissue. Because of the excessive bleeding after the first operation, low thrombocite level (resistant to therapy) continuation of the necrectomy of the residual subdermal and deep dermal burns was postponed. The patient's general condition was very bad, with periods of intermittent fever, high procalcitonine level, C reactive protein level and alkaline phosphatase values. Other blood analyses were within the normal range. The patient was treated with topical application of silver sulfadiazine until the granulation tissue was formed. The staged excochleation of granulation tissue and skin grafting was done (the first one a month later and the second one two months later). The wound swabs were performed twice a week and coagulase-negative staphylococci, Staphylococcus aureus and Acinetobacer spp. were isolated. Urine cultures and blood cultures were negative during entire hospitalization. At the beginning of the third month of hospital stay, the swabs were negative. At about that time, the papules turning into the ulcers started to appear on the areas of previously fully accepted and consolidated skin grafts and healed donor sites of legs. The ulcers kept on confluating, forming larger and larger surfaces of skin defects (circumscribed defects in total of 2% TBSA) (Figures 1 and 2). In consultation with a dermatologist, a new immunological testing was done (anti-nuclear antibodies, immunoglobulin (IgG, IgM, and IgA) and the results were within the normal limits. A skin biopsy was performed. Histopathological analysis revealed no specific changes (some signs of inflammatory reaction with neutrophils were found). All of the above led to clinical suspicion of pyoderma gangrenosum. Therefore, any surgical therapy was ruled out. Thera-

**Figure 1.** Ulcers on previously healed donor site - two months after injury

Slika 1. Ulceracije na prethodno zaraslim davajućim regijama – dva meseca nakon povrede

py with intravenous methylprednisolone was introduced, the dose being 60 mg per day during three days; afterwards it was reduced to 40 mg per day during the next 10 days. Oral administration of methylprednisolone was continued with gradual dose reduction. The ulcers were simultaneously treated with greasy gauze and compresses with ethacridine lactate. The local status was considerably better, cicatrisation and epithelization from the edges was almost complete and the patient was discharged and advised about out-patient care.

### **Discussion**

Pyoderma gangrenosum is a chronic, destructive, ulcerating skin disease. Its incidence is very low, being approximately one person per 100.000. It can be associated with other diseases such as inflammatory bowel diseases (15%), arthritis (37%) and hematological malignances. In 50% of cases, it appears as isolated skin conditions [2]. It may involve other organ systems, where it manifests as sterile neutrophilic infiltrates. Most common extracutaneous localizations are the lungs, heart, central nervous system, gastrointestinal system, eyes, liver, spleen, bones and lymph nodes [3].

Pyoderma gangrenosum is a disease of uncertain etiology, but there are a few hypotheses concerning its development such as genetic factors (it has been suggested to be autosomal recessive disorder), immunological factors (where abnormalities in both humoral and cell-mediated immunity are responsible for its occurrence), and vascular factors (which suggest that pyoderma gangrenosum may represent a type of vascular disorder) [2].

Pyoderma gangrenosum is classified into four varieties: ulcerative (classic form), pustular type (in which pustules do not evolve into ulcers), bullous (mostly in patients with myeloproliferative disease)

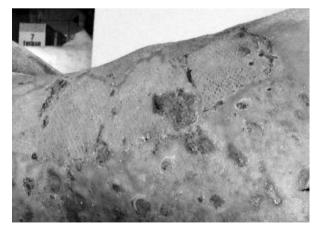

**Figure 2**. Ulcers on area of previously accepted skin grafts - two months after injury

Slika 2. Ulceracije na mestima gde su prethodno primljeni kožni transplantati – dva meseca nakon povrede and vegetative type (lesions are chronic and limited, non aggressive variant) [1].

Classic pyoderma gangrenosum, most frequently occurring as a variant, is typically localized on the legs (in 75% of cases) [2]. It begins as a small papule or a collection of papules, and when they break down, an ulcer is formed. The ulcers coalesce with necrosis in the central area. Pyoderma gangrenosum presents as a deep ulcer with the defined border violet or blue in color. The edges are often worn and damaged and the surrounding skin is erythematous and indurated [4]. Its appearance can be accompanied by pain and deterioration of general condition with fever, malaise, arthralgia and myalgia. The characteristic feature of pyoderma gangrenosum is a pathergy reaction but it is present in about 25% of cases [2].

Histopathology of pyoderma gangrenosum depends on the timing and site of biopsy [4]. Massive neutrophilic infiltration in the absence of vasculitis and granuloma formation may be considered sug-

gestive of pyoderma gangrenosum [1].

Diagnosis of pyoderma gangrenosum is based upon the morphology of lesions, clinical course and the tentative presence of underlying medical condition associated with its higher occurrence. There are no pathognomonic laboratory tests, diagnostic methods or histopathological finding [5]. Pyoderma gangrenosum is often a diagnosis of exclusion, and thus presents many clinical challenges; therefore it is frequently misdiagnosed [6].

There are numerous skin conditions which can mimic pyoderma gangrenosum such as infections (ecthyma, herpes virus ulcers, deep mycoses, etc), necrotizing systemic vasculitis (Wegener's granulomatosis, polyarteritis nodosa, rheumatoid arthritis, etc.), proliferative processes, reaction to drugs (warfarin, iodine, etc.), autoimmune diseases and

exogenous tissue injury [5].

Treatment of pyoderma gangrenosum requires multiple modalities in order to reduce inflammation and create optimal conditions for wound healing and pain control [6, 7]. There is no gold standard in treatment of pyoderma gangrenosum [8]. It is essential to exclude other infectious disease before it starts because corticosteroids and immunosuppressant drugs are therapy of choice [1]. Most treatments are empirical and based on small series or local experience. Immunosuppression is the main goal in treatment and it is usually achieved with corticosteroids and cyclosporine. Prednisolone is a drug of choice and it is introduced with high dosage (60–120 mg). Cyclosporine is mainly used to reduce the dependence on corticosteroids or in situations when corticosteroids fail. Other immuno-

suppressant, such as azathioprine, tacrolimus and antitumor necrosis factor  $\alpha$  agents, can also be used [3].

Topical therapy can sometimes be sufficient for early and mild manifestations. It comprises treatment with wet compresses, hydrophilic occlusive dressings, antimicrobial agents and topical corticosteroids [2]. Gentle debridement with Burrow's solution, silver nitrate or potassium permanganate baths are important in local treatment. Aggressive surgical therapy and skin grafting should be avoided. It could be performed if the patient is on systemic corticosteroid therapy until both the donor and recipient area are healed [1].

The prognosis of pyoderma gangrenosum is generally good. It must be emphasized that it is prone to recurrence and as a consequence leaves a residual scaring. Death from pyoderma gangrenosum is rare but may occur due to underlying medical con-

ditions or as a result of the therapy [3].

In this case, pyoderma gangrenosum was observed in a young female patient, a burn victim. The changes appeared on her legs, where the skin grafts were previously fully accepted and the donor sites healed. They were in form of papules evolving into ulcers which were merging, and the defect was getting bigger every day in spite of everyday topical treatment. The patient

was complaining of pain in this region.

Extensive burns lead to disturbance in the cell mediated as well as in humoral immunity which can be an explanation for the development of pyoderma gangrenosum in our patient. Growing defects in the form of ulcers preceded by papules, resistant to any form of topical therapy, on typical localization, which was also a site of surgical intervention, should arouse a suspicion of pyoderma gangrenosum. It was empirically confirmed that the patient suffered of pyoderma gangrenosum when the positive response was obtained with parenteral and afterwards per oral therapy with corticosteroids. Laboratory and histopathological analyses showed no signs which could help to make the diagnosis of pyoderma gangrenosum. It was made by excluding other conditions which might lead to similar clinical presentation.

# Conclusion

Each growing ulcer localized on the site of surgical intervention, which does not heal or react to topical treatment, should arouse suspicion of pyoderma gangrenosum, particularly if the patient is complaining of pain and worsening of general condition and has some of medical conditions associated with pyoderma gangrenosum.

# References

- 1. Baht RM: Management of pyoderma gangrenosum: an update. Indian J Dermatol Venereol Leprol. 2004;70:329-35.
- 2. Yalçin T, Öykü M. Pyoderma gangrenosum. J Turk Acad Dermatol. 2007;1(3):71301r.
- 3. Jackson JM, Callen JP. Pyoderma gangrenosum. [Internet]. [cited 2006 March 21]. Available from: emedicine.com.
- 4. Brooklyn T, Dunnill G, Probert C. Diagnosis and treatment of pyoderma gangrenosum. BMJ. 2006;333(7560):181-4.
- 5. Napoli B, D'Arpa N, Conte F. Pyoderma gangrenosum and full-thickness burns: is there a problem of differential diagnosis. Ann Burns Fire Disasters. 2006;19(2):71-3.

- 6. Ahronowitz I, Harp J, Shinkai K. Etiology and management of pyoderma gangrenosum: a comprehensive review. Am J Clin Dermatol. 2012;13(3):191-211.
- 7. Komarčević A. The modern approach to wound treatment. Med Pregl. 2000;53(7-8):363-8.

Rad je primljen 16. VI 2014. Recenziran 7. X 2014. Prihvaćen za štampu 11. XII 2014. BIBLID.0025-8105:(2015):LXVIII:3-4:133-136. 8. Miller J, Yentzer BA, Clark A, Jorizzo JL, Feldman SR. Pyoderma gangrenosum: a review and update on new therapies. J Am Acad Dermatol. 2010;62(4):646-54.

Clinical Centre of Vojvodina, Novi Sad, Serbia
Department of Orthopedic Surgery and Traumatology<sup>1</sup>
Department of Anesthesiology and Intensive Care<sup>2</sup>
Institute for Children and Youth Health Care, Novi Sad, Serbia<sup>3</sup>

Case report

Prikaz slučaja

UDK 616.718.5-001.5-08

DOI: 10.2298/MPNS1504137L

# DEFINITE MANAGEMENT OF BILATERAL LOWER LEG NONUNION FRACTURES BY ILIZAROV APPARATUS IN POLYTRAUMATIZED PATIENT – CASE REPORT

DEFINITIVNO ZBRINJAVANJE BILATERALNIH NESRASLIH PRELOMA POTKOLENICA APARATOM PO ILIZAROVU KOD PACIJENTA SA POLITRAUMOM – PRIKAZ SLUČAJA

# Ivica LALIĆ<sup>1</sup>, Mirko OBRADOVIĆ<sup>1</sup>, Mirka LUKIĆ ŠARKANOVIĆ<sup>2</sup> and Vladimir ĐAN<sup>3</sup>

#### Summary

Introduction. Nonunion of long bones may often be associated with significant function loss of affected extremity, joint stiffness, and even extremity amputation or systemic manifestations in the case of infection. The aim of this case report is to highlight the possibilities of Ilizarov apparatus in the treatment of fracture nonunions of both lower legs treated by different operative methods and to show that it is not necessary to remove osteosynthetic material (intramedullary nail) in every case when nonunion occurs to achieve its recovery. Case Report. A 62 year-old man was injured in a traffic accident as a pedestrian in April 2012, when he experienced polytrauma, including shaft fracture of the right femur, and segmental open fractures of the right (Gustillo-Anderson grade I) and left (Gustillo-Anderson grade II) lower leg. The fractures of right femur and right tibia were stabilized initially with intramedullary nails, while the left lower leg fracture was treated by unilateral external fixator. After 5 months, there were no clinical and radiographic signs of union on lower legs, therefore the patient underwent re-surgery. Ilizarov apparatus was applied on both lower legs. The patient was early verticalized and both apparatus were removed after 4 months. According to the modified protocol of the Association for the Study and Application of Methods of Ilizarov, the lower leg bony results were good and excellent, and the functional results were excellent on both sides. Conclusion. Nonunion fracture of the right lower leg initially treated by the method of intramedullary osteosynthesis and afterwards by placing Ilizarov apparatus shows that in some cases it is not indicated to remove fixative material in order to achieve full recovery of fracture, thus eliminating the danger of all negative effects resulting from the classical extensive surgical treatment.

**Key words:** Tibial Fractures; Fractures, Ununited; Ilizarov Technique; Clinical Protocol; Multiple Trauma; Treatment Outcome

# Introduction

Fractures of long bones have become the most frequent skeletal trauma in modern times [1]. There is also a notable incidence raise of long bone non-unions, which is a significant problem in modern orthopedic surgery and traumatology [2]. Nonunion

#### Sažetak

Uvod. Nesrastanje preloma kostiju potkolenice često može biti udruženo sa značajnim gubitkom funkcije povređenog ekstremiteta, ukočenošću zglobova pa čak i sa amputacijom ekstremiteta ili sistemskim manifestacijama u slučaju infekcije. Cilj ovog prikaza slučaja je da ukaže na mogućnosti primene Ilizarovljevog aparata u lečenju nesraslih preloma obe potkolenice tretiranih različitim operativnim metodama i da pokaže da nije potrebno u svakom slučaju odstraniti osteosintetski materijal (intramedularni klin) kod nesraslog preloma da bi došlo do njegove sanacije. **Prikaz slučaja.** Muškarac starosti 62 godine, povređen u saobraćajnoj nesreći, doživeo je politraumu, gde je između ostalih povreda zadobio prelom tela desne butne kosti, segmentne otvorene prelome desne (Gustiljo-Anderson, gradus I) i leve (Gustiljo-Anderson gradus II) potkolenice. Prelomi desne butne kosti i desne tibije inicijalno su stabilizovani intramedularnim klinovima, dok je prelom leve potkolenice zbrinut unilateralnim spoljašnjim fiksatorom. Nakon 5 meseci nismo uočili kliničke i radiografske znake srastanja kostiju potkolenice, pa je pacijent podvrgnut ponovnom operativnom zahvatu. Postavljen je Ilizarovljev aparat na obe potkolenice. Pacijent je rano "vertikalizovan" i aparati su odstranjeni nakon 4 meseca. Prema modifikovanom protokolu Udruženja za izučavanje i primenu metoda po Ilizarovu (eng. Association for the Study and Application of Methods of Ilizarov), rezultat na potkolenicama bio je dobar i odličan, dok su funkcionalni rezultati obostrano bili odlični. **Zaključak.** Nesrastao prelom desne potkolenice inicijalno tretiran metodom intramedularne osteosinteze gde je lečenje nastavljeno postavkom aparata po Ilizarovu pokazuje da u pojedinim slučajevima nije indikovano odstranjenje fiksacionog materijala da bi došlo do pune sanacije preloma, čime smo otklonili opasnost od svih negativnih efekata koje podrazumeva klasični ekstenzivni hiruški tretman.

**Ključne reči:** Frakture potkolenice; Nesrasli prelomi; Tehnika po Ilizarovu; Klinički protokoli; Politrauma; Ishod lečenja

of long bones is often associated with a significant loss of function of affected extremity, joint stiffness, muscular atrophy, diffuse osteopenia, and even extremity amputation or systemic manifestations in the case of infection. Indications for an appropriate treatment method are often unclear [3]. Because of the intense pain, blood loss, prolonged secretion of

Abbreviations

ISS – injury severity score

inflammatory mediators and loss of mobility of the injured patient, with all the negative, resulting consequences (aggravated management of the injured patient, venous thrombosis and hypostatic pneumonia due to inactivity and prolonged lying), treatment of polytraumatized patients with fractures of the tibia is a very complex problem [4]. Tibial shaft fractures are the most frequent type of long bone fractures treated by orthopedic surgeons. The incidence in general population is approximately 26 fractures per 100.000 [5]. The introduction of dynamic compression plates by Association for the Study of Internal Fixation (AO) led to popularization of open reduction and internal fixation (ORIF) [6]. In recent years, plates with less periosteal contact have been developed [7]. Intramedullary locking nails represented a revolution in the treatment of tibial shaft fractures [8]. One of the advantages of Ilizarov external fixation is the possibility of early weight bearing on the operated limb. Ilizarov method has also proved to be a successful choice in treatment of tibial fracture nonunion, especially after failure of other methods [9]. Intramedullary nailing combined with grafting and the Ilizarov apparatus compression and distraction techniques were used for the treatment of nonunions, pseudoarthrosis and bone defects. A similar technique was reported by Giebel [10] and popularized by Salis de Gauzag et al. [11] although we did not use grafting and distraction. This case report is aimed at high lighting the possibilities of Ilizarov apparatus in the treatment of nonunion fractures of both lower legs treated by different surgical methods. In addition, it should be said that it is not always necessary to remove osteosynthetic material (intramedullary nail) when nonunion occurs to accomplish the recovery of fracture.

# **Case Report**

A 62-year-old man was injured in a traffic accident as a pedestrian in April 2012. Having been given first aid and immobilized, he was transported to the emergency room. Clinical examination, laboratory, radiographic and computed tomography findings indicated the following injuries: multiple lacero-contusions of body, seven fractured teeth, commotion syndrome, the right femur shaft fracture, segmental open fractures of the right (Gustillo-Anderson grade I) and the left (Gustillo-Anderson grade II) lower leg (Figure 1), liver rupture, gallbladder hematoma, intra-abdominal bleeding. Injury severity score (ISS) was 29. After extensive preoperative preparations, the first surgery, performed in general anesthesia, was focused on intraabdominal bleeding and drainage of abdominal cavity as well as primary surgical treatment of wounds. For all fixation procedures, an x-ray image amplifier ("C-arm") was used. After orthopedic

reduction of the right femur and intramedullary fixation with retrograde nail (S2TM, Stryker, Montreux, Switzerland), segmental fracture of right lower leg was stabilized with intramedullary nail (Versanail<sup>TM</sup>, DePuy, Leeds, England). Finally, stabilization of segmental fracture of left lower leg was performed after orthopedic reduction and fixation using external fixator by Mitkovic (Traffix<sup>®</sup>, Niš) with two convergently set nails in each tibial segment (six in total). A good position of fragments of segmental fracture on the left lower leg was achieved; however, it was seen that the right leg tibia was shorter by 1 cm (shortness of tibial length of 1 cm was observed on the right leg), noticeably passing of proximal fibula with preservation of tibial axis which was also verified by standard radiography postoperatively (**Figure 2**). The patient was then transferred into the intensive care unit. After stabilization of vital parameters, the patient was transferred to the Department of Orthopedic Surgery and Traumatology. All measures of early rehabilitation were performed. The patient was discharged from hospital in good general condition and advised on the wound management and verticalization. However, control radiographs within the outpatient department checkups showed healing of the fracture on the right femur, but not union of both, left and right lower leg fractures (Figure 3). A free bone fragment, which raised the skin not allowing interfragmentary contact of proximal and distal part of tibia, was visible on the right lower leg. Dislocation in proximal segment occurred on the left lower leg despite the corrections of external fixator. The patient's verticalization was practically impossible and any attempt of weight bearing on lower extremities was very painful. Limitation of movement was present on both sides in the knee joint. Having been informed on the possible surgical treatment on lower legs, the patient gave his consent and was hospitalized again in September 2012. After preoperative preparation, the first external fixator was removed

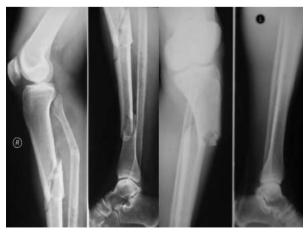

**Figure 1**. Open segmental fractures of right and left lower leg

Slika 1. Otvoreni segmentni prelomi desne i leve potkolenice

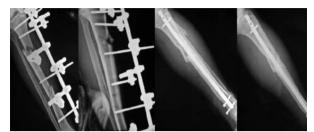

**Figure 2.** External fixation of left tibia and intramedulary osteosynthesis of right tibia *Slika 2. Spoljašnja fiksacija leve golenjače i intramedularna osteosinteza desne golenjače* 

from the left lower leg, osteotomy of proximal fibula was performed and Ilizarov apparatus was applied with four frames attached to each other by threaded rods. Olive pins were used only. A free bony fragment from anteromedial part of right tibia, irregularly shaped, sized 1x2 cm, which in transverse plane made up to the 1/3 of tibial circumference, was placed between the nail and the proximal tibia, and since it did not allow the proper contact between the fragments, it was removed. The proximal transfixation nail screw was removed, osteotomy of proximal fibula was performed and Ilizarov apparatus was set with four frames attached to each other with threaded rods. Olive pins were introduced transcortically near the intramedullar nail (Figure 4). Interfragmentary compression was performed on the second postoperative day on both legs, and remained for a total of 10 days with dynamic of 1 mm per day. The patient underwent intensive early rehabilitation program and verticalization started immediately. The full weight-bearing was allowed on the second postoperative day, while the full weight-bearing on the left leg was allowed 10 days after surgery (Figure 5). No signs of pin tract infection were noticed; however, four pin site infections developed, which were successfully treated with oral antibiotics and wound management. During his stay in hospital, the patient underwent intensive kinesiotherapy and magnetic therapy. After discharge, the patient came for regular checkups and the healing of both lower legs was monitored radiographically. Outpatient physical procedures were applied to achieve the rapid recovery of both tibias. The apparatus was

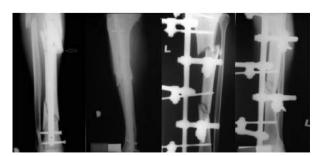

**Figure 3**. Right lower leg fracture nonunion with loose fragment, and left lower leg fracture nonunion *Slika 3*. *Nezarastanje preloma desne potkolenice sa slobodnim ulomkom i nezarastanje preloma leve potkolenice* 



**Figure 4.** Left and right tibia osteosynthesis using Ilizarov aparatus

**Slika 4.** Osteosinteza leve i desne golenjače pomoću Ilizarovljevog aparata

removed from the right lower leg in December 2012 and the full weight bearing was allowed. In February 2013, the apparatus was removed from the left lower leg and a protective upper leg cast was set and the patient wore it for two weeks. The full weight bearing on the left leg was allowed four weeks after the removal of Ilizarov apparatus. After this, the patient was treated in a spa for two months. On the outpatient department checkup in December 2013, the complete healing of segmental fractures of both lower legs was radiographically confirmed (Figure 6). The range of knee and ankle joints motions was measured: the left knee joint flexion was 130 degrees, the right knee flexion was 120 degrees; the right ankle – plantar flexion was 40 degrees, the dorsal flexion was 15 degrees; the left ankle – plantar flexion was 35 degrees, and the dorsal flexion was 20 degrees. Neither any signs of infection nor any lesions of fibular nerves were observed. The right lower leg was measured to be shorter by 1.5 cm and the patient compensates it by wearing an insert in the right shoe. Valgus position of left lower leg of 10 degrees did not affect normal gait and occurrence of pain in ankle joint. The patient was followed for two years in total. He returned to his life and work activities fully recovered.

#### **Discussion**

In our case, the risk for nonunion occurrence was high as correctly determined by ISS which was 28. In polytraumatized patients with ISS ≥16, fractures are often treated by methods inappropriate for that type of fracture, which can further worsen prognosis of these fractures, particularly if they are accompanied by a significant soft tissue lesion [12].

Treatment of atrophic nonunions is aimed at restoring osteogenic activity at the fracture site, which can be achieved by resection of fibrous tissue within the fracture site and implantation of an autograft, and if there is instability, osteosynthesis revision

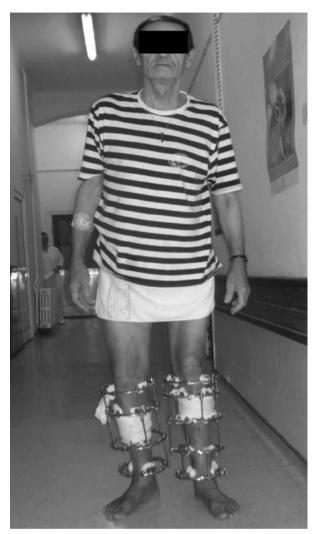

Figure 5. Full weight bearing on both lower extremities *Slika 5. Pun oslonac na oba donja ekstremiteta* 

should be made [13]. Surgery for nonunion is often very difficult and many complications may occur. Available definitions of nonunion are various, inconsistent and arbitrary and can be interpreted subjectively. There are several time points that have been recognized as parameter of nonunion, ranging from 20 to 26 weeks [14]. Food and Drug Administration (FDA) of the United Stated of America defined nonunion as the absence of radiographic healing 9 months after injury [15]. We have decided to accept a new definition, which describes nonunion as the absence of progressive signs of healing on radiographs for 3 consecutive months [16]. Because no clinical or radiographic evidence of healing was recorded, we have decided to perform reosteosynthesis. Partial fibulectomy was described as a useful part of tibial nonunion surgery [17]. This procedure is usually performed on a level different from nonunion to avoid tibial destabilization [18]. We performed bilateral partial fibulectomy above the levels of nonunion. As the Ilizarov frame disabled translational

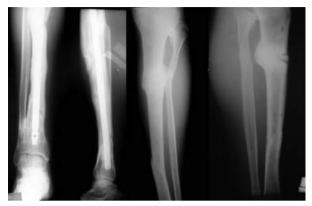

**Figure 6.** Complete union of right and left lower leg fracture *Slika 6. Potpuna sanacija preloma desne i leve potko-*

movement of fragments, combination of axial compression and partial fibulectomy proved to be a great tool for nonunion treatment. There are numerous Ilizarov methods for high-energy tibial fracture treatment [19] in order to achieve union, deformity correction, soft tissue healing and limb alignment. Whatever method is used, nonunion and infection are still frequently recorded [20].

The vascularity of the nonunion is one of deter-

mining factors in bony healing because vascular or hypertrophic nonunions present a smaller treatment problem than atrophic nonunions [21]. The common aims of treatment are to correct axial or rotational malalignment, equalize extremity lengths, prevent or treat infection, and allow functional restoration of the limb [22]. Generally, good results have been seen in the treatment of tibial nonunions with small-wire circular frame devices. Paley et al. [23] reported a 100% union rate in 25 patients treated with the Ilizarov apparatus for tibial nonunions with segmental bone loss. In 197 patients with various types of open tibial fractures, treatment was initially performed using unilateral external fixation. Healing was achieved in 61% of cases. The remaining 39% of patients were treated with intramedullary nail (17%), Ilizarov appartus (13%) and Sarmiento cast (9%), which eventually led to the complete union [24]. Stoiliković et al. used internal fixation with selfdynamisable internal fixator as a re-osteosynthesis method in 6 polytraumatised patients, thereby achieving union in 83% of patients [25]. Revision osteosynthesis in our case was done by Ilizarov external circular fixator, which resulted in fracture healing. Ebraheim et al. [26] found 89% union rate in nine patients treated for tibial nonunions with angular deformity. Laursen et al. [27] reported a 94% union rate in 16 patients treated with the Ilizarov fixator for complex tibial nonunions, with limblength discrepancy reduced to within 1.5 cm of the contralateral leg. According to the Association for the Study and Application of Methods of *Ilizarov* (ASAMI) classification, excellent bone and functional results were achieved despite shortening of the

right leg, while on the left leg, excellent bone and functional results were observed despite angular valgus deformity of 10 degrees. Sanders et al. [28] reported ankle pain as a major disability after the application of the Ilizarov fixator for tibial nonunion. We have not had this problem when applying the Ilizarov method. In a series of 390 patients with fractures of the tibial shaft treated with intramedullary osteosynthesis, of which 79% were closed, and the remaining 21% open, union was achieved in 98% of cases, while in the remaining 2%, nonunion or pseudoarthrosis was recorded. In 5 fracture nonunion revisions, intramedullary nailing was performed, while pseudoarthrosis was treated by Ilizarov transosseus osteosynthesis, which resulted in complete union [29]. Gulabi et al. reported five patients with nonunions, which had previously been treated with different methods. His treatment of choice was intramedullary nailing combined with bone resection, compression and distraction of the Ilizarov apparatus and autografting at the docking site. The grafts were harvested from the iliac crest [30]. In our case, the nail was already placed inside the bone. We removed the loose bone fragment and the proximal transfixational screw. We then placed the Ilizarov apparatus in order to apply compression and achieve rotational stability of the tibia. In our case, there was no pin-site and pin-track infection and we removed the Ilizarov apparatus after three months. Early removal of the external fixator reduces the risk of pin-site infection and allows earlier rehabilitation of the patient [31]. So far, no studies or case reports have been published on this subject in the Serbian Citation Index. International literature offers articles that describe the combination of intramedullary nails and apparatus but only in cases of treatment of congenital pseudoarthrosis of the tibia [32] and lengthening of the tibia in infected fracture nonunions and segmental defects [33]. Transcortical placing of pins without nail removal has reduced the risk of infection, new distribution of intramedullary vascularity, and by removing proximal transfixation nail screw and continuous compressive effect on bone, we achieved the complete bone recovery and the full weight-bearing which is important in process of recovery and rehabilitation. The stability of apparatus was not disturbed by transcortical introducing of pins which is not characteristic for this (transosseus) method of treatment. The Ilizarov techniques have shown to be useful in the management of difficult fractures and nonunions of the tibia but practicing surgeons call attention to their main drawbacks such as the long time the patients have to spend with the fixator on, much discomfort, and pin tract infections [34, 35]. Therefore, the techniques that combine the external device with intramedullary nailing have been advocated to avoid these problems. The combined techniques resulted in the reduction of the usual Ilizarov external fixation duration and good union rates [34-36]. Popkov et al. [37] conducted a study which was aimed at revealing the differences in radiographic and histological outcomes of bone repair by using flexible intramedullary nailing combined with the Ilizarov external fixation versus the Ilizarov external fixation alone on a canine model of an open diaphyseal tibial fracture. They have concluded that their experimental study proves that the combination of the Ilizarov apparatus and flexible intramedullary nailing augments fixation stability of bone fragments, accelerates the repair of tibial shaft fractures, and can be used in clinical settings. This combined technique does not contradict the biological principles of the Ilizarov method.

#### Conclusion

In our case, the polytraumatized patient had fractures of both lower legs, which later led to nonunion, so Ilizarov external fixation method proved to be a method of choice as it enabled early weightbearing and rehabilitation. Treatment of tibial nonunion by using the technique that combined intramedullary nailing and Ilizarov apparatus proved to minimize angulation and malalignment, also allowing further mobilization and return to daily life. We think that the presentation of this case may be of use for orthopedic surgeons – traumatologists by suggesting how to solve complicated fractures of extremities without removal of hardware as well as providing full weight bearing on both extremities, which contributes to the rapid recovery.

#### References

- 1. Woolf AD, Pfleger B. Burden of major musculoskeletal conditions. Bull World Health Organ. 2003;81(9):646-56.
- 2. Babhulkar S, Pande K, Babhulkar S. Nonunion of the diaphysis of long bones. Clin Orthop Relat Res. 2005;(431):50-6
- 3. Lawrence B. Management of polytrauma. In: Champan MW, editor. Operative orthopaedics. Philadelphia: JB Lippincott Company; 1993. p. 299-304.
- 4. Keel M, Trentz O. Pathophysiology of polytrauma. Injury. 2005;36(6):691-709.
- 5. Court-Brown CM, Caesar B. Epidemiology of adult fractures: a review. Injury. 2006;37(8):691-7.
- 6. Matter P. History of the AO and its global effect on operative fracture treatment. Clin Orthop Relat Res. 1998;(347):11-8.

- 7. Uhthoff H, Poitras P, Backman D. Internal plate fixation of fractures: short history and recent developments. J Orthop Sci. 2006;11(2):118-26.
- 8. Beazley J, Mauffrey C, Seligson D. Treatment of acute tibial shaft fractures with an expandable nailing system: a systematic rewiew of literature. Injury. 2011;42 Suppl 4:S11-6.
- 9. Pavolini B, Maritato M, Turelli L, D'Arienzo M. The Ilizarov fixator in trauma: a 10-year experience. J Orthop Sci. 2000;5(2):108-13.
- 10. Giebel G. Primary shortening in soft-tissue defects with subsequent callotasis in the tibia. Unfallchirurg. 1991;94:401-08.
- 11. Salis de Gauzag J, Vidal H, Cahuzac JP. Primary shortening followed by callus distraction for the treatment of a posttraumatic bone defects, case report. J Trauma. 1993;34:461-63.

- 12. Cook A, Weddle J, Baker S, Hosmer D, Glance L, Friedman L, et al. A comparison of the injury severity score and the trauma mortality prediction model. J Trauma Acute Care Surg. 2014;76(1):47-53.
- 13. Gajdobranski DR, Živković D. Poremećaji zarastanja preloma. Med Pregl. 2003;56(3-4):146-51.
- 14. Pheifer LS, Goulet JA. Delayed unions of the tibia. J Bone Joint Surg Am. 2006;88(1):206-16.
- 15. Brinker MR. Nonunions: Evaluation and Treatment. In: Browner BD, Levine AM, Jupiter JB, Trafton PG, editors. Skeletal trauma: basic science, management, and reconstruction. 3rd ed. Philadelphia: Saunders; 2003. p. 507-604.
- 16. Dujardyn J, Lammens J. Treatment of delayed union or non-union of the tibial shaft with partial fibulectomy and an Ilizarov frame. Acta Orthop Belg. 2007;73(5):630-4.
- 17. Sorensen KH. Treatment of delayed union of the tibia by fibular resection. Acta Orthop Scand. 1969;40:92-104.
- 18. Connolly JF: Common avoidable problems in nonunions. Clin Orthop Relat Res. 1985;(194):226-35.
- 19. Rozbruch RS, Weitzman AM, Watson TJ, Freudigman P, Katz HV, Ilizarov S. Simultaneous treatment of tibial bone and soft-tissue defects with the Ilizarov method. J Orthop Trauma. 2006;20:197-205.
- 20. Sen C, Eralp L, Gunes T, Erdem M, Ozden VE, Kocaoglu M. An alternative method for the treatment of nonunion of the tibia with bone loss. J Bone Joint Surg Br. 2006;88:783-9.
- 21. Paley D. Treatment of tibial nonunion and bone loss with the Ilizarov technique. Instr Course Lect. 1990;39:185-97.
- 22. Wiss DA, Stetson WB. Tibial nonunion: treatment alternatives. J Am Acad Orthop Surg. 1996;4:249-57.
- 23. Paley D, Catagni MA, Argnani F, Villa A, Benedetti GB, Cattaneo R. Ilizarov treatment of tibial nonunions with bone loss. Clin Orthop. 1989;241:146-65.
- 24. Lalić I, Stanković M, Kecojević V, Matijević R, Vukajlović B. Rezultati lečenja otvorenih preloma potkolenice spoljašnjim fiksatorom po Mitkoviću na KOHIT-u u Novom Sadu. Medicina danas. 2011;10(4-6):93-8.
- 25. Stojiljković P, Golubović Z, Mladenović D, Micić I, Karalejić S, Stojiljković D. Spoljašnja skeletna fiksacija preloma dijafize butne kosti kod politraumatizovanih pacijenata. Med pregl. 2008:61(9-10):497-502.
- 26. Ebraheim NA, Skie MC, Jackson WT. The treatment of tibial nonunion with angular deformity using an Ilizarov device. J Trauma. 1995;38:111-7.

Rad je primljen 16. X 2014. Recenziran 21. XI 2014. Prihvaćen za štampu 29. XII 2014. BIBLID.0025-8105:(2015):LXVIII:3-4:137-142.

- 27. Laursen MB, Lass P, Christensen KS. Ilizarov treatment of tibial nonunions results in 16 cases. Acta Orthop Belg. 2000;66:279-85.
- 28. Sanders DW, Galpin RD, Hosseini M, MacLeod MD. Morbidity resulting from the treatment of tibial nonunion with Ilizarov frame. Can J Surg. 2002;45:196-200.
- 29. Lalić I, Obradović M. Dijafizarni tibijalni prelomi lečeni intramedularnom osteosintezom. Medicina danas. 2013; 12(1-3):11-8.
- 30. Gulabi D, Erdem M, Cecen GS, Avci CC, Saglam N, Saglam F. Ilizarov fixator combined with an intramedullary nail for tibial nonunions with bone loss: Is it effective? Clin Orthop Relat Res [Internet]. 2014 Apr 29. [Cited 2014 July 4]. Available from: http://link.springer.com.proxy.kobson.nb. rs:2048/article/10.1007/s11999-014-3640-8/fulltext.html.
- 31. Sen C, Kocaoglu M, Eralp L, Gulsen M, Cinar M. Bifocal compression-distraction in the acute treatment of grade III open tibia fractures with bone and soft-tissue loss: a report of 24 cases. J Orthop Trauma. 2004;18:150-7.
- 32. Agashe MV, Song SH, Refai MA, Park KW, Song HR. Congenital pseudarthrosis of the tibia treated with a combination of Ilizarov's technique and intramedullary rodding. Acta Orthop. 2012;83(5):515-22.
- 33. Cattaneo R, Catagni M, Johnson EE. The treatment of infected nonunions and segmental defects of the tibia by the methods of Ilizarov. Clin Orthop Relat Res. 1992;(280):143-52.
- 34. Emara KM, Allam MF. Ilizarov external fixation and then nailing in management of infected nonunions of the tibial shaft. J Trauma. 2008;65(3):685-91.
- 35. Popkov D, Popkov A, Haumont T, Journeau P, Lascombes P. Flexible intramedullary nail use in limb lenghtening. J Pediatr Orthop. 2010;30(8):910-8.
- 36. Menon DK, Dougall TW, Pool RD, Simonis RB. Augmentative Ilizarov external fixation after failure of diaphyseal union with intramedullary nailing. J Orthop Trauma. 2002; 16(7):491-7.
- 37. Popkov AV, Kononovich NA, Gorbach EN, Tverdokhlebov SI, Irianov YM, Popkov A. Bone healing by using Ilizarov external fixation combined with flexible intramedullary nailing versus Ilizarov external fixation alone in the repair of tibial shaft fractures: experimental study. Scientific World Journal. 2014; Article ID 239791. Available from: http://dx.doi.org/10.1155/2014/239791.



Štampu ovog časopisa "Medicinski pregled" pomogla je **Vlada AP Vojvodine** 



Printing of this journal "Medical Review" has been supported by **the Government of the AP of Vojvodina** 

# UPUTSTVO AUTORIMA

Časopis objavljuje sledeće kategorije radova:

**1. Uvodnici (editorijali)** – do 5 stranica. Sadrže mišljenje ili diskusiju o nekoj temi važnoj za Časopis. Uobičajeno ih piše jedan autor *po pozivu*.

2. Originalni naučni radovi – do 12 stranica. Sadrže rezultate sopstvenih originalnih naučnih istraživanja i njihova tumačenja. Originalni naučni radovi treba da sadrže podatke koji omogućavaju proveru dobijenih rezultata i reprodukovanje istraživačkog postupka.

**3.** Pregledni članci – do 10 strana. Predstavljaju sažet, celovit i kritički pregled nekog problema na osnovu već publikovanog materijala koji se analizira i raspravlja, ilustrujući trenutno stanje u jednoj oblasti istraživanja. Radovi ovog tipa biće prihvaćeni samo ukoliko autori navođenjem najmanje *5 autocitata* potvrde da su eksperti u oblasti o kojoj pišu.

**4. Prethodna saopštenja** – do 4 stranice. Sadrže naučne rezultate čiji karakter zahteva hitno objavljivanje, ali ne mora da omogući i ponavljanje iznetih rezultata. Donosi nove naučne podatke bez detaljnijeg obrazlaganja metodologije i rezultata. Sadrži sve delove originalnog naučnog rada u skraćenom obliku.

**5.** Stručni članci – do 10 stranica. Odnose se na proveru ili reprodukciju poznatih istraživanja i predstavljaju koristan materijal u širenju znanja i prilagodavanja izvornih istraživanja potrebama nauke i

prakse.

**6. Prikazi slučajeva** – do 6 stranica. Obrađuju *retku* kazuistiku iz prakse, važnu lekarima koji vode neposrednu brigu o bolesnicima i imaju karakter stručnih radova. Prikazi slučajeva ističu neuobičajene karakteristike i tok neke bolesti, neočekivane reakcije na terapiju, primenu novih dijagnostičkih postupaka ili opisuju retko ili novo oboljenje.

**7. Istorija medicine** – do 10 stranica. Pišu se na poziv uredništva Medicinskog pregleda i obrađuju podatke iz prošlosti sa ciljem održavanja kontinuiteta medicinske i zdravstvene kulture, a imaju karak-

ter stručnih radova.

**8. Druge vrste publikacija** (feljtoni, prikazi knjiga, izvodi iz strane literature, izveštaji sa kongresa i stručnih sastanaka, saopštenja o radu pojedinih zdravstvenih ustanova, podružnica i sekcija, saopštenja Uredništva, pisma Uredništvu, novine u medicini, pitanja i odgovori, stručne i staleške vesti i *In memoriam*).

Priprema rukopisa Propratno pismo

– Mora da sadrži svedočanstvo autora da rad predstavlja originalno delo, kao i da nije objavljivan u drugim časopisima, niti se razmatra za objavljivanje u drugim časopisima.

 Potvrditi da svi autori ispunjavaju kriterijume za autorstvo nad radom, da su potpuno saglasni sa tekstom rada, kao i da ne postoji sukob interesa.

 Navesti u koju kategoriju spada rad koji se šalje (originalni naučni rad, pregledni članak, prethodno saopštenje, stručni članak, prikaz slučaja, istorija medicine).

Rukopis

Za pisanje teksta koristiti *Microsoft Word for Windows*. Tekst treba otkucati koristeći font *Times New Roman*, na stranici formata A4, proredom od 1,5 (i u tabelama), sa marginama od 2,5 cm i veličinom slova od 12 pt. Rukopis treba da sadrži sledeće elemente:

1. Naslovna strana. Naslovna strana treba da sadrži kratak i jasan naslov rada, bez skraćenica, zatim kratki naslov (do 40 karaktera), puna imena i prezimena autora (najviše 6 autora) indeksirana brojkama koje odgovaraju onima kojim se u zaglavlju navode uz pun naziv i mesta ustanova u kojima autori rade. Na dnu ove stranice navesti titulu, punu adresu, e-mail i broj telefona ili faksa autora zaduženog za korespondenciju.

2. Sažetak. Sažetak treba da sadrži do 250 reči, bez skraćenica, sa preciznim prikazom problematike, ciljeva, metodologije, glavnih rezultata i zaključaka. Saže-

tak treba da ima sledeću strukturu:

originalni naučni radovi: uvod (sa ciljem rada),
 materijal i metode, rezultati i zaključak;

prikaz slučaja: uvod, prikaz slučaja i zaključak;
 pregled rada: uvod, odgovarajući podnaslovi koji

odgovaraju onima u tekstu rada i zaključak.

U nastavku navesti do deset ključnih reči iz spiska medicinskih predmetnih naziva (*Medical Subjects Headings, MeSH*) Američke nacionalne medicinske biblioteke.

**3. Sažetak na engleskom jeziku.** Sažetak na engleskom jeziku treba da bude prevod sažetka na srpskom jeziku, da ima istu strukturu i da sadrži do 250 reči, bez upotrebe skraćenica.

4. Tekst rada

 Tekst originalnih članaka mora da sadrži sledeće celine:

Uvod (sa jasno definisanim ciljem rada), Materijal i metode, Rezultati, Diskusija, Zaključak, spisak skraćenica (ukoliko su korišćene u tekstu) i eventualna zahvalnost autora onima koji su pomogli u istraživanju i izradi rada.

 Tekst prikaza slučaja treba da sadrži sledeće celine: Uvod (sa jasno definisanim ciljem rada), Prikaz

slučaja, Diskusija i Zaključak.

Tekst treba da bude napisan u duhu srpskog jezika, oslobođen suvišnih skraćenica, čija prva upotreba zahteva navođenje punog naziva. Skraćenice ne upotrebljavati u naslovu, sažetku i zaključku. Koristiti samo opšte prihvaćene skraćenice (npr. DNA, MRI, NMR, HIV,...). Spisak skraćenice koje se navode u radu, zajedno sa objašnjenjem njihovog značenja, dostaviti na poslednjoj stranici rukopisa.

Koristiti mere metričkog sistema prema Internacionalnom sistemu mera (*International System Units - SI*). Temperaturu izražavati u Celzijusovim stepenima (°C), a pritisak u milimetrima živinog

stuba (mmHg).

– Ne navoditi imena bolesnika, inicijale ili broje-

ve istorija bolesti.

*Uvod* sadrži precizno definisan problem kojim se bavi studija (njegova priroda i značaj), uz navođenje relevantne literature i sa jasno definisanim ciljem

istraživanja i hipotezom.

*Materijal i metode* treba da sadrže podatke o načinu dizajniranja studije (prospektivna/retrospektivna, kriterijumi za uključivanje i isključivanje, trajanje, demografski podaci, dužina praćenja). Statističke metode koje se koriste treba da budu jasne i detaljno opisane.

**Rezultati** predstavljaju detaljan prikaz podataka dobijenih tokom studije. Sve tabele, grafikoni, sheme i slike moraju da budu citirani u tekstu, a njihova

numeracija treba da odgovara redosledu pominjanja u tekstu.

**Diskusija** treba da bude koncizna i jasna, sa interpretacijom osnovnih nalaza studije u poređenju sa rezultatima relevantnih studija publikovanim u svetskoj i *domaćoj* literaturi. Navesti da li je hipoteza istraživanja potvrđena ili opovrgnuta. Izneti prednosti i ograničenja studije.

**Zaključak** u kratkim crtama mora da odbaci ili potvrdi pogled na problem koji je naveden u Uvodu. Zaključci treba da proizilaze samo iz vlastitih rezultata i da ih čvrsto podržavaju. Uzdržati se uopštenih i nepotrebnih zaključivanja. Zaključci u tekstu moraju suštinski odgovarati onima u Sažetku.

**5. Literatura.** Literatura se u tekstu označava arapskim brojevima u uglastim zagradama, prema redosledu pojavljivanja. Izbegavati veliki broj citata u tekstu. Za naslove koristiti skraćenice prema *Index Medicus*-u (http:// www.nlm.nih.gov/tsd/serials/lji.html). U popisu citirane literature koristiti Vankuverska pravila koja precizno određuju redosled podataka i znake interpunkcije kojima se oni odvajaju, kako je u nastavku dato pojedinim primerima. Navode se svi autori, a ukoliko ih je preko šest, navesti prvih šest i dodati et al.

<u>Članci u časopisima:</u>

\* Standardni članak

Ginsberg JS, Bates SM. Management of venous thromboembolism during pregnancy. J Thromb Haemost 2003;1:1435-42.

\* Organizacija kao autor

Diabetes Prevention Program Research Group. Hypertension, insulin, and proinsulin in participants with impaired glucose tolerance. Hypertension 2002;40(5):679-86.

\* Nisu navedena imena autora

21st century heart solution may have a sting in the tail. BMJ. 2002;325(7357):184.

\* Volumen sa suplementom

Magni F, Rossoni G, Berti F. BN-52021 protects guinea pig from heart anaphylaxix. Pharmacol Res Commun 1988;20 Suppl 5:75-8.

\* Sveska sa suplementom

Gardos G, Cole JO, Haskell D, Marby D, Pame SS, Moore P. The natural history of tardive dyskinesia. J Clin Psychopharmacol 1988;8(4 Suppl):31S-37S.

\* Sažetak u Časopisu

Fuhrman SA, Joiner KA. Binding of the third component of complement C3 by Toxoplasma gondi [abstract]. Clin Res 1987;35:475A.

Knjige i druge monografije:

\* Jedan ili više autora

Murray PR, Rosenthal KS, Kobayashi GS, Pfaller MA. Medical microbiology. 4th ed. St. Louis: Mosby; 2002.

\* Urednik(ci) kao autor

Danset J, Colombani J, eds. Histocompatibility testing 1972. Copenhagen: Munksgaard, 1973:12-8.

\* Poglavlje u knjizi

Weinstein L, Shwartz MN. Pathologic properties of invading microorganisms. In: Soderman WA Jr, Soderman WA, eds. Pathologic physiology: mechanisms of disease. Philadelphia: Saunders;1974. p. 457-72.

\* Rad u zborniku radova

Christensen S, Oppacher F. An analysis of Koza's computational effort statistic for genetic programming. In: Foster JA, Lutton E, Miller J, Ryan C, Tettamanzi AG, editors. Genetic programming. EuroGP 2002: Proceedings of the 5th European Conference on Genetic Programming; 2002 Apr 3-5; Kinsdale, Ireland. Berlin: Springer; 2002. p. 182-91.

\* Disertacije i teze

Borkowski MM. Infant sleep and feeding: a telephone survey of Hispanic Americans [dissertation]. Mount Pleasant (MI): Central Michigan University; 2002.

Elektronski materijal

\* Članak u Časopisu u elektronskoj formi

Abood S. Quality improvement initiative in nursing homes: the ANA acts in an advisory role. Am J Nurs [Internet]. 2002 Jun [cited 2002 Aug 12];102(6):[about 1 p.]. Available from: http://www.nursingworld.org/AJN/2002/june/Wawatch.htmArticle

\* Monografije u elektronskoj formi

CDI, clinical dermatology illustrated [monograph on CDROM]. Reevs JRT, Maibach H. CMEA Multimedia Group, producers. 2nd ed. Version 2.0. San Diego:CMEA;1995.

\* Kompjuterski dokument (file)

Hemodynamics III: the ups and downs of hemodynamics [computer program]. Version 2.2. Orlando (FL): Computeried Educational Systems; 1993.

**6. Prilozi (tabele, grafikoni, sheme i fotografije).** *Dozvoljeno je najviše šest priloga!* 

 Tabele, grafikoni, sheme i fotografije dostavljaju se na kraju teksta rukopisa, kao posebni dokumenti na posebnim stranicama.

 Tabêle i grafikone pripremiti u formatu koji je kompatibilan sa programom Microsoft Word for Windows.

- Slike pripremiti u JPG, GIF TIFF, EPS i sl. formatu
- Svaki prilog numerisati arapskim brojevima, prema redosledu njihovog pojavljivanja u tekstu.

 Naslov, tekst u tabelama, grafikonima, shemama i legendama navesti na srpskom i na engleskom jeziku.

Objasniti sve nestandardne skraćenice u fusnotama koristeći sledeće simbole: \*, †, ‡, §, ||, ¶, \*\*, ††, ‡ ‡.
U legendama mikrofotografija navesti korišće-

 U legendama mikrofotografija navesti korišćenu vrstu bojenja i uvećanje na mikroskopu. Mikrofotografije treba da sadrže merne skale.

 – Ūkoliko se koriste tabele, grafikoni, sheme ili fotografije koji su ranije već objavljeni, u naslovu navesti izvor i poslati potpisanu izjavu autora o saglasnosti za objavljivanje.

Svi prilozi biće štampani u crno-beloj tehnici.
 Ukoliko autori žele štampanje u boji potrebno je da snose troškove štampe.

7. Slanje rukopisa

Prijem rukopisa vrši se u elektronskoj formi na stranici: **aseestant.ceon.rs/index.php/medpreg/**. Da biste prijavili rad morate se prethodno registrovati. Ako ste već registrovani korisnik, možete odmah da se prijavite i započnete proces prijave priloga u pet koraka.

8. Dodatne obaveze

Ukoliko autor i svi koautori nisu uplatili članarinu za Medicinski pregled, rad neće biti štampan. Radovi koji nisu napisani u skladu sa pravilima Medicinskog pregleda, neće biti razmatrani. Recenzija će biti obavljena najkasnije u roku od 6 nedelja od prijema rada. Uredništvo zadržava pravo da i pored pozitivne recenzije donese odluku o štampanju rada u skladu sa politikom Medicinskog pregleda. Za sva dodatna obaveštenja obratiti se tehničkom sekretaru:

Društvo lekara Vojvodine Vase Stajića 9 21000 Novi Sad Tel. 021/521 096; 063/81 33 875 E-mail: dlv@neobee.net

# INFORMATION FOR AUTHORS

Medical review publishes papers from various fields of biomedicine intended for broad circles of doctors. The papers are published in Serbian language with an expanded summary in English language and contributions both in Serbian and English language, and selected papers are published in English language at full length with the summary in Serbian language. Papers coming from non-Serbian speaking regions are published in English language. The authors of the papers have to be Medical Review subscribers

This journal publishes the following types of articles: editorials, original studies, preliminary reports, review articles, professional articles, case reports, articles from history of medicine and other types of publications.

**1. Editorials** – up to 5 pages – convey opinions or discussions on a subject relevant for the journal. Editorials are commonly written by one author by invitation.

2. Original studies – up to 12 pages – present the authors' own investigations and their interpretations. They should contain data which could be the basis to check the obtained results and reproduce the investi-

gative procedure.

3. Review articles – up to 10 pages – provide a condensed, comprehensive and critical review of a problem on the basis of the published material being analyzed and discussed, reflecting the current situation in one area of research. Papers of this type will be accepted for publication provided that the authors confirm their expertise in the relevant area by citing at least 5 auto-citations.

**4. Preliminary reports** – up to 4 pages – contain scientific results of significant importance requiring urgent publishing; however, it need not provide detailed description for repeating the obtained results. It presents new scientific data without a detailed explanation of methods and results. It contains all parts of an original study in an abridged form.

**5. Professional articles** – up to 10 pages – examine or reproduce previous investigation and represent a valuable source of knowledge and adaption of original investigations for the needs of current science and

**6.** Case reports – up to 6 pages – deal with rare casuistry from practise important for doctors in direct charge of patients and are similar to professional articles. They emphasize unusual characteristics and course of a disease, unexpected reactions to a therapy, application of new diagnostic procedures and describe a rare or new disease.

7. History of medicine – up to 10 pages – deals with history in the aim of providing continuity of medical and health care culture. They have the character of

professional articles.

**8. Other types of publications** – The journal also publishes feuilletons, book reviews, extracts from foreign literature, reports from congresses and professional meetings, communications on activities of certain medical institutions, branches and sections, announcements of the Editorial Board, letters to the Editorial Board, novelties in medicine, questions and answers, professional and vocational news and In memoriam.

Preparation of the manuscript

The covering letter:

 It must contain the proof given by the author that the paper represents an original work, that it has neither been previously published in other journals nor is under consideration to be published in other journals.

- It must confirm that all the authors meet criteria set for the authorship of the paper, that they agree completely with the text and that there is no conflict of interest.

- It must state the type of the paper submitted (an original study, a review article, a preliminary report, a professional article, a case report, history of medicine)

The manuscript:
Use Microsoft Word for Windows to type the text. The text must be typed in font Times New Roman, page format A4, space 1.5 (for tables as well), borders of 2.5 cm and font size 12pt. The manuscript should

contain the following elements:

1. The title page. The title page should contain a concise and clear title of the paper, without abbreviations, then a short title (up to 40 characters), full names and surnames of the authors (not more than 6) indexed by numbers corresponding to those given in the heading along with the full name and place of the institutions they work for. Contact information including the academic degree(s), full address, e-mail and number of phone or fax of the corresponding author (the author responsible for correspondence) are to be given at the bottom of this page.

2. Summary. The summary should contain up to 250 words, without abbreviations, with the precise review of problems, objectives, methods, important results and conclusions. It should be structured into the

paragraphs as follows:

original and professional papers should have the introduction (with the objective of the paper), material

and methods, results and conclusion

- case reports should have the introduction, case

report and conclusion

- review papers should have the introduction, subtitles corresponding to those in the paper and conclusion. It is to be followed by up to 10 Key Words from the list of Medical Subject Headings, MeSH of the American National Medical Library.

3. The summary in Serbian language. The summary in Serbian should be the translation of the summary in English, it should be structured in the same way as the English summary, containing up to 250

words, without any abbreviations.

**4. The text of the paper.** The text of original studies must contain the following: introduction (with the clearly defined objective of the study), material and methods, results, discussion, conclusion, list of abbreviations (if used in the text) and not necessarily, the acknowledgment mentioning those who have helped in the investigation and preparation of the paper.

- The text of a case report should contain the following: introduction (with clearly defined objective of the study), case report, discussion and conclusion.

- The text should be written in the spirit of Serbian language, without unnecessary abbreviations, whose first mentioning must be explained by the full term they stand for. Abbreviations should not be used in the title, summary and conclusion. Only commonly accepted abbreviations (such as DNA, MRI, NMR, HIV...) should be used. The list of abbreviations used in the text, together with the explanation of their meaning, is to be submitted at the last page of the manuscript.

All measurements should be reported in the metric system of the International System of Units – SI. Temperature should be expressed in Celsius degrees

(°C). and pressure in mmHg.

- No names, initials or case history numbers should

be given.

Introduction contains clearly defined problem dealt with in the study (its nature and importance), with the relevant references and clearly defined objective of the investigation and hypothesis.

Material and methods should contain data on design of the study (prospective/retrospective, eligibility and exclusion criteria, duration, demographic data, follow-up period). Statistical methods applied should be clear and described in details.

**Results** give a detailed review of data obtained during the study. All tables, graphs, schemes and figures must be cited in the text and numbered consecutively in the order of their first citation in the text.

**Discussion** should be concise and clear, interpreting the basic findings of the study in comparison with the results of relevant studies published in international and national literature. It should be stated whether the hypothesis has been confirmed or denied. Merits and demerits of the study should be mentioned.

**Conclusion** must deny or confirm the attitude towards the problem mentioned in the introduction. Conclusions must be based solely on the author's own results, corroborating them. Avoid generalised and unnecessary conclusions. Conclusions in the text must be in accordance with those given in the summary.

**5. References.** References are to be given in the text under Arabic numerals in parentheses consecutively in the order of their first citation. Avoid a large number of citations in the text. The title of journals should be abbreviated according to the style used in Index Medicus (http://www.nlm.nih.gov/tsd/serials/lji.html). Apply Vancouver Group's Criteria, which define the order of data and punctuation marks separating them. Examples of correct forms of references are given below. List all authors, but if the number exceeds six, give the names of six authors followed by et 'al'.

Articles in journals

\* A standard article

Ginsberg JS, Bates SM. Management of venous thromboembolism during pregnancy. J Thromb Haemost 2003;1:1435-42.

\* An organisation as the author

Diabetes Prevention Program Research Group. Hypertension, insulin, and proinsulin in participants with impaired glucose tolerance. Hypertension 2002;40(5):679-86.

\* No author given

21st century heart solution may have a sting in the tail. BMJ. 2002;325(7357):184.

\* A volume with supplement

Magni F, Rossoni G, Berti F. BN-52021 protects guinea pig from heart anaphylaxix. Pharmacol Res Commun 1988;20 Suppl 5:75-8.

\* An issue with supplement

Gardos G, Cole JO, Haskell D, Marby D, Pame SS, Moore P. The natural history of tardive dyskinesia. J Clin Psychopharmacol 1988;8(4 Suppl):31S-37S.

\* A summary in a journal

Fuhrman SA, Joiner KA. Binding of the third component of complement C3 by Toxoplasma gondi [abstract]. Clin Res 1987;35:475A.

Books and other monographs

\* One or more authors

Murray PR, Rosenthal KS, Kobayashi GS, Pfaller MA. Medical microbiology. 4th ed. St. Louis: Mosby; 2002.

\* Editor(s) as author(s)

Danset J, Colombani J, eds. Histocompatibility testing 1972. Copenhagen: Munksgaard, 1973:12-8.

\* A chapter in a book

Weinstein L, Shwartz MN. Pathologic properties of invading microorganisms. In: Soderman WA Jr, Soderman WA, eds. Pathologic physiology: mechanisms of disease. Philadelphia: Saunders; 1974. p. 457-72.

\* A conference paper

Christensen S, Oppacher F. An analysis of Koza's computational effort statistic for genetic programming. In: Foster JA, Lutton E, Miller J, Ryan C, Tettamanzi AG, editors. Genetic programming. EuroGP 2002: Proceedings of the 5th European Conference on Genetic Programming; 2002 Apr 3-5; Kinsdale, Ireland. Berlin: Springer; 2002. p. 182-91.

\* A dissertation and theses

Borkowski MM. Infant sleep and feeding: a telephone survey of Hispanic Americans [dissertation]. Mount Pleasant (MI): Central Michigan University; 2002.

Electronic material

\* A journal article in electronic format

Abood S. Quality improvement initiative in nursing homes: the ANA acts in an advisory role. Am J Nurs [Internet]. 2002 Jun [cited 2002 Aug 12];102(6):[about 1 p.]. Available from: http://www.nursingworld.org/AJN/2002/june/Wawatch.htmArticle

\* Monographs in electronic format

CDI, clinical dermatology illustrated [monograph on CD-ROM]. Reevs JRT, Maibach H. CMEA Multimedia Group, producers. 2nd ed. Version 2.0. San Diego:CMEA;1995.

\* Acomputer file

Hemodynamics III: the ups and downs of hemodynamics [computer program]. Version 2.2. Orlando (FL): Computerized Educational Systems; 1993.

**6. Attachments (tables, graphs, schemes and photographs).** The maximum number of attachments allowed is six!

 Tables, graphs, schemes and photographs are to be submitted at the end of the manuscript, on separate

pages

- Tables and graphs are to be prepared in the format compatible with Microsoft Word for Windows programme. Photographs are to be prepared in JPG, GIF, TIFF, EPS or similar format.

 Each attachment must be numbered by Arabic numerals consecutively in the order of their appear-

ance in the text

The title, text in tables, graphs, schemes and legends must be given in both Serbian and English language.

Explain all non-standard abbreviations in footnotes using the following symbols \*, †, ‡, §, ||, ¶, \*\*, † †, ‡ ‡.
 State the type of colour used and microscope ma-

State the type of colour used and microscope magnification in the legends of photomicrographs. Photomicrographs should have internal scale markers.

If a table, graph, scheme or figure has been previously published, acknowledge the original source and submit written permission from the copyright holder to reproduce it.

- All attachments will be printed in black and white. If the authors wish to have the attachments in

colour, they will have to pay additional cost.

7. Manuscript submission

The manuscripts can be submitted on the web-page: **aseestant.ceon.rs/index.php/medpreg/**. The authors have to register with the journal prior to submitting their manuscript, or, if already registered, they can simply log in and begin the 5 step process.

8. Additional requirements

If the author and all co-authors have failed to pay the subscription for Medical Review, their paper will

not be published.

Papers which have not met the criteria of Medical Review will not be taken into consideration. The Editorial review of the paper will be announced not later than six weeks after the submission of the paper. The Editorial Board reserves the right to make a decision regarding the publication of the paper according to the policy of Medical Review even if the review is positive. Contact the technical secretary for all additional information:

Društvo lekara Vojvodine Vase Stajića 9 21000 Novi Sad Tel. 021/521 096; 063/81 33 875 E-mail: dlv@neobee.net